

The Definition of Minimal Extrathyroid Extension in Thyroid Pathology by Analyzing Sizable Intra- and Extrathyroid Blood Vessels

Hyae Min Jeon · Beom Jin Lim
Hang-Seok Chang¹ · SoonWon Hong

Departments of Pathology and ¹General Surgery,
Gangnam Severance Hospital, Yonsei University
College of Medicine, Seoul, Korea

Received: August 29, 2012
Revised: October 9, 2012
Accepted: October 11, 2012

Corresponding Author

SoonWon Hong, M.D.
Department of Pathology, Gangnam Severance
Hospital, Yonsei University College of Medicine,
211 Eonju-ro, Gangnam-gu, Seoul 135-720, Korea
Tel: +82-2-2019-3543
Fax: +82-2-3463-2103
E-mail: soonwonh@yuhs.ac

Background: To define the exact boundary of the intrathyroid and extrathyroid aspects of a gland when determining the extent of cancer invasion, we plan to clarify the definition of sizable vascular structures, which is one of the helpful histologic clues in determining a minimal extrathyroid extension. We hypothesized that arterial wall thicknesses in extrathyroid soft tissue would be significantly different from the arteries in the thyroid parenchyma. **Methods:** Twenty cases of papillary carcinoma were selected. The numbers and wall thicknesses of the arteries and arterioles in intrathyroid and extrathyroid tissue were evaluated. The absence of nerve tissue in the thyroid gland was confirmed using the S-100 protein immunohistochemical stain. **Results:** The comparison of the mean thicknesses of the total arteries between the extrathyroid and intrathyroid tissues in the retrospective study (26.88 μm vs. 15.07 μm , respectively) and the prospective study (35.24 μm vs. 16.52 μm , respectively) revealed significant differences ($p=0.000$). The greatest thickness of the intrathyroid arteries was 67.93 μm . **Conclusions:** According to our results, the study showed that the extrathyroidal arteries were significantly thicker than the intrathyroidal arteries. We suggest that the sizable blood vessels of extrathyroidal arteries should be greater than 67.93 μm in thickness.

Key Words: Sizable blood vessels; Minimal extrathyroidal extension; Thyroid; Papillary carcinoma; T staging

There has been much progress in diagnosing and reporting thyroid carcinomas. However, many uncertainties and controversies still remain. Among them, the definition of minimal extrathyroid extension (ETE), which is known as one of the prognostic factors of thyroid carcinoma, must be clarified.¹ Embryologically, anatomically, or histologically, there is no evidence that the thyroid gland has a complete or continuous fibrous capsule in living patients^{2,3} or autopsy cases.⁴ This is why it is difficult to define the exact boundary of extrathyroid and intrathyroid tissues when determining the extent of cancer invasion. Several histological criteria have been presented for determining cancer extension to extrathyroid tissue, including perithyroid soft tissue, adipose tissue, skeletal muscle, sizable vascular structures, and nerves.⁵ Some of these components can be helpful. For example, adipose tissue can be identified in the thyroid parenchyma under normal conditions² or may be related to carcinomas.⁶ In addition, skeletal muscle can be a hallmark of ETE in the lateral lobes of the thyroid gland. However, it is problematic in the isthmus.⁵ In fact, none of these histological criteria fall under the discrete criteria of ETE.

One of the major parameters for determining primary tumor stage (T) 2 and 3 depends on whether the cancers extend to the extrathyroid tissue or are limited to the thyroid parenchyma.⁷⁻¹⁰ As a result, the anatomic stage of the tumor is evaluated. Therefore, it is important to precisely report the cancer extent even though it is difficult and problematic to accurately interpret the histology of the anatomic findings of the thyroid gland. Several previous studies stated some variable opinions about patient outcome according to the histological extent of thyroid gland cancer.¹¹⁻¹⁴

In this article, we focused on the exact definition of "sizable blood vessels" as mentioned above.⁵ The thyroid gland is nourished by arteries from the inferior thyroid artery, which is derived from the subclavian artery, and also from the superior thyroid artery, which is derived from the external carotid artery.² These arteries anastomose on or in the thyroid parenchyma. In practice, pathologists observe many vascular structures in the thyroid parenchyma and perithyroid soft tissue when diagnosing surgical specimens of total or partial thyroidectomies for cancer treatment. Determining the extent of a carcinoma based

on the blood vessels is confusing including how to measure the vessels or what to use for the cut-off value. For practical purposes and academic interest, we planned to clarify and create a realistic definition of “sizable blood vessels.”

As stated above, the aim of our study was to suggest a numeric standard for sizable vascular structures as a parameter of minimal ETE of papillary carcinomas. We hypothesized that the mean thicknesses of blood vessel walls (arteries and arterioles only) exhibited a significant difference between extrathyroid and intrathyroid tissues. An additional aim of this study was to confirm the absence of nerve tissue in thyroid parenchyma.²

MATERIALS AND METHODS

Patient selection

Patients who were diagnosed with papillary carcinoma or microcarcinoma and underwent surgery at Severance Hospital from January to June 2011 were included in this study. First, a preliminary study was performed in a retrospective manner. Ten cases of total thyroidectomy specimens with papillary carcinoma or microcarcinoma were randomly selected in age- (3rd to 7th decades) and sex-matched pairs. A representative hematoxylin and eosin (H&E) slide for each of the 10 cases was analyzed. Prospectively, the 10 patients were randomly selected. All of these patients had neither a medical history of hypertension or diabetes, nor a history of surgery for vascular diseases. The study design and case selection were identical to the retrospective study, but in the prospective study, the entire unilateral thyroid gland containing the papillary carcinoma or microcarcinoma was serially dissected, sampled, and evaluated for each patient. We defined the location of vessels as either extrathyroid or intrathyroid by drawing imaginary lines in uncertain areas. Afterward, we counted and analyzed the arteries and arterioles.

Special and immunohistochemical staining

The thyroid tissue sections that were 3 μm in thickness, fixed in 10% formalin, and embedded in paraffin blocks, were used for histological analysis with routine H&E staining, along with special and immunohistochemical stains of elastic van Gieson (EVG) and S-100 protein. Using H&E stain, we were able to screen sections of thyroid tissue. To identify the types of vessels as either arteries or veins, the number of arteries was counted, and the arterial wall thickness between the intimal lining and external elastic lamina was precisely measured and eventually corrected for errors of sectioning and analysis. We performed a special staining of EVG,¹⁵ and an additional immunohistochem-

ical staining of S-100 protein was completed to confirm the absence of nerve tissue in the thyroid parenchyma, as performed in previous studies.²

Arterial and arteriolar wall thickness

For comparing the extrathyroid and intrathyroid arterial and arteriolar wall thicknesses, we initially counted and measured the entire detectable artery. However, several large arteries in the thyroid gland could be a part of the branching arteries penetrating the thyroid along the interlobular spaces.² In addition, diagnostic problems, that is whether the cancer extended to the extrathyroid tissue or was confined to the intrathyroid region, occurred when the cancer locations were not definitive. As a result, definite arteries and arterioles located in the intrathyroid and interlobular areas were excluded. Therefore, we decided not to include arteries or arterioles in the thyroid parenchyma that were greater than 2 mm from the surface.

We measured the arterial and arteriolar wall thicknesses, the distance between the intimal endothelium and external elastic lamina, which refers to the sum of the tunica intima and tunica media¹⁵ using the Image J program, a computer-based morphometric analysis programs (Fig. 1).¹⁶ To avoid bias, we randomly measured the thicknesses six times, for example, at 12, 2, 4, 6, 8, and 10 o'clock, in each blood vessel^{17,18} and we then used the mean thicknesses as statistical data, as shown in Fig. 2.

Statistical analysis

Data was analyzed using statistical software (IBM SPSS ver. 20.0, IBM Corp., Armonk, NY, USA). A two-tailed indepen-

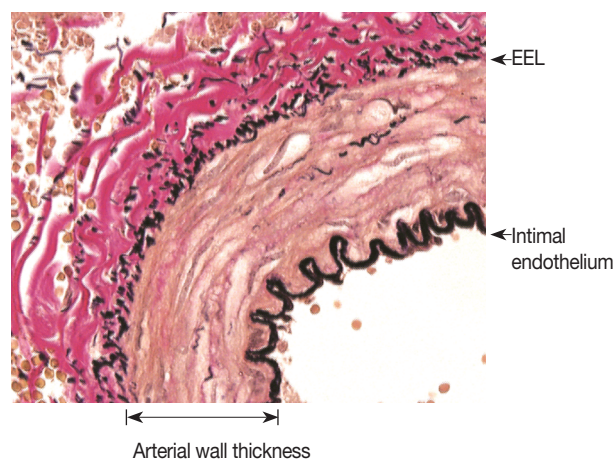

Fig. 1. Measurement of the arterial wall thickness. We define the thickness as the distance between the intimal endothelium and external elastic lamina (EEL), which refers to the sum of the tunica intima and tunica media (elastic van Gieson stain).

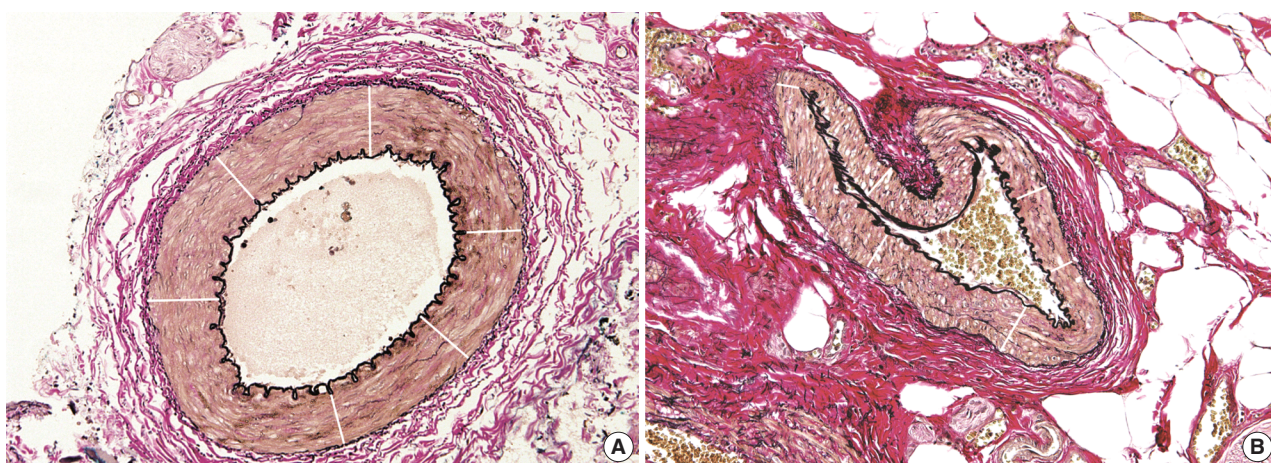

Fig. 2. Examples of six random measurements in the representative photomicrographs of the extrathyroid arteries, expressed as white straight lines, showing relatively even (A) and irregular (B) wall thicknesses. When the arteries exhibit alternative irregular wall thickness, as shown in (B), we alternate six random measurements between the thin and thick parts of the wall (elastic van Gieson stain).

Table 1. Comparison of arterial wall thickness in all of the cases according to the location

Parameters	Retrospective cases (n=297)		Prospective cases (n=19,843)	
	Extrathyroid	Intrathyroid	Extrathyroid	Intrathyroid
No.	164	133	6,020	13,823
Mean \pm SD (μm)	26.88 \pm 23.79 ^a	15.07 \pm 9.28	35.24 \pm 26.40 ^a	16.52 \pm 7.78
Range of thickness (μm)	6.14-137.48	4.67-58.41	3.84-226.43	3.25-67.93

SD, standard deviation.

^ap=0.000, between extrathyroid and intrathyroid.

dent Student's t-test and Pearson's simple correlation coefficient were used for the continuous variables of the two independent groups in both of the studies. Statistical significance was inferred at $p < 0.05$.

RESULTS

A total of 297 and 19,843 arteries were counted in ten retrospective and ten prospective analyses, respectively. In the retrospective study, the extrathyroid arteries and arterioles ($n = 164$) outnumbered the intrathyroid ones ($n = 133$). In the prospective study, the extrathyroid arteries and arterioles ($n = 6,020$) were fewer in number than the intrathyroid ones ($n = 13,823$). The mean wall thicknesses of the extrathyroid arteries (26.88 μm and 35.24 μm , respectively, from the retrospective and prospective studies) were thicker ($p = 0.000$) than the intrathyroid arteries and arterioles (15.07 μm and 16.52 μm , respectively, from the retrospective and prospective studies). The respective ranges of the mean thicknesses of the blood vessels in the extrathyroid and intrathyroid tissues were 3.84 to 226.43 μm and 3.25 to 67.93 μm , respectively from the 20 total patients (Table 1).

The wall thickness comparison between the sexes according to the location of the arteries is shown in Table 2. Counting the number of the observed total arteries and arterioles demonstrated that male patients ($n = 11,535$) had more arteries than female patients ($n = 8,605$). This discrepancy was also seen in the number of extrathyroid (M, 3,217; F, 2,967) and intrathyroid (M, 8,318; F, 5,638) arteries for all of the cases. In male patients, the mean extrathyroid arterial walls (23.47 μm and 32.11 μm) were thicker than the intrathyroid arterial walls (14.33 μm and 14.22 μm) in the preliminary ($p = 0.001$) and prospective studies ($p = 0.000$), respectively. Likewise, the female patients revealed similar results, with the mean extrathyroid arterial walls (29.83 μm and 38.66 μm) being thicker than the intrathyroid arterial walls (15.78 μm and 19.93 μm) in the preliminary ($p = 0.000$) and prospective studies ($p = 0.000$), respectively.

Table 3 shows that there was no significant difference in the mean extrathyroid ($p = 0.083$) or intrathyroid ($p = 1.000$) arterial wall thicknesses between the male and female patients in the preliminary study. However, in the prospective study, a comparison between the paired mean extrathyroid ($p = 0.000$) and intrathyroid ($p = 0.000$) arterial wall thicknesses demonstrated

Table 2. Comparison of arterial wall thicknesses in the male and female patients according to the location in two studies

Group of cases	Sex	Location	Range of thickness (μm)	Mean \pm SD (μm)	p-value
Retrospective cases (n=297)	M (n=141)	Extrathyroid (n=76)	6.78-137.48	23.47 \pm 21.01	0.001
		Intrathyroid (n=65)	4.67-58.41	14.33 \pm 9.31	
	F (n=156)	Extrathyroid (n=88)	6.14-115.47	29.83 \pm 25.72	
		Intrathyroid (n=68)	6.42-54.09	15.78 \pm 9.27	
Prospective cases (n=19,843)	M (n=11,394)	Extrathyroid (n=3,141)	3.84-226.43	32.11 \pm 26.59	0.000
		Intrathyroid (n=8,253)	3.25-42.81	14.22 \pm 6.06	
	F (n=8,449)	Extrathyroid (n=2,879)	6.12-185.19	38.66 \pm 25.77	
		Intrathyroid (n=5,570)	4.36-67.93	19.93 \pm 8.73	

SD, standard deviation; M, male; F, female.

Table 3. The differences of the arterial wall thicknesses between the extrathyroid and intrathyroid tissues according to sex in the two studies

Group of cases	Location	Sex	Range of thickness (μm)	Mean \pm SD (μm)	p-value
Retrospective cases	Extrathyroid (n=164)	M (n=76)	6.78-137.48	23.47 \pm 21.01	0.083
		F (n=88)	6.14-115.47	29.83 \pm 25.72	
	Intrathyroid (n=133)	M (n=65)	5.35-58.41	14.33 \pm 9.31	
		F (n=68)	6.42-54.09	15.78 \pm 9.27	
Prospective cases	Extrathyroid (n=6,020)	M (n=3,141)	3.84-226.43	32.11 \pm 26.59	0.000
		F (n=2,879)	6.12-181.32	38.66 \pm 25.77	
	Intrathyroid (n=14,039)	M (n=8,253)	3.25-42.81	14.22 \pm 6.06	
		F (n=5,570)	4.36-67.93	19.93 \pm 8.73	

SD, standard deviation; M, male; F, female.

Table 4. Relationship of the extrathyroidal and intrathyroidal arterial wall thicknesses among the five age groups in the prospective cases

Age group	Location	Range of thickness (μm)	Mean \pm SD (μm)	p-value
3rd decade (n=2,797)	Extrathyroid (n=1,032)	4.94-210.30	36.15 \pm 26.52	0.000
	Intrathyroid (n=1,765)	3.87-50.94	18.71 \pm 8.38	
4th decade (n=4,192)	Extrathyroid (n=1,116)	6.80-226.43	34.30 \pm 25.70	0.000
	Intrathyroid (n=3,076)	3.93-67.93	17.99 \pm 9.78	
5th decade (n=3,137)	Extrathyroid (n=911)	3.84-209.06	32.68 \pm 27.90	0.000
	Intrathyroid (n=2,226)	3.25-58.86	17.20 \pm 7.93	
6th decade (n=4,903)	Extrathyroid (n=1,424)	6.15-189.21	34.59 \pm 24.96	0.000
	Intrathyroid (n=3,479)	4.80-44.73	14.89 \pm 5.56	
7th decade (n=4,814)	Extrathyroid (n=1,537)	6.48-219.95	37.44 \pm 27.04	0.000
	Intrathyroid (n=3,277)	4.36-41.71	15.25 \pm 6.53	

SD, standard deviation.

that the male arteries (32.11 μm and 14.22 μm) were thinner than female arteries (38.66 μm and 19.93 μm), respectively.

We identified the correlations between the arterial wall thicknesses and age groups in the prospective cases (Table 4). All five age groups (3rd to 7th decades) revealed that the mean arterial wall thicknesses in the extrathyroid tissue was thicker than the mean arterial wall thicknesses in the intrathyroid tissue ($p=0.000$). In each age group, the mean wall thicknesses of the arteries in the extrathyroid and intrathyroid tissues exhibited significant differences ($p=0.000$) in ascending order (from 3rd to 7th decades) as follows: 36.15 vs. 18.71, 34.30 vs. 17.99, 32.68 vs. 17.20, 34.59 vs. 14.89, and 37.44 vs. 15.25. The preliminary study was excluded due to the limited number of cases.

When comparing among the age groups, a decreasing tendency in the intrathyroid arterial wall thickness with increasing age was seen ($p=0.01$). On the other hand, the extrathyroid arterial wall thicknesses did not exhibit any significant relationship to age ($p=0.09$).

In addition, nerve tissues were not identified in the thyroid parenchyma itself, but in all of the cases, some nerve tissues in the interlobular septum were identified by using immunohistochemical staining for S-100 protein (Fig. 3).

DISCUSSION

Through the practice of surgical pathology, we found many

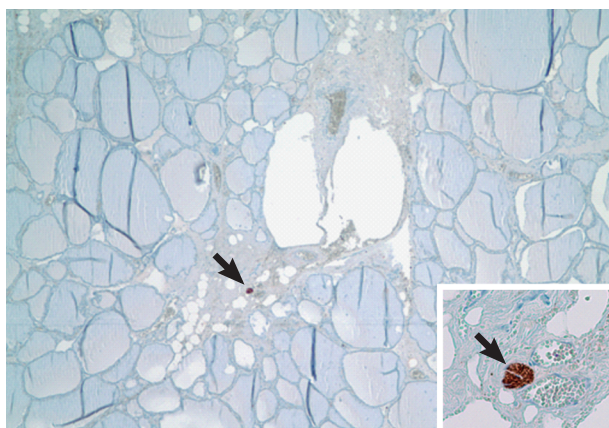

Fig. 3. Some nerve tissues (arrow) are identified in the interlobular septum, but not revealed in the thyroid parenchyma itself, as similarly reported in previous studies. (S-100 protein, at 40 \times , inset at 200 \times)

difficulties in determining the extent of the tumors for diagnosing papillary carcinomas or papillary microcarcinomas of the thyroid gland. According to the primary tumor stage (T), the T3 stage classification was determined when the tumor size was greater than 4 cm in size in its greatest dimension, was limited to the thyroid parenchyma, or had any cancer with minimal ETE. Even though the anatomic stage/prognostic groups for papillary carcinomas in the patients younger than 45 years included had only two stages (I, II) whether metastasis was present or not, the T stage could be an important parameter for determining the prognostic groups of patients 45 years and older.⁷⁻¹⁰ Because of this significance, pathologists should discretely judge whether tumors are limited to the thyroid. Searching previous articles and textbooks, however, we could not find discrete clarifying parameters of minimal ETE. Therefore, we focused on the aspect of “sizable blood vessels” in determining minimal ETE.⁵

In this study, we found that the mean thickness of the extrathyroid arteries were greater than that of the intrathyroid arteries in both retrospective and prospective studies. In all of the cases, the extrathyroid arteries were 1.78 and 2.13 times thicker than the intrathyroid arteries in the retrospective and prospective studies, respectively. The thinnest extrathyroid artery was 3.84 μm in thickness, while the thickest intrathyroid artery was 67.93 μm in thickness. In the male group, the extrathyroid arteries were 1.64 and 2.26 times thicker than the intrathyroid arteries in the retrospective and prospective studies, respectively. In the female group, the extrathyroid arteries were 1.89 and 1.94 times thicker than the intrathyroid arteries in the retrospective and prospective studies, respectively. In other words,

the arteries in the extrathyroid tissue were about two times thicker than arteries in thyroid parenchyma.

The total numbers of arteries were counted in each study. The retrospective study revealed that extrathyroid arteries ($n=164$) were greater in number than the intrathyroid arteries ($n=133$), but the prospective study revealed the opposite results (6,020 vs. 13,823) for extrathyroid and intrathyroid arteries, respectively. One potential reason for this was that each representative slide in the ten prospective cases included papillary carcinomas or papillary microcarcinomas. As a result, the area of thyroid parenchyma that could be examined decreased. Comparing the number of arteries between the sexes, we found that the male group had more arteries than the female group.

We also found that the extrathyroid and intrathyroid arteries exhibited no differences based on sex in the retrospective study. However, the prospective study revealed that the arteries in the female were 1.20 and 1.40 times thicker than those in males in the extrathyroid and intrathyroid tissues, respectively.

A correlation was not identified in the age differences in the retrospective study due to the limited number of cases. In the prospective study, the total number of arteries revealed that the 6th decade group had the most arteries ($n=4,903$), while the 3rd decade group exhibited the fewest number of arteries ($n=2,797$). The relationships among age groups in the 3rd, 4th, 5th, 6th, and 7th decades were analyzed in the prospective study as follows: 1) all five age groups revealed that the arteries in the extrathyroid tissue were thicker than in the intrathyroid tissue, 2) in each decade, the results of the differences of the arterial wall thicknesses between the location of the arteries increased in ascending order of age with the extrathyroid arteries being 1.93, 1.90, 1.90, 2.32, and 2.43 times thicker than the intrathyroid arteries, respectively. For all of the cases, a two-fold difference in thickness of the extrathyroid and intrathyroid arterial walls was seen.

In addition, we confirmed that nerve tissue did not exist in the thyroid parenchyma, in agreement with previous studies.³

Previous studies have only mentioned the “sizable blood vessels” as one of the factors determining the boundary between intrathyroid and extrathyroid tissues, whereas our study presented the “sizable blood vessels” numerically. However, the number of patients was insufficient to establish numeric criteria for sizable blood vessels. We only included arteries and arterioles as vessels in order to remove measurement error. We also calculated the mean thicknesses of the arteries and arterioles by randomly measuring each artery and arteriole a total of six times, as performed in previous studies.^{17,18} Further larger studies are

required in order to establish new criteria for sizable blood vessels and should include more precise measurement methods. With the publication of investigations about the prognostic differences according to minimal ETE, the demand for realistic criteria of sizable blood vessels will increase.

In conclusion, the retrospective study exhibited differences between extrathyroid and intrathyroid arterial and arteriolar wall thicknesses regardless of sex. The prospective study revealed that extrathyroid arteries were thicker than intrathyroid arteries in all 20 cases regardless of sex or age group.

Of the total 20 patients, the ranges of the mean thicknesses of the blood vessels in the extrathyroid and intrathyroid tissues were 3.84 to 226.43 μm and 3.25 to 67.93 μm , respectively. Therefore, we suggest that the sizable blood vessel of extrathyroid arteries can be expected to be greater than 67.93 μm in thickness.

Conflicts of Interest

No potential conflict of interest relevant to this article was reported.

REFERENCES

- Ito Y, Tomoda C, Uruno T, *et al.* Prognostic significance of extrathyroid extension of papillary thyroid carcinoma: massive but not minimal extension affects the relapse-free survival. *World J Surg* 2006; 30: 780-6.
- Carcangiu ML. Thyroid. In: Mills SE, ed. *Histology for pathologists*. 3rd ed. Philadelphia: Lippincott Williams & Wilkins, 2007; 1129-48.
- Mete O, Rotstein L, Asa SL. Controversies in thyroid pathology: thyroid capsule invasion and extrathyroidal extension. *Ann Surg Oncol* 2010; 17: 386-91.
- Komorowski RA, Hanson GA. Occult thyroid pathology in the young adult: an autopsy study of 138 patients without clinical thyroid disease. *Hum Pathol* 1988; 19: 689-96.
- Ghossein R. Update to the College of American Pathologists reporting on thyroid carcinomas. *Head Neck Pathol* 2009; 3: 86-93.
- Gnepp DR, Ogorzalek JM, Heffess CS. Fat-containing lesions of the thyroid gland. *Am J Surg Pathol* 1989; 13: 605-12.
- DeLellis RA, Lloyd RV, Heitz PU, Eng C. *World Health Organization classification of tumours: pathology and genetics of tumours of endocrine organs*. Lyon: IARC Press, 2004.
- Edge SB, Byrd DR, Compton CC, Fritz AG, Greene FL, Trotti A. *AJCC cancer staging manual*. 7th ed. New York: Springer, 2010.
- Cooper DS, Doherty GM, Haugen BR, *et al.* Management guidelines for patients with thyroid nodules and differentiated thyroid cancer. *Thyroid* 2006; 16: 109-42.
- Shaha AR. TNM classification of thyroid carcinoma. *World J Surg* 2007; 31: 879-87.
- Hu A, Clark J, Payne RJ, Eski S, Walfish PG, Freeman JL. Extrathyroidal extension in well-differentiated thyroid cancer: macroscopic vs microscopic as a predictor of outcome. *Arch Otolaryngol Head Neck Surg* 2007; 133: 644-9.
- Jukkola A, Bloigu R, Ebeling T, Salmela P, Blanco G. Prognostic factors in differentiated thyroid carcinomas and their implications for current staging classifications. *Endocr Relat Cancer* 2004; 11: 571-9.
- Gluckman JL. Clinical manifestations of thyroid cancer. In: Johnson JT, Gluckman JL, eds. *Carcinoma of the thyroid*. Oxford: Isis Medical Media, 1999; 33-7.
- Ito Y, Tomoda C, Uruno T, *et al.* Minimal extrathyroid extension does not affect the relapse-free survival of patients with papillary thyroid carcinoma measuring 4 cm or less over the age of 45 years. *Surg Today* 2006; 36: 12-8.
- Aravind B, Saunders B, Navin T, *et al.* Inhibitory effect of TIMP influences the morphology of varicose veins. *Eur J Vasc Endovasc Surg* 2010; 40: 754-65.
- Van Vré EA, van Beusekom HM, Vrints CJ, Bosmans JM, Bult H, Van der Giessen WJ. Stereology: a simplified and more time-efficient method than planimetry for the quantitative analysis of vascular structures in different models of intimal thickening. *Cardiovasc Pathol* 2007; 16: 43-50.
- Basta-Jovanovic G, Venkataseshan VS, Gil J, Kim DU, Dikman SH, Churg J. Morphometric analysis of glomerular basement membranes (GBM) in thin basement membrane disease (TBMD). *Clin Nephrol* 1990; 33: 110-4.
- Rayat CS, Joshi K, Sakhuja V, Datta U. Glomerular basement membrane thickness in normal adults and its application to the diagnosis of thin basement membrane disease: an Indian study. *Indian J Pathol Microbiol* 2005; 48: 453-8.