



Child Kidney Dis 2024;28(2):66-73 pISSN 2384-0242 · eISSN 2384-0250 https://doi.org/10.3339/ckd.24.010

Hematuria in children: causes and evaluation

Eujin Park¹, Sang Woon Kim², Su Jin Kim³, Minki Baek⁴, Yo Han Ahn^{5,6}, Myung Hyun Cho⁷, Hyun Kyung Lee⁸, Kyoung Hee Han⁹, Yae Lim Kim¹⁰, Miyoung Choi¹¹, Hee Gyung Kang^{5,6}, Jin-Soon Suh¹², Eun Mi Yang¹³, on behalf of the Hematuria Guideline Development Group

Hematuria is the presence of blood in the urine and is classified as either gross hematuria or microscopic hematuria. There are many causes of hematuria, and the differential diagnosis depends on the presence or absence of comorbidities and whether it is glomerular or non-glomerular. When hematuria in children is symptomatic or persistent, an evaluation of the cause is essential. The causes of hematuria and basic approaches to its diagnosis are discussed in this review.

Keywords: Hematuria; Kidney; Pediatrics; Urinary tract

Introduction

Hematuria is the presence of blood in the urine, defined as five or more red blood cells (RBCs) per high-power field of view (×400) [1]. Even if the urine is red in color or the urine dipstick detects urinary occult blood in the urine, the urine may not contain RBCs; therefore, microscopic examination is required to confirm hematuria. Hematuria may be visible to the naked eye (gross) or detectable only by urinalysis (microscopic), and

can be divided into intermittent and persistent hematuria based on duration, and asymptomatic and symptomatic hematuria based on the presence or absence of symptoms [1,2]. Any symptomatic or persistent hematuria in children should be evaluated for a cause, and asymptomatic microscopic hematuria is clinically significant if the microscopic hematuria persists on three or more urine examinations, usually 2 weeks apart [1]. This review describes hematuria in children, its causes, and basic approaches to diagnosis, including gross hematuria, mi-

Received: May 21, 2024; Revised: June 24, 2024; Accepted: June 24, 2024

Correspondence to

Eun Mi Yang

Department of Pediatrics, Chonnam National University Hospital, Chonnam National University Medical School, 42 Jebong-ro, Dong-gu, Gwangju 61469, Republic of Korea

E-mail: emyang@chonam.ac.kr

© 2024 Korean Society of Pediatric Nephrology

This is an Open Access article distributed under the terms of the Creative Commons Attribution Non-Commercial License (https://creativecommons.org/licenses/by-nc/4.0) which permits unrestricted noncommercial use, distribution, and reproduction in any medium, provided the original work is properly cited.

www.chikd.org 66 https://doi.org/10.3339/ckd.24.010

¹Department of Pediatrics, Korea University Guro Hospital, Seoul, Republic of Korea

²Department of Urology and Urological Science Institute, Yonsei University College of Medicine, Seoul, Republic of Korea

³Department of Pediatrics, Inha University Hospital, Inha University College of Medicine, Incheon, Republic of Korea

⁴Department of Urology, Samsung Medical Center, Sungkyunkwan University School of Medicine, Seoul, Republic of Korea

⁵Department of Pediatrics, Seoul National University Children's Hospital, Seoul, Republic of Korea

⁶Department of Pediatrics, Seoul National University College of Medicine, Seoul, Republic of Korea

⁷Department of Pediatrics, Hallym University Sacred Heart Hospital, Anyang, Republic of Korea

⁸Department of Pediatrics, Chung-Ang University Hospital, Seoul, Republic of Korea

⁹Department of Pediatrics, Jeju National University College of Medicine, Jeju, Republic of Korea

¹⁰Department of Biostatistics, Korea University College of Medicine, Seoul, Republic of Korea

[&]quot;Division for Healthcare Technology Assessment Research, National Evidence-Based Healthcare Collaborating Agency, Seoul, Republic of Korea

¹²Department of Pediatrics, Bucheon St. Mary's Hospital, College of Medicine, The Catholic University of Korea, Seoul, Republic of Korea

¹³Department of Pediatrics, Chonnam National University Hospital, Chonnam National University Medical School, Gwangju, Republic of Korea



croscopic hematuria with clinical symptoms, asymptomatic microscopic hematuria, and microscopic hematuria with proteinuria.

Causes of hematuria in children

The causes of hematuria in children are numerous, and the differential diagnosis can range from infections to hypercalciuria, nephrolithiasis, vascular abnormalities including nutcracker syndrome, acute and chronic glomerular diseases, kidney and urinary tract malformations, and tumors. And the differential diagnosis depends on whether the hematuria is glomerular or non-glomerular, and on the presence of comorbidities, such as pain (Table 1). Glomerular hematuria is reddish-brown or cola-colored without blood clots, may show dysmorphic RBCs or RBC casts, and may be associated with proteinuria, hypertension, and decreased kidney function [3]. Asymptomatic microscopic hematuria, if persistent, has clinical significance and requires differential diagnosis of the cause (Fig. 1) [1].

Gross hematuria

The most common causes of gross hematuria are urinary tract infections (UTI) and hypercalciuria, but urethral hemorrhage, trauma, congenital anomalies of kidney and urinary tract (CA-KUT), coagulopathy, nephrolithiasis, and glomerulonephritis, such as immunoglobulin A nephropathy (IgAN), can also be

responsible. Gross hematuria with pain is most often non-glomerular hematuria due to infection, stones, or structural abnormalities of the kidney and urinary tract, whereas hematuria due to glomerular causes is painless. UTI should be considered in the presence of gross hematuria, fever, dysuria, and lower urinary tract symptoms (urgency, frequency, etc.), while intermittent sharp flank pain and gross hematuria should raise the suspicion of urinary tract stones or renal vein thrombosis. In addition, some cases of nutcracker syndrome may be associated with pain, and hypercalciuria may cause recurrent episodes of gross or microscopic hematuria without stones. Rarely, tumors of the kidney and urinary tract may be found as gross hematuria with palpable masses [4]. The most common causes of glomerulonephritis are IgAN and poststreptococcal glomerulonephritis (PSGN) [4]. Gross hematuria in a patient with symptoms of an upper respiratory tract infection (within 1 week) suggests IgAN, and gross hematuria in a patient with a recent (more than 1-2 weeks ago) upper respiratory tract infection suggests PSGN.

In a pooled analysis of three U.S. studies and one Indian study investigating the causes of asymptomatic gross hematuria in a total of 710 patients, hypercalciuria and nephrolithiasis were identified in 13.7%, UTI in 8.4%, CAKUT in 7.0%, and trauma in 6.8%, with glomerular causes in 18.5%, followed by IgAN, PSGN, and other glomerulopathies. The cause of gross hematuria could not be determined in 33.3% of cases (Table 2) [5-8].

Table 1. Causes of hematuria in children

Glom	erular causes		
Kidney	Systemic	Non-glomerular causes	
PSGN/PIGN ^{a)}	Systemic lupus erythematosus	Hypercalciuria ^{a)}	
IgAN ^{a)}	IgA vasculitis (HSPN) ^{a)}	Urinary tract infections ^{a)}	
TBMD ^{a)}	Hemolytic uremic syndrome ^{a)}	Tubulointerstitial nephritis	
MPGN/C3 glomerulopathy ^{a)}	Granulomatosis with polyangiitis ^{a)}	CAKUT ^{a)}	
Membranous glomerulonephritis	Goodpasture syndrome ^{a)}	Vascular malformations/abnormalities (thrombosis) ^{a)}	
FSGS	Polyarteritis nodosa	Nutcracker syndrome ^{a)}	
Alport syndrome ^{a)}	Sickle cell nephropathy ^{a)}	Nephrolithiasis ^{a)}	
Other chronic glomerulonephritis		ADPKD ^{a)}	
		Trauma ^{a)}	
		Tumors ^{a)}	
		Coagulopathy ^{a)}	
		Urethral hemorrhage ^{a)}	
		Exercise-induced hematuria ^{a)}	

PSGN, poststreptococcal glomerulonephritis; PIGN, postinfectious glomerulonephritis; IgAN, immunoglobulin A (IgA) nephropathy; TBMD, thin basement membrane disease; MPGN, membranoproliferative glomerulonephritis; C3, complement 3; FSGS, focal segmental glomerulosclerosis; HSPN, Henosch–Schönlein purpura nephritis; CAKUT, congenital anomalies of kidney and urinary tract; ADPKD, autosomal dominant polycystic kidney disease.

https://doi.org/10.3339/ckd.24.010 www.chikd.org 67

^{a)}Gross hematuria may occur.



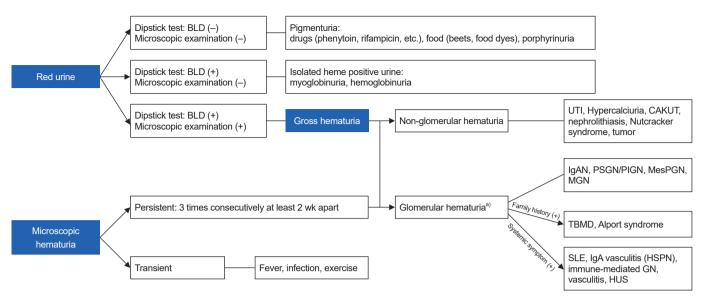

Fig. 1. Approach to a child with hematuria. BLD, blood; UTI, urinary tract infection; CAKUT, congenital anomalies of kidney and urinary tract; IgAN, immunoglobulin A (IgA) nephropathy; PSGN, poststreptococcal glomerulonephritis; PIGN, postinfectious glomerulonephritis; MesPGN, mesangial proliferative glomerulonephritis; MGN, membranous glomerulonephritis; TBMD, thin basement membrane disease; SLE, systemic lupus erythematosus, HSPN, Henosch–Schönlein purpura; GN, glomerulonephritis; HUS, hemolytic uremic syndrome. ^{a)}Possible occurrence of dysmorphic red blood cells (RBCs), formation of RBC casts, hypertension, proteinuria, and decreased renal function

Microscopic hematuria with clinical symptoms

Persistent microscopic hematuria should be evaluated for systemic symptoms such as fever, malaise, abdominal/back pain, high blood pressure, and edema (glomerulonephritis); urinary tract symptoms such as urinary frequency, dysuria, and nocturia (UTI, nephrolithiasis); or other non-urinary symptoms such as rash, purpura, and joint pain (systemic lupus erythematosus [SLE] or IgA vasculitis [Henoch-Schönlein purpura nephritis]). In particular, a family history of kidney disease and the presence of hearing loss or eye abnormalities may raise suspicion for Alport syndrome. Formerly known as benign familial hematuria, thin basement membrane disease (TBMD), but some of them showed defects in type 4 collagen α 3 or α 4 chain and will develop end-stage kidney disease later in life [9]. Therefore, recent articles have suggested that all cases with carriers of variants in these genes should be classified as autosomal dominant Alport syndrome (Table 3) [9].

Asymptomatic microscopic hematuria

Intermittent microscopic hematuria can be caused by UTI, trauma, fever, or strenuous exercise. The most common glomerular causes of persistent asymptomatic hematuria are IgAN, TBMD or Alport syndrome, and various forms of chronic glomerulonephritis, including mesangial and membranous glomerulonephritis. Non-glomerular causes predominantly

include hypercalciuria, followed by nephrolithiasis, CAKUT, and nutcracker syndrome, but in many cases no clear cause can be found [5]. One systematic review of 857 children with asymptomatic isolated microscopic hematuria found no cause for the hematuria in 57.6% of all patients. Among patients with an identified cause, 15.7% had Alport syndrome/TBMD, 10.4% had IgAN, 9.4% had hypercalciuria or nephrolithiasis, and less than 3% had other causes [10]. In a pooled analysis of eight studies that examined the causes of microscopic hematuria, 54.9% of the 1,210 patients had no identifiable cause, with TBMD accounting for 11.7%, IgAN for 9.92%, SLE for 7.02%, and hypercalciuria for 7.02%, and other causes including other glomerulonephritis, UTI, and nephrolithiasis (Table 3) [5,11-17].

Microscopic hematuria with proteinuria

If microscopic hematuria persists with proteinuria, it is likely to be of glomerular origin. In a pooled analysis of five studies investigating the causes of microscopic hematuria with proteinuria, 31.1% of 425 patients had TBMD, 27.3% had IgAN, 13.9% had other glomerulonephritis, 7.29% had SLE, 2.35% had IgA vasculitis, 1.88% had orthostatic proteinuria, 1.41% had PSGN, and 1.18% had Alport syndrome. No diagnosis was made in 12.2% of cases (Table 4) [11,14,15,17,18].

68 www.chikd.org https://doi.org/10.3339/ckd.24.010



Table 2. Causes of gross hematuria

Cause	Bergstein et al. (2005) [5]	Youn et al. (2006) [6]	Greenfield et al. (2007) [7]	Mishra et al. (2022) [8]	Summary, No. (%) ^{b)}
No diagnosis/normal	86	26	118	7	237 (33.3)
Hypercalciuria	55	9	0	7	71 (10.0)
IgAN	34	13	a)	2	49 (6.89)
PSGN	21	3	a)	17	41 (5.77)
Other GN	5	1	a)	11	17 (2.39)
Urinary tract infection	1	8	48	3	60 (8.44)
Alport syndrome	3	6	0	0	9 (1.27)
Urethrorrhagia	0	8	52	0	60 (8.44)
Nephrolithiasis	0	3	18	5	26 (3.66)
Exercise	8	0	0	0	8 (1.13)
IgA vasculitis	0	1	0	4	5 (0.70)
Sickle cell trait	3	2	0	0	5 (0.70)
CAKUT	5	0	45	0	50 (7.03)
ADPKD	3	1	0	0	4 (0.56)
TBMD	3	0	0	0	3 (0.42)
Chronic kidney disease	0	0	0	2	2 (0.28)
Tumor	1	1	7	0	9 (1.27)
Trauma	0	0	48	0	48 (6.75)

IgAN, immunoglobulin A nephropathy; PSGN, poststreptococcal glomerulonephritis; GN, glomerulonephritis; CAKUT, congenital anomalies of kidney and urinary tract; ADPKD, autosomal dominant polycystic kidney disease; TBMD, thin basement membrane disease.

Table 3. Causes of persistent microscopic hematuria

	Vehaskari et al. (1979) [11]	Trachtman et al. (1984) [12]	Piqueras et al. (1998) [13]	Lin et al. (2001) [14] ^{a)}	Bergstein et al. (2005) [5]	Lee et al. (2006) [15]	Moghtaderi et al. (2014) [16]	Guven et al. (2016) [17]	Summary No. (%)
No diagnosis/ normal	22	25	32	73	274	136	5	97	664 (54.9)
TBMD	0	10	23	9	0	97	0	2	141 (11.7)
IgAN	2	1	39	31	1	46	0	0	120 (9.92)
Hypercalciuria	0	0	4	17	57	0	7	0	85 (7.02)
Lupus	0	0	0	84	0	1	0	0	85 (7.02)
Other GN	1	0	16	6	1	3	0	0	27 (2.23)
Hilar vasculopathy/vascular C3	0	5	15	0	0	0	0	0	20 (1.65)
UTI	0	0	0	19	0	0	0	0	19 (1.57)
PSGN	0	0	0	5	4	4	0	0	13 (1.07)
Nephrolithiasis	0	0	0	0	0	0	13	0	13 (1.07)
CAKUT	2	0	0	3	5	1	0	0	11 (0.91)
Alport syndrome	0	1	2	0	0	1	0	2	6 (0.50)
IgA vasculitis	0	0	0	3	0	0	0	0	3 (0.25)
Tumor	0	0	0	0	0	0	1	0	1 (0.08)
Blunt injury	0	0	0	1	0	0	0	0	1 (0.08)
Hemophilia	0	0	0	1	0	0	0	0	1(0.08)

TBMD, thin basement membrane disease; IgAN, immunoglobulin A (IgA) nephropathy; GN, glomerulonephritis; C3, complement 3; UTI, urinary tract infection; PSGN, poststreptococcal glomerulonephritis; CAKUT, congenital anomalies of kidney and urinary tract.

https://doi.org/10.3339/ckd.24.010 www.chikd.org 69

^{a)}The value of IgAN, PSGN, and other GN are 7; ^{b)}Greenfield et al. cases were excluded from the summary values for IgAN, PSGN, and other GN.

^{a)}Lin's study was a school screening study of Taiwanese, where most were asymptomatic, but some lupus patients developed symptoms during follow-up.



Evaluation of hematuria in children

Persistent hematuria in children should be differentiated by careful history taking, physical examination, blood and urine tests, and imaging studies, if indicated [19]. No cause of hematuria can be found in 40% to 70% of patients [20].

History taking

A detailed description of the urine is important to identify the origin of hematuria. Urine color, timing (initial, terminal, throughout the urinary stream), persistence, and presence of blood clots should be assessed. The history taking should include recent trauma, fever, strenuous exercise, recent respiratory or skin infection, menstruation, etc. at the time of urinalysis. Look for decreased urine output or weight change, lower urinary tract symptoms, flank pain, and fever, as well as any associated extra-renal symptoms such as rash, joint pain, abdominal pain/blood in stool, and eye/hearing problems. Be sure to check for recurrent gross hematuria, purpura or blood clotting disorders, infections, and medications such as antibiotics, anticancer drugs, anti-inflammatory drugs, anticonvulsants, and calcium/vitamin D supplements. It is also important to check for a family history of kidney disease (persistent hematuria, chronic kidney disease, glomerulonephritis, cystic kidney disease, hearing loss, etc.).

Physical examination

The patient's physical examination should include measurement of blood pressure, height, weight and assessment for generalized or localized edema. Furthermore, patients with a family history of kidney disease should undergo comprehensive examinations of their hearing and ocular systems.

Urinalysis

The dipstick uses a chromogenic reaction (occult blood) to detect the presence of heme protein in urine. Urine can also test positive for occult blood in the presence of hemoglobinuria or myoglobinuria. The stick should be dipped into the urine, the excess urine should be shaken off, and the results can be read in 1 minute. Care should be taken as false negatives (diluted urine, vitamin C overdose, reducing agents such as formalin) and false positives (hemoglobinuria, myoglobinuria, concentrated urine, etc.) are possible. A result of 1+ is considered a positive occult blood reaction. If the occult blood test is positive, microscopic examination will reveal the presence of RBCs in the urine. Urine microscopy can reveal RBC morphology, RBC casts and urinary crystals. A predominance of dysmorphic erythrocytes (>25%-75%), acanthocytes (>5%), or RBC casts suggests glomerular hematuria, and urinary crystals (crystalluria-calcium oxalate crystals) suggest non-glomerular causes, such as hypercalciuria [21,22]. The single voided urine calcium to creatinine (Cr) ratio (urine calcium [mg/dL]/urine Cr [mg/dL]) is considered

Table 4. Causes of persistent microscopic hematuria with proteinuria

Cause	Vehaskari et al. (1979) [<mark>11</mark>]	Hisano and Ueda (1989) [18]	Lin et al. (2001) [14]	Lee et al. (2006) [15]	Guven et al. (2016) [<mark>17</mark>]	Summary, No. (%)
TBMD	0	0	1	130	1	132 (31.1)
IgAN	0	29	12	75	0	116 (27.3)
Other GN ^{a)}	1	25	13	18	2	59 (13.9)
No diagnosis/normal	4	0	7	40	1	52 (12.2)
Lupus	0	1	30	0	0	31 (7.29)
IgA vasculitis	0	10	0	0	0	10 (2.35)
Orthostatic proteinuria	0	0	8	0	0	8 (1.88)
PSGN	0	0	2	4	0	6 (1.41)
Alport syndrome	0	1	0	3	1	5 (1.18)
VUR	0	0	2	0	0	2 (0.47)
ATN	0	0	1	0	0	1 (0.24)
Polyarthritis	1	0	0	0	0	1 (0.24)
Hypercalciuria	0	0	1	0	0	1 (0.24)
Blunt injury	0	0	1	0	0	1 (0.24)

 $TBMD, thin\ basement\ membrane\ disease;\ IgAN,\ immunoglobulin\ A\ (IgA)\ nephropathy;\ GN,\ glomerulonephritis;\ PSGN,\ poststreptococcal\ glomerulonephritis;\ VUR,\ vesicoureteral\ reflux;\ ATN,\ acute\ tubular\ necrosis.$

70 www.chikd.org https://doi.org/10.3339/ckd.24.010

^{a)}Membranoproliferative glomerulonephritis, mesangial proliferative glomerulonephritis, focal segmental glomerulosclerosis, minimal change disease, complement 3 glomerulonephritis, hemolytic uremic syndrome.



positive for calciuria if the results are ≥0.2 in patients 2 years of age or older, ≥ 0.4 in patients 1–2 years of age, ≥ 0.6 in patients 6–12 months of age, and ≥0.8 mg/mg in patients younger than 6 months of age [23]. The 24-hour urine test is considered positive for calciuria if the calcium excretion is $\geq 4 \,\mathrm{mg/kg}$ [23].

If persistent hematuria is accompanied by proteinuria, it is likely to be of glomerular origin and should be evaluated by qualitative and quantitative proteinuria testing. However, orthostatic proteinuria is common in children, so urine should be collected immediately upon awakening to rule this out. The dipstick test is a qualitative test for proteinuria where the positive threshold depends on the urine specific gravity; if the specific gravity is <1.010, it shows trace amounts of protein, and if the specific gravity is >1.015, proteinuria should be suspected at >1+. In this case, a quantitative test should be performed to confirm proteinuria. There are two ways to quantify protein in urine: a single urine collection and a 24-hour urine collection. A single voided urine protein to Cr ratio (urine protein [mg/dL]/urine Cr [mg/dL]) is considered positive for proteinuria if the results are ≥0.2 in patients 2 years of age or older and ≥0.5 in patients younger than 2 years of age. Single voided urine albumin to Cr ratio (urine albumin [mg/dL]/urine Cr [mg/dL]) is considered positive for proteinuria if the results are ≥30 mg/g Cr. The 24hour urine test is considered positive for proteinuria if the results are $\geq 100 \text{ mg/m}^2/\text{day}$ (or $\geq 4 \text{ mg/m}^2/\text{hr}$) or $\geq 150 \text{ mg/day}$ [22]. However, due to the mixing of urine during the daytime, protein above the reference value may be detected even in cases of orthostatic proteinuria.

Estimating kidney function

Serum Cr or cystatin C can be used to estimate glomerular filtration rate. A rate of more than 90 mL/min/1.73 m² indicates normal function. Typically, the Bedside Schwartz equation is used, which uses Cr and height, and sometimes an equation that takes cystatin C into account is used as well (Table 5) [24,25].

Additional tests

Depending on the results of the initial assessment, the following optional tests may be performed (Fig. 2) [26]. For glomerular hematuria, serum complements 3 and 4, antinuclear antibody, double-stranded DNA antibody, anti-neutrophil cytoplasmic antibody, hepatitis B virus antigen/antibody, kidney biopsy, and

Table 5. Estimated glomerular filtration rate in children

1. Bedside Schwartz equation

eGFR= 0.413 × (Height [cm]/Serum Cr [IDMS Cr, mg/dL])

2. Cr-cystatin C-based CKiD equation

eGFR = 39.8 × (Height [cm]/serum Cr×100) $^{0.456}$ × (1.8/CysCa)[mg/L]) $^{0.418}$ × (30/BUN [mg/dL]) $^{0.079}$ × (1.076male) (1.00female) × (Height [cm]/140)0.179

eGFR, estimated glomerular filtration rate; Cr, creatinine; IDMS, isotope dilution mass spectrometry; CKiD, The Chronic Kidney Disease in Children Cohort Study; CysC, cystatin C; BUN, blood urea nitrogen.

a) If the cystatin C measurement is calibrated according to the International Federation for Clinical Chemistry and Laboratory Medicine calibration, use the cystatin C/1.17 value.

Persistent asymptomatic hematuria Follow-up Check for relevant medical and Referral to pediatric nephrologist/ family histories pediatric urologist With no With Urinalysis and microscopy using a Physical examination abnormal abnormal morning urine sample, including Additional testing (performed Urinalysis and microscopy findings findings urine protein quantification First morning urine protein to selectively) Blood pressure measurement creatinine ratio · Serum complements 3 and 4 Growth assessment · ANA, anti-dsDNA, ANCA, HBV Urine calcium to creatinine ratio Serum BUN, creatinine antigen Kidney and bladder ultrasound · Kidney biopsy Gross hematuria (recommended) · Genetic testing · Microscopic hematuria · Abdominal computed tomography (considered) · Cystoscopy

Fig. 2. Initial diagnostic process for children with persistent asymptomatic hematuria. BUN, blood urea nitrogen; ANA, antinuclear antibody; anti-dsDNA, anti-double-stranded DNA; ANCA, anti-neutrophil cytoplasmic antibody; HBV, hepatitis B virus. Modified from Park et al. Kidney Res Clin Pract 2024 Mar 7 [Epub]. https://doi.org/10.23876/j.krcp.23.231 [26].



genetic testing may be performed to identify the underlying disease; for non-glomerular hematuria, Doppler ultrasound, abdominal computed tomography, genetic testing, and cystoscopy may be considered.

Conclusion

There are many causes of hematuria in children, and if it persists, the diagnostic process includes taking a detailed history, physical examination, and laboratory and imaging studies. Children with findings suggestive of glomerulonephritis, such as proteinuria, hypertension, persistently decreased kidney function, or decreased serum complement 3, a family history of kidney disease, or congenital or acquired structural abnormalities, should be referred to a pediatric nephrologist. Furthermore, even if the cause of hematuria is not identified at the time of initial diagnosis, regular follow-up is imperative, as unresolved hematuria can potentially lead to chronic kidney disease.

Conflicts of interest

Eujin Park, Myung Hyun Cho, Hyun Kyung Lee, Hee Gyung Kang, Jin-Soon Suh, and Eun Mi Yang are editorial board members of the journal but were not involved in the peer reviewer selection, evaluation, or decision process of this article. No other potential conflicts of interest relevant to this article were reported.

Funding

This study has been supported by the Korean Society of Pediatric Nephrology.

Author contributions

Conceptualization: HGK

Data curation: SWK, SJK, MB, YHA, MHC, HKL, KHH, YLK, MC

Funding acquisition: HGK
Investigation: JSS, EMY
Visualization: EP, HGK, EMY
Writing-original draft: EP, JSS, EMY
Writing-review & editing: EP, EMY
All authors read and approved the final manuscript.

References

- 1. Kliegman RM, Stanton B, St Geme JW, Schor NF, Behrman RE, Nelson WE. Nelson textbook of pediatrics. 21th ed. Elsevier; 2019.
- 2. Geary DF, Schaefer F. Pediatric kidney disease. 2nd ed. Elsevier; 2016.
- 3. Bignall ONR 2nd, Dixon BP. Management of hematuria in children. Curr Treat Options Pediatr 2018:4:333-49.
- **4.** Vedula R, Iyengar AA. Approach to diagnosis and management of hematuria. Indian J Pediatr 2020;87:618-24.
- Bergstein J, Leiser J, Andreoli S. The clinical significance of asymptomatic gross and microscopic hematuria in children. Arch Pediatr Adolesc Med 2005:159:353-5.
- 6. Youn T, Trachtman H, Gauthier B. Clinical spectrum of gross hematuria in pediatric patients. Clin Pediatr (Phila) 2006;45:135-41.
- 7. Greenfield SP, Williot P, Kaplan D. Gross hematuria in children: a tenyear review. Urology 2007;69:166-9.
- 8. Mishra K, Kumar M, Patel A, Singh L, Zanak KD. Clinico-etiologic profile of macroscopic hematuria in children: a single center experience. Indian Pediatr 2022;59:25-7.
- Kashtan CE, Gross O. Clinical practice recommendations for the diagnosis and management of Alport syndrome in children, adolescents, and young adults-an update for 2020. Pediatr Nephrol 2021;36:711-9.
- Clark M, Aronoff S, Del Vecchio M. Etiologies of asymptomatic microscopic hematuria in children: systematic review of 1092 subjects. Diagnosis (Berl) 2015;2:211-6.
- Vehaskari VM, Rapola J, Koskimies O, Savilahti E, Vilska J, Hallman N. Microscopic hematuria in school children: epidemiology and clinicopathologic evaluation. J Pediatr 1979;95(5 Pt 1):676-84.
- 12. Trachtman H, Weiss RA, Bennett B, Greifer I. Isolated hematuria in children: indications for a renal biopsy. Kidney Int 1984;25:94-9.
- 13. Piqueras AI, White RH, Raafat F, Moghal N, Milford DV. Renal biopsy diagnosis in children presenting with haematuria. Pediatr Nephrol 1998;12:386-91.
- 14. Lin CY, Hsieh CC, Chen WP, Yang LY, Wang HH. The underlying diseases and follow-up in Taiwanese children screened by urinalysis. Pediatr Nephrol 2001;16:232-7.
- 15. Lee YM, Baek SY, Kim JH, Kim DS, Lee JS, Kim PK. Analysis of renal biopsies performed in children with abnormal findings in urinary mass screening. Acta Paediatr 2006;95:849-53.
- **16.** Moghtaderi M, Noohi AH, Safaeyan B, Abbasi A, Sabsechian M, Meherkash M. Screening for microscopic hematuria in school-age children of Gorgan City. Iran J Kidney Dis 2014;8:70-2.
- 17. Guven S, Gokce I, Deniz NC, Altuntas U, Yildiz N, Alpay H. Clinical and histopathological features of asymptomaticpersistent microscopic

72 www.chikd.org https://doi.org/10.3339/ckd.24.010



- hematuria in children. Turk J Med Sci 2016;46:1707-11.
- 18. Hisano S, Ueda K. Asymptomatic haematuria and proteinuria: renal pathology and clinical outcome in 54 children. Pediatr Nephrol 1989;3:229-34.
- 19. Horie S, Ito S, Okada H, Kikuchi H, Narita I, Nishiyama T, et al. Japanese guidelines of the management of hematuria 2013. Clin Exp Nephrol 2014;18:679–89.
- 20. Brown DD, Reidy KJ. Approach to the child with hematuria. Pediatr Clin North Am 2019;66:15-30.
- 21. Hamadah AM, Gharaibeh K, Mara KC, Thompson KA, Lieske JC, Said S, et al. Urinalysis for the diagnosis of glomerulonephritis: role of dysmorphic red blood cells. Nephrol Dial Transplant 2018;33:1397-403.
- 22. Kidney Disease: Improving Global Outcomes (KDIGO) Glomerular
 Diseases Work Group. KDIGO 2021 clinical practice guideline for the
 management of glomerular diseases. Kidney Int 2021;100(4S):S1-

276.

- 23. Schwartz GJ, Munoz A, Schneider MF, Mak RH, Kaskel F, Warady BA, et al. New equations to estimate GFR in children with CKD. J Am Soc Nephrol 2009;20:629-37.
- **24.** Kovacevic L. Diagnosis and management of nephrolithiasis in children. Pediatr Clin North Am 2022;69:1149-64.
- **25.** Schwartz GJ, Schneider MF, Maier PS, Moxey-Mims M, Dharnidharka VR, Warady BA, et al. Improved equations estimating GFR in children with chronic kidney disease using an immunonephelometric determination of cystatin C. Kidney Int 2012;82:445-53.
- 26. Park E, Kim SW, Kim SJ, Baek M, Ahn YH, Yang EM, et al. Asymptomatic hematuria in children: Korean Society of Pediatric Nephrology recommendations for diagnosis and management. Kidney Res Clin Pract 2024 Mar 7 [Epub]. https://doi.org/10.23876/j.krcp.23.231.