eISSN 2005-8330 https://doi.org/10.3348/kjr.2022.0538 Korean J Radiol 2023;24(1):1-5



2022 Korean Liver Cancer Association-National Cancer Center Korea Practice Guidelines for Imaging Diagnosis of Hepatocellular Carcinoma: What's New?

Ijin Joo^{1, 2}, Jeong Min Lee^{1, 2, 3}, Young Hwan Koh⁴, Sang Hyun Choi⁵, Sunyoung Lee⁶, Jin Wook Chung^{1, 2, 3}

¹Department of Radiology, Seoul National University Hospital, Seoul, Korea; ²Department of Radiology, Seoul National University College of Medicine, Seoul, Korea; ³Institute of Radiation Medicine, Seoul National University Medical Research Center, Seoul, Korea; ⁴Center for Liver and Pancreatobiliary Cancer and Department of Radiology, National Cancer Center, Goyang, Korea; ⁵Department of Radiology and Research Institute of Radiology, Asan Medical Center, University of Ulsan College of Medicine, Seoul, Korea; ⁶Department of Radiology and Research Institute of Radiological Science, Severance Hospital, Yonsei University College of Medicine, Seoul, Korea

Take-home points

- According to the 2022 Korean Liver Cancer Association-National Cancer Center Korea practice guidelines for hepatocellular carcinoma (HCC), nodules that do not meet the noninvasive diagnostic criteria for "definite" HCC can be categorized as either "probable" HCC or "indeterminate" nodules on the basis of the ancillary findings of the first-line imaging study.
- Diagnostic examinations recommended for "probable" HCC and "indeterminate" nodules have been elaborated.
- Contrast-enhanced ultrasound with a Kupffer cellspecific contrast agent has been adopted as a second-line imaging study for HCC diagnosis.
- The imaging criteria for "probable" HCC have been modified to differ in their application depending on whether arterial phase hyperenhancement is present.

Received: August 1, 2022 **Accepted:** September 20, 2022 **Corresponding author:** Ijin Joo, MD, Department of Radiology, Seoul National University Hospital, Seoul National University College of Medicine, 101 Daehak-ro, Jongno-gu, Seoul 03080, Korea.

• E-mail: hijijin@gmail.com

This is an Open Access article distributed under the terms of the Creative Commons Attribution Non-Commercial License (https://creativecommons.org/licenses/by-nc/4.0) which permits unrestricted non-commercial use, distribution, and reproduction in any medium, provided the original work is properly cited. An updated version (v2022) of the Korean Liver Cancer Association (KLCA)-National Cancer Center (NCC) Korea practice guidelines for hepatocellular carcinoma (HCC) management has recently been released [1]. Several important changes have been made since the previous version (v2018) [2] pertaining to the imaging diagnosis of HCC, after considering published research and practical issues.

In addition, the KLCA-NCC v2022 guidelines define imaging features using the standardized Liver Imaging Reporting and Data System (LI-RADS) lexicon (https://www. acr.org/Clinical-Resources/Reporting-and-Data-Systems/ LI-RADS), which was last updated in 2021. However, the definition of "washout" on gadoxetic acid-enhanced magnetic resonance imaging (MRI) in the KLCA-NCC v2022 guidelines (that is, it can be assessed in the portal venous, transitional, or hepatobiliary phase) differs from that in the LI-RADS lexicon (that is, it should be assessed only in the portal venous phase); moreover, it is the same as that in the KLCA-NCC v2018 guidelines. Furthermore, the LI-RADS lexicon is only available for contrast-enhanced ultrasound (CEUS) with a blood-pool contrast agent; it is not available for CEUS with a Kupffer cell-specific contrast agent.

Diagnostic Algorithm

The KLCA-NCC guidelines v2022 allow for HCC diagnosis using both first- and second-line imaging studies. First-line imaging studies include multiphasic computed tomography



(CT) and multiphasic MRI (with an extracellular contrast agent or a hepatocyte-specific contrast agent). Conversely, second-line imaging studies include multiphasic CT and MRI and CEUS (with a blood-pool or Kupffer cell-specific contrast agent).

In the diagnostic algorithm of the KLCA-NCC v2018 guidelines, the only recommendation in cases where "definite" HCC cannot be diagnosed on the basis of the first-line imaging findings is a second-line imaging study [2]. However, in real-world practice, it may be difficult to conduct an additional study with an alternative imaging modality owing to constraints related to patient characteristics or the medical environment. Moreover, core-needle biopsy is sometimes performed instead of an additional imaging study to confirm HCC. To provide a more practical guide for nodules that are not definitively diagnosed on the basis of the first-line imaging findings, the algorithm has been changed in the KLCA-NCC v2022 quidelines to include multiple options such as a second-line imaging study, follow-up imaging using the same modality as that of the first-line study, and biopsy.

If an imaging diagnosis of "definite" HCC cannot be established, the nodule can be categorized as "probable" HCC or "indeterminate" nodule on the basis of the ancillary imaging features of HCC. We have described the imaging diagnoses of "probable" HCC and "indeterminate" nodule in detail subsequently. Unlike the KLCA-NCC v2018 guidelines, which recommend classification into "probable" HCC and "indeterminate" nodule based on second-line imaging findings, the KLCA-NCC v2022 guidelines recommend categorization according to the ancillary imaging features in the first-line study. This change was driven by the idea that the classification of lesions according to the relative probability of HCC or relative risk of future progression would help determine the appropriate next step after the first-line imaging study. In the KLCA-NCC v2022 guidelines, a follow-up imaging study using one of the first-line imaging modalities is an option after the first-line study, and follow-up imaging is recommended within 3 months for "probable" HCC and within 6 months for "indeterminate" nodule. The two versions (v2022 and v2018) of the diagnostic algorithm are compared in Figure 1.

CEUS with a Kupffer Cell-Specific Contrast Agent

The updated KLCA-NCC guidelines (v2022) are the first

major guidelines to adopt CEUS with a blood-pool contrast agent (e.g., Sonovue[®]/Lumason[®] and Luminity[®]/Definity[®]) and Kupffer cell-specific contrast agent (e.g., Sonazoid®) as diagnostic modalities for HCC. The previous version (v2018) of the KLCA-NCC quidelines only included CEUS with a blood-pool contrast agent as a secondary imaging tool; this was also the case in the 2018 version of the European Association for the Study of the Liver guidelines [3]. CEUS with a Kupffer cell-specific contrast agent has been adopted in the 2017 version of the Asian Pacific Association for the Study of the Liver guidelines, although CEUS with a bloodpool contrast agent has not been adopted [4]. The decision to add CEUS with a Kupffer cell-specific contrast agent to the diagnostic imaging modalities of KLCA-NCC v2022 is based on recent studies demonstrating that its diagnostic performance is good and comparable with that of CEUS with a blood-pool contrast agent and multiphasic CT and MRI [5-7]. However, as in the KLCA-NCC v2018 guidelines, CEUS is only recommended as a second-line imaging study because of its limitations in determining tumor extent and staging.

In the KLCA-NCC v2022 guidelines, the diagnostic criteria for "definite" HCC, based on the findings of CEUS with a Kupffer cell-specific contrast agent, are arterial phase hyperenhancement (APHE) with late (\geq 60 seconds) and mild washout or washout appearance in the Kupffer phase. They differ from the criteria for CEUS with a blood-pool contrast agent in that the washout appearance in the Kupffer phase is included. Because the Kupffer phase is a post-vascular phase and "washout" reflects hemodynamic properties, "washout in the Kupffer phase" may be a misnomer. However, the KLCA-NCC v2022 guidelines include extended criteria for washout and use "washout in the Kupffer phase" to indicate that the Kupffer phase defect (relative hypo-enhancement compared with the liver parenchyma) can be considered as an alternative for washout. Recent studies have shown that the extended criteria for washout that include the Kupffer phase show better sensitivity for HCC diagnosis without significant loss of specificity than do those that do not include the Kupffer phase [8,9]. These results are similar to those obtained for extended criteria for washout that include the hepatobiliary phase of MRI with a hepatocyte-specific contrast agent [10,11]. To exclude non-HCC malignancies or hemangiomas, the diagnostic criteria for CEUS with either a blood-pool or Kupffer cell-specific contrast agent should not be applied to lesions with rim or peripheral globular enhancement



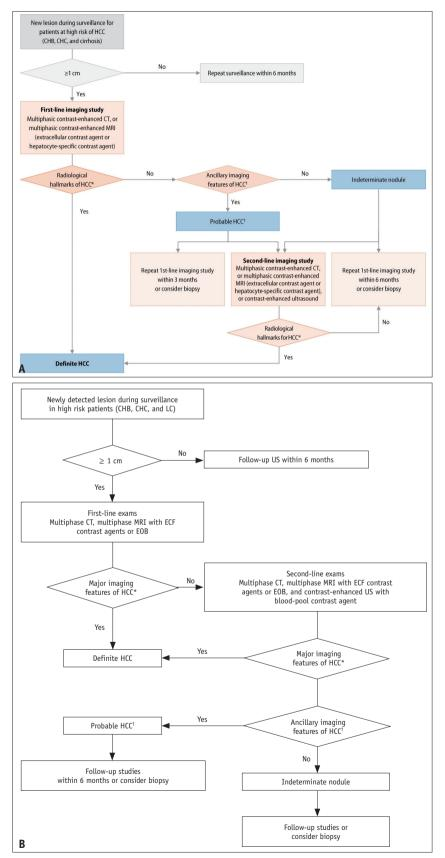

Fig. 1. Diagnostic algorithms of the 2022 version (A) and 2018 version (B) of the KLCA-NCC guidelines. Adapted from KLCA and NCC. Korean J Radiol 2022;23:1126-1240 [1] and Korean J Radiol 2019;20:1042-1113 [2]. KLCA = Korean Liver Cancer Association, NCC = National Cancer Center

Korean Journal of Radiology

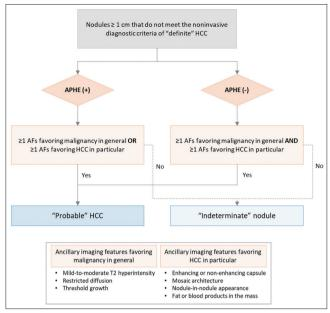

Fig. 2. Diagnostic algorithm of the 2022 version of the KLCA-NCC guidelines for classifying lesions as "probable" HCC or "indeterminate" nodule on the basis of multiphasic contrastenhanced CT or MRI. AF = ancillary feature, APHE = arterial phase hyperenhancement, CT = computed tomography, KLCA = Korean Liver Cancer Association, MRI = magnetic resonance imaging, NCC = National Cancer Center

in the arterial phase, early washout within 60 seconds, or punched-out pattern of washout within 120 seconds.

Imaging Diagnosis of "Probable" HCC

The imaging criteria for "probable" HCC were modified in KLCA-NCC v2022 guidelines to make their application dependent on the presence of APHE (Fig. 2). Specifically, in nodules ≥ 1 cm that do not meet the noninvasive diagnostic criteria for "definite" HCC, a diagnosis of "probable" HCC can be established on the basis of the ancillary imaging features. Nodules without APHE can be diagnosed as "probable" HCC only when the lesion fulfills at least one item from each of the following: 1) ancillary imaging features favoring malignancy in general (mild-to-moderate T2 hyperintensity, restricted diffusion, and threshold growth) and 2) ancillary imaging features favoring HCC in particular (enhancing or non-enhancing capsule, mosaic architecture, nodule-in-nodule appearance, and fat or blood products in the mass). However, nodules with APHE but without washout can be diagnosed as "probable" HCC when at least one of the ancillary imaging features in either of the aforementioned two lists is present.

According to the KLCA-NCC v2018 guidelines, nodules

can be diagnosed as "probable" HCC when at least one item from each of the two lists of ancillary imaging features is present, regardless of the presence of APHE. However, in the updated guidelines (v2022), "probable" HCC can be diagnosed more easily in nodules with APHE than in those without APHE. This change was based on studies demonstrating that lesions with APHE had a higher probability of HCC and chance of progression to HCC than did those without APHE [12-14]. As discussed in the "Diagnostic algorithm" section, classifying lesions as "probable" HCC or "indeterminate" nodule is important because it affects the selection of the next diagnostic step. The diagnostic ability of these new criteria for "probable" HCC should be evaluated in future studies.

Key words

HCC; KLCA-NCC; Guideline; Recommendation; Diagnosis

Availability of Data and Material

Data sharing does not apply to this article as no datasets were generated or analyzed during the current study.

Conflicts of Interest

Ijin Joo and Jeong Min Lee who is on the editorial board of the *Korean Journal of Radiology* was not involved in the editorial evaluation or decision to publish this article. All remaining authors have declared no conflicts of interest.

ORCID iDs

```
Ijin Joo
https://orcid.org/0000-0002-1341-4072
Jeong Min Lee
https://orcid.org/0000-0003-0561-8777
Young Hwan Koh
https://orcid.org/0000-0002-4598-6956
Sang Hyun Choi
https://orcid.org/0000-0002-6898-6617
Sunyoung Lee
https://orcid.org/0000-0002-6893-3136
Jin Wook Chung
https://orcid.org/0000-0002-1090-6872
```

Funding Statement

None



REFERENCES

- Korean Liver Cancer Association (KLCA), National Cancer Center (NCC) Korea. 2022 KLCA-NCC Korea practice guidelines for the management of hepatocellular carcinoma. *Korean J Radiol* 2022;23:1126-1240
- 2. Korean Liver Cancer Association (KLCA), National Cancer Center (NCC). 2018 Korean Liver Cancer Association-National Cancer Center Korea practice guidelines for the management of hepatocellular carcinoma. *Korean J Radiol* 2019;20:1042-1113
- European Association for the Study of the Liver. EASL clinical practice guidelines: management of hepatocellular carcinoma. J Hepatol 2018;69:182-236
- 4. Omata M, Cheng AL, Kokudo N, Kudo M, Lee JM, Jia J, et al. Asia-Pacific clinical practice guidelines on the management of hepatocellular carcinoma: a 2017 update. *Hepatol Int* 2017;11:317-370
- 5. Yang Y, Liu C, Yan J, Liu K. Perfluorobutane contrast-enhanced ultrasonography for the diagnosis of HCC: a systematic review and meta-analysis. *Abdom Radiol (NY)* 2021;46:4619-4628
- 6. Kang HJ, Lee JM, Yoon JH, Lee K, Kim H, Han JK. Contrastenhanced US with sulfur hexafluoride and perfluorobutane for the diagnosis of hepatocellular carcinoma in individuals with high risk. *Radiology* 2020;297:108-116
- Hsiao CY, Chen PD, Huang KW. A prospective assessment of the diagnostic value of contrast-enhanced ultrasound, dynamic computed tomography and magnetic resonance imaging for patients with small liver tumors. *J Clin Med* 2019;8:1353
- 8. Kang HJ, Kim JH, Yoo J, Han JK. Diagnostic criteria of

perfluorobutane-enhanced ultrasonography for diagnosing hepatocellular carcinoma in high-risk individuals: how is late washout determined? *Ultrasonography* 2022:41:530-542

- Li L, Zheng W, Wang J, Han J, Guo Z, Hu Y, et al. Contrastenhanced ultrasound using perfluorobutane: impact of proposed modified LI-RADS criteria on hepatocellular carcinoma detection. AJR Am J Roentgenol 2022;219:434-443
- Kim DH, Choi SH, Kim SY, Kim MJ, Lee SS, Byun JH. Gadoxetic acid–enhanced MRI of hepatocellular carcinoma: value of washout in transitional and hepatobiliary phases. *Radiology* 2019;291:651-657
- 11. Joo I, Lee JM, Lee DH, Jeon JH, Han JK. Retrospective validation of a new diagnostic criterion for hepatocellular carcinoma on gadoxetic acid-enhanced MRI: can hypointensity on the hepatobiliary phase be used as an alternative to washout with the aid of ancillary features? *Eur Radiol* 2019;29:1724-1732
- 12. Tang A, Bashir MR, Corwin MT, Cruite I, Dietrich CF, Do RKG, et al. Evidence supporting LI-RADS major features for CT- and MR imaging-based diagnosis of hepatocellular carcinoma: a systematic review. *Radiology* 2018;286:29-48
- 13. Kim TK, Lee KH, Jang HJ, Haider MA, Jacks LM, Menezes RJ, et al. Analysis of gadobenate dimeglumine-enhanced MR findings for characterizing small (1-2-cm) hepatic nodules in patients at high risk for hepatocellular carcinoma. *Radiology* 2011;259:730-738
- 14. Sofue K, Burke LMB, Nilmini V, Alagiyawanna M, Muir AJ, Choudhury KR, et al. Liver imaging reporting and data system category 4 observations in MRI: risk factors predicting upgrade to category 5. *J Magn Reson Imaging* 2017;46:783-792