ORIGINAL ARTICLE



Primary bone augmentation leads to equally stable marginal tissue conditions comparing the use of xenograft blocks infused with BMP-2 and autogenous bone blocks: A 3D analysis after 3 years

Stefan P. Bienz¹ | Michael Payer² | Jenni Hjerppe¹ | Jürg Hüsler¹ | Norbert Jakse² | Patrick R. Schmidlin³ | Christoph H. F. Hämmerle¹ Ronald E. Jung¹ Daniel S. Thoma^{1,4}

Correspondence

Daniel S. Thoma, Clinic of Reconstructive Dentistry, Center of Dental Medicine, University of Zurich, Plattenstrasse 11, CH-8032 Zurich, Switzerland. Email: daniel.thoma@zzm.uzh.ch

Funding information

The study was supported by a grant from the Osteology Foundation Grant/Award Number: 06-004. Material support was granted by Geistlich Pharma AG and **Dentsply Sirona**

Abstract

Objectives: To test whether or not primary bone augmentation using xenograft blocks infused with BMP-2 or autogenous bone blocks lead to similar results regarding the implant survival and 3D marginal soft tissue contours.

Methods: Twenty-four patients with an insufficient ridge width for implant placement in need of primary augmentation were randomly assigned to either a block of deproteinized bovine bone mineral infused with rhBMP-2 (BMP) or an intraorally harvested block of autogenous bone (ABB). At 4 months, 1-4 dental implants were placed in the regenerated area. After crown insertion and at 3 years, peri-implant tissue parameters, two- and three-dimensional radiographic parameters, and soft tissue contour changes were evaluated. Explorative mixed model analyses were performed. The level of significance was set at 5%.

Results: At the 3-year follow-up, 23 patients with 40 implants were evaluated. The implant survival rate was 100% in both groups. At baseline, the marginal hard tissue levels amounted to -0.4 ± 0.8 mm (mean \pm standard deviation) in the BMP group and -0.7 ± 1.0 mm in the ABB group. At 3 years, these values were -0.2 ± 0.4 mm (BMP) and -0.6 ± 1.0 mm (ABB). At baseline, the thickness of the buccal hard tissue at the level of the implant shoulder measured 1.1 \pm 1.1 mm (BMP) and 1.4 \pm 1.0 mm (ABB). At 3 years, it measured 0.9 \pm 0.9 mm (BMP) and 0.7 \pm 0.6 mm (ABB).

Conclusions: The present study demonstrated excellent implant survival rates and stable marginal hard tissue levels in both augmentation groups, 3 years after crown insertion. In addition, the clinical stability of soft and hard tissues was demonstrated in both groups.

KEYWORDS

autogenous bone block, bone morphogenetic protein 2, bone regeneration, cone beamcomputed tomography, dental implants, follow-up, guided bone regeneration

This is an open access article under the terms of the Creative Commons Attribution-NonCommercial License, which permits use, distribution and reproduction in any medium, provided the original work is properly cited and is not used for commercial purposes. © 2021 The Authors. Clinical Oral Implants Research published by John Wiley & Sons Ltd.

¹Clinic of Reconstructive Dentistry, University of Zurich, Zurich, Switzerland

²Department of Oral Surgery and Radiology, School of Dentistry, Medical University Graz, Graz, Austria

³Clinic of Preventive Dentistry, Periodontology and Cariology, University of Zurich, Zurich, Switzerland

⁴Department of Periodontology, College of Dentistry, Research Institute for Periodontal Regeneration, Yonsei University, Seoul, Korea

1 | INTRODUCTION

Dental implants placed in pristine bone render high survival rates over 10 years and more (Chappuis et al., 2013; Jemt, 2016; Simion et al., 2018). In the presence of a severely resorbed ridge or a complex three-dimensional defect, primary implant stability often times cannot be obtained. For these indications, an array of different techniques has been proposed to regenerate the missing hard tissue and allows for staged implant placement (Maiorana et al., 2005; Nevins & Mellonig, 1994; Sanz-Sánchez et al., 2015). Autogenous bone blocks are considered to be the gold standard for the treatment of these defects, rendering sufficient bone quantity and quality for dental implant placement (Naenni et al., 2019; Stern & Barzani, 2015). Interestingly, some studies have observed favorable marginal bone levels during the follow-up period (Chappuis et al., 2017; Mordenfeld et al., 2017), whereas other studies have reported higher marginal bone loss compared to the implants placed in the native bone (Thoma et al., 2019).

Limitations of the technique are the additional morbidity resulting from the harvesting procedure, including post-operative pain and sensory disturbances (Nkenke & Neukam, 2014; Raghoebar et al., 2007). In order to overcome the disadvantages of autogenous bone grafts, additional regenerative procedures have been proposed for primary ridge augmentation. Data obtained applying various combinations of bone substitute materials, membranes and biologic mediators demonstrated high graft stability and high implant survival rates (Briguglio et al., 2019; Jung et al., 2009; Meloni et al., 2019; Wessing et al., 2017).

Mid- to long-term outcomes are of key importance when it comes to the selection of a specific treatment modality. However, the number of studies reporting long-term outcomes of implants placed in previously augmented bone is strikingly low. The studies available are usually hampered either by study design, or by the number of patients, or by the length of the follow-up (Chappuis et al., 2017; Dasmah et al., 2013; Meijndert et al., 2017; Mordenfeld et al., 2017; Thoma et al., 2019; Urban et al., 2011). In addition, dental implants having been placed into augmented ridges should be assessed not only by traditional methods (e.g. periapical X-rays), but also by more modern methods such as three-dimensional X-rays and surface scans. This will then allow to assess the volume differences of the regenerated soft and hard tissues over time.

The aim of the present study was, therefore, to test whether or not primary bone augmentation using xenograft blocks infused with BMP-2 or autogenous bone blocks leads to similar results regarding implant survival and 3D marginal soft tissue contours.

2 | MATERIAL AND METHODS

The present clinical study reports a 3-year data of a prospective, randomized, controlled clinical trial comparing two different treatment modalities for primary ridge augmentation and staged implant placement. The study was performed at the Clinic of Reconstructive

Dentistry, University of Zurich, Zurich, Switzerland (14 patients) and at the Department of Oral Surgery and Radiology, School of Dentistry, Medical University Graz, Graz, Austria (10 patients). Partially edentulous patients in need of implant therapy were consecutively enrolled from April 2012 to December 2013. All participating patients gave their informed written consent. The local ethical committee of Zurich (KEK-ZH-Nr. 2010-0213/5) and Graz (24-372 ex 11/12) approved all the procedures and materials.

2.1 | Patients

Twenty-six female or male patients of at least 18 years of age were initially screened (Figure 1). The edentulous areas encompassed 1–4 sites in the posterior maxilla or mandible with an insufficient ridge width to placed dental implants. Further inclusion criteria were: Bleeding on probing and plaque control record <25%, no probing depth values exceeding 4 mm, smoking ≤10 cigarettes per day, tooth extraction at the defect site at least 3 months before without any augmentation procedures at the time and at least one natural tooth adjacent to the defect site(s). Specific exclusion criteria were pregnancy, breastfeeding, previous administration of InductOs[®], skeletal immaturity, any active malignancy, hypersensitivity, or allergy to the class of drugs and products under investigation.

2.2 | Procedure

The detailed procedure of the primary augmentation was described earlier (Thoma et al., 2018). In brief, at the time of the surgery, a sealed envelope was opened indicating the treatment modality. Twelve patients were treated with a primary augmentation with a block of deproteinized bovine bone mineral (DBBM) (Bio-Oss Spongiosa Block®; Geistlich Pharma AG) infused with rh-BMP-2 (InductOs®; Medtronic BioPharma, rhBMP-2 concentration 1.5 mg/ml) and covered with a native collagen membrane (Bio-Gide®; Geistlich Pharma AG) (group BMP). Due to varying dimensions of the defects, the effectively applied dose ranged between 0.2 mg and 0.6 mg of rh-BMP-2. Another 12 patients received an intraorally harvested autogenous bone block, covered with DBBM particles (Bio-Oss Granules[®]; Geistlich Pharma AG) and a native collagen membrane (Bio-Gide®; Geistlich Pharma AG) (group ABB). One patient lost the autogenous block following 3 weeks of healing and was replaced (Thoma et al., 2018). At 4 months, the area was anesthetized (Ultracain® D-S; Hoechst-Pharma AG) and a full-thickness flap elevated. Forty-two (BMP = 22; ABB = 20) dental implants were placed in the prosthetically ideal position according to the manufacturer's recommendation (Astra Osseospeed TX, Astra Tech Implant System; Dentsply Sirona). Additional guided bone regeneration (GBR) procedures were performed on buccal implant surfaces whenever necessary (at 14 implants in group BMP, at 11 implants in group ABB, Figure 1), using DBBM granules (Bio-Oss®; Geistlich Pharma AG) and a native collagen membrane (Bio-Gide®; Geistlich Pharma AG). After a healing

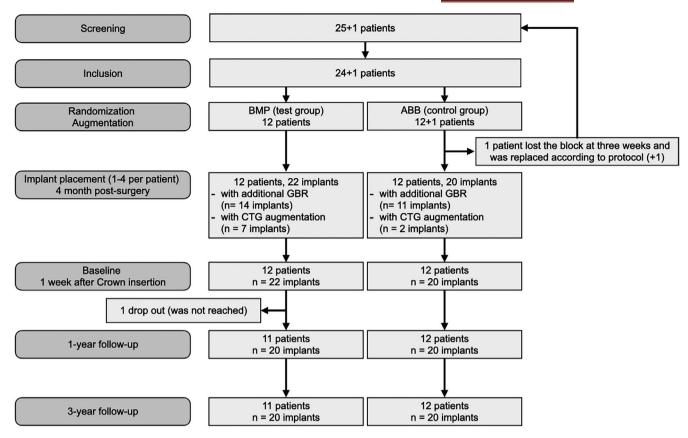

FIGURE 1 Patient flow of both study groups since initiation of the trial. ABB, primary augmentation with an autogenous bone block; BMP, primary augmentation with a xenogeneic block and rhBMP-2; CTG, connective tissue graft; GBR, guided bone regeneration

period of 3 months, a second-stage surgery was performed. Prior to the second-stage surgery, soft tissue augmentations by means of a connective tissue graft were performed depending on the soft tissue quality and esthetic indication (at seven implants in group BMP, at two implants in group ABB, Figure 1). After a healing period of at least 3 months following the implant placement, the second stage surgery was performed. Final impressions were taken and cement-or screw-retained restorations were inserted.

2.3 | Follow-up examinations

Baseline examinations were conducted 4–6 weeks after the insertion of the final reconstructions. Study-specific adverse events were recorded. These events included: General or local allergic reactions, fracture of the jaw, paresthesia, implant mobility, implant loss, implant fracture, formation of sequestrums, swelling, and pain. Plaque control record (PCR), probing depth (PD), and bleeding on probing (BOP) were evaluated at six sites around each implant and at the neighboring teeth. The amount of keratinized tissue (KT) was measured at the midfacial aspect of each implant and neighboring tooth. A partial arch, a-silicone impression, was taken of the reconstruction and the adjacent soft tissue contour. Single tooth x-rays were performed with the long-cone paralleling technique directing the central beam to the alveolar crest (Hawe X-ray film holder; Kerrhawe SA). Furthermore, cone beam-computed tomography (CBCT) scans

were taken using two different scanners: a Kavo 3D eXam scanner (Kavo Dental GmbH) at center 1 and a Planmeca Romexis scanner (Planmeca Oy) at center 2. The settings in center 1 were 160×40 mm for the field of view, 5 mA and 120 kV with a voxel size of 0.25 mm. The settings in center 2 were 160×80 mm for the field of view, 12 mA and 84 kV with a voxel size of 0.2 mm.

Similar measurements were performed at 1 year and at 3 years (Figure 2a-f). In addition to the study-related follow-up visits, patients were enrolled in an individual maintenance care program.

2.4 | Measurements

An image analysis software (ImageJ; National Institutes of Health) was used to measure the mesial and distal marginal hard tissue levels of each implant (MBL^{m+d}) based on the single tooth X-rays. The implant shoulder (IS) served as a reference and the thread pitch of 0.6 mm was used to adjust the scale. Mesial and distal values were averaged and the differences, i.e. changes between the time-points, were obtained (Figure 3a-c).

The DICOM data were imported into a digital implant planning software program (SMOP; Swissmeda AG). The buccal marginal hard tissue level of each implant (MBL^b) was assessed at the center of the implant measuring the distance between the IS and the first hard tissue to implant contact (Figure 4a). In addition, the thickness of the buccal hard tissue was measured at the level of the implant

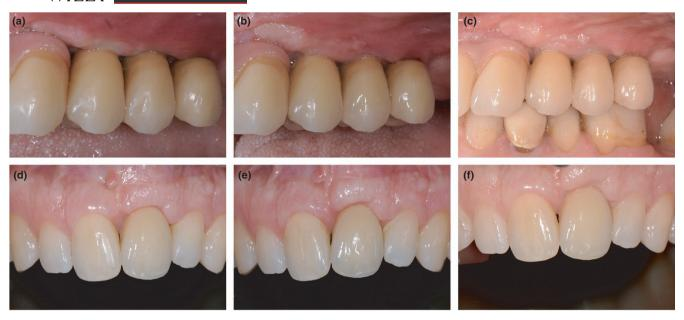

FIGURE 2 (a-f) Clinical pictures of a patient in group primary augmentation with a xenogeneic block and rhBMP-2 (BMP) at baseline (a), at 1 year (b), at 3 years (c), and for a patient treated in group primary augmentation with an autogenous bone block (ABB) (d-f)

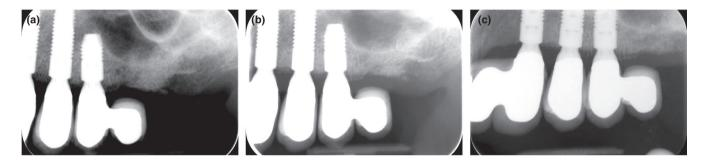

FIGURE 3 (a-c) Two-dimensional x-rays used for the evaluation of the marginal bone levels of the patient (BMP) are shown in Figure 2, with implants replacing maxillary premolars. (a) Baseline after crown insertion. (b) 1-year follow-up. (c) 3-year follow-up

shoulder BT⁰, and at 1, 2 and 3 mm below (BT¹, BT², BT³). For the above-mentioned analyses, the first hard tissue to implant contact was defined as the mineralized tissue being in direct contact with the implant surface. Due to prior augmentation procedures, anorganic bovine bone or mineralized structures of unclear histologic quality were included in this measurement.

Dental casts were fabricated based on the silicon impressions and digitized with a desktop scanner (Imetric 3D). The obtained standard tessellation language files (STL) were imported into the implant planning software and merged with the CBCTs. The following measurements of the overall tissue thickness were made using the implant as a fixed reference (performed for each implant): horizontally MT^h, vertically MT^v, and of the soft tissue contour MT^c (Figure 4b).

2.5 | Statistical analysis

Data were collected in a spreadsheet (Excel; Microsoft Corporation) and statistical analysis was conducted with a statistical analysis program (SAS 9.4; SAS Corp.). Mean, median, standard deviation,

and interquartile range were used to describe continuous variables, whereas counts and percentages were used for categorical variables. The primary endpoint was the clinically evaluated ridge width at 4 months following the primary augmentation (Thoma et al., 2018). The present study reports data up to 3 years post insertion of final restorations and all analyses are explorative. For the present analysis, the statistical unit was the implant, not the patient. For each time point, mixed models with groups as an independent factor were performed for the analysis of primary and secondary endpoints, taking within-subject dependencies into account. From these analyses, the 95% confidence intervals for the group mean differences were derived and presented in Tables 2 and 3 and in Appendix S1. As a result of the smaller sample sizes, also mixed model analyses with the two independent factors group and time with interaction term were considered as well. These two approaches did not always reveal the same results. For several models, data were categorized and dichotomized because the model assumptions were not satisfactory. The level of significance was set at p < .05. No correction of the multiple testing of the parameters was applied, up to the mixed models with the two factors group and time.

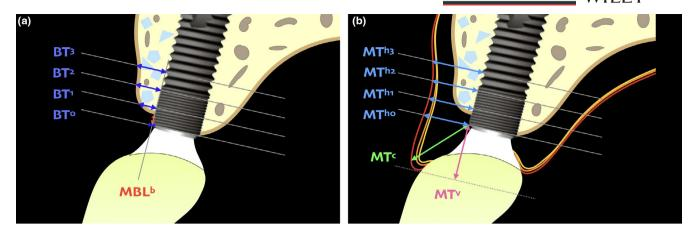

FIGURE 4 (a) Baseline cross-section of an implant at a lateral incisor position as evaluated in the CBCT scan. The midfacial marginal bone level (MBL^b) was measured on two-dimensional images. The buccal horizontal thickness of the bone (BT) was measured at the level of the implant shoulder (IS), and at 1, 2, 3 mm below. Measurements were repeated at 1 and at 3 years. (b) 3-year cross-section of the same implant, but in addition, the soft tissue contours were merged (red = baseline, orange = 1-year, yellow = 3-year). (c) According to the measurements on the level of the bone, the overall buccal tissue thickness (MT) was measured at the level of the implant shoulder (IS), and at 1, 2, 3 mm below and for each soft tissue contour. Moreover, a vertical and a 45° soft tissue contour measurement with the implant shoulder as a reference point was performed

TABLE 1 Characteristics of each group and overall, at the baseline visit (following the crown insertion), with patient-based and implant-based data

Jaseu uata							
	BMP		ABB		Total		
Group	Patients	Implants	Patients	Implants	Patients	Implants	
Number	12	22	12	20	24	42	
Age							
Years (Mean \pm SD)	56.3 ± 12.1		47.5 ± 17.7		52.1 ± 15.4		
Gender							
Female	4 (33.3%)		6 (50.0%)		10 (41.6%)		
Male	8 (66.7%)		6 (50.0%)		14 (58.4%)		
Center							
Zurich	8 (66.7%)	8 (66.7%) 13 (59.1%)		10 (50.0%)	14 (58.4%)	23 (54.8%)	
Graz	4 (33.3%)	(33.3%) 9 (40.9%)		6 (50.0%) 10 (50.0%)		19 (45.2%)	
Jaw							
Maxilla	5 (41.7%)	9 (40.9%)	8 (66.7%)	12 (60.0%)	13 (54.2%)	21 (50.0%)	
Mandible	7 (58.3%)	13 (59.1%)	4 (33.3%)	8 (40.0%)	11 (45.8%)	21 (50.0%)	
Site							
Incisor		8 (36.4%)		9 (45.0%)		17 (40.5%)	
Canine		2 (9.1%)		2 (10.0%)		4 (9.5%)	
Premolar		8 (36.4%)		7 (35.0%)		15 (35.7%)	
Molar		4 (18.2%)		2 (10.0%)		6 (14.3%)	

Abbreviations: ABB, primary augmentation with an autogenous bone block; BMP, primary augmentation with a xenogeneic block and rhBMP-2; SD, standard deviation.

3 | RESULTS

Twenty-six patients were initially screened and 23 completed the 3-year follow-up visit (Table 1, Figure 1). All implants survived, rendering a 100% survival rate for the BMP and ABB group, respectively. Two patients reported partial paresthesia at the recipient site, one

from each group. The patient in group ABB reported that the paresthesia persisted over the 3-year period. The patient in group BMP was lost to follow-up. No other study-specific adverse events were reported for up to 3 years. Additional GBR procedures were performed in 7 patients at 16 sites in the BMP group and in 7 patients at 11 sites in the ABB group.

3.1 | Clinical parameters

All clinical findings are summarized in Appendix S1, including the confidence intervals of the mean group differences 1. PCR remained low throughout the observation period with mean values ranging from $0.0 \pm 0.0\%$ to $14.1 \pm 18.6\%$ (\pm = standard deviation). Mean PD values ranged from 2.8 ± 0.6 mm to 3.3 ± 0.7 mm. BOP amounted to $0.0 \pm 0.0\%$ (BMP) and to $3.4 \pm 7.2\%$ (ABB) at baseline, and to $22.0 \pm 24.8\%$ (BMP) and to $21.6 \pm 21.0\%$ (ABB) at 3 years. KT decreased from 2.6 ± 1.0 mm (BMP) and 2.1 ± 0.8 mm (ABB) to 2.3 ± 1.3 mm (BMP) and 1.6 ± 1.0 mm (ABB) over time. For KT, the mixed model analysis with group and time as factors revealed significantly higher values for the BMP group at 3 years (p = .001) and a significant reduction over time in both groups (from crown insertion to 3 years; p = .001), but no significant results in the single factor mixed model (group only).

3.2 | Hard tissue analysis (x-rays, CBCTs)

The mean marginal hard tissue levels (MBL^{m+d}) amounted to -0.4 ± 0.8 mm (BMP) and -0.7 ± 1.0 mm (ABB) at baseline and to -0.2 ± 0.4 mm (BMP) and -0.6 ± 1.0 mm (ABB) at 3 years. The changes over time were minimal within the groups: 0.0 ± 0.2 mm (BMP) and 0.0 ± 0.4 mm (ABB). The confidence intervals (Table 2) did not reveal relevant differences in the group means. Mean marginal hard tissue levels on the buccal side (MBL^b) were -0.2 ± 0.3 mm (BMP) and -0.3 ± 0.9 mm (ABB) at baseline and -0.3 ± 0.5 mm (BMP) and -0.4 ± 0.9 mm (ABB) at 3 years. The changes amounted to -0.1 ± 0.2 mm (BMP) and -0.2 ± 0.4 mm (ABB). Mixed model analyses with group and time as factors revealed no statistically significant group or time effect (p > .10). All MBL values are shown in Figure 5.

The thickness of the buccal hard tissues at the level of the implant shoulder (BT°) was 1.1 ± 1.1 mm (BMP) and 1.4 ± 1.0 mm (ABB) at baseline. These values decreased to 0.9 ± 0.9 mm (BMP) and 0.7 ± 0.6 mm (ABB) at 3 years. The reduction from crown insertion to 3 years amounted to -0.3 ± 0.3 mm in group BMP and -0.6 ± 0.9 mm in group ABB and the reduction over time was statistically significant ($p \le .04$), but the groups did not differ statistically

significantly. The thickness of the buccal hard tissue was greater at more apical levels. Changes over time at BT³ amounted to -0.4 ± 0.6 mm in the BMP group and -0.4 ± 0.3 in the ABB group (all intergroup comparisons p > .05). Data are depicted in Table 2.

3.3 | Contour analysis (STL surface files)

Measurements are shown in Table 3. At baseline, the vertical soft tissue thickness (MT^v), measured from the implant shoulder, amounted to 3.1 ± 1.3 mm in the BMP group and to 2.8 ± 1.2 mm in the ABB group. The changes during the 3 years amounted to -0.3 ± 0.6 mm (BMP) and to -0.3 ± 0.5 mm (ABB). Mixed model analysis with the two factors revealed a statistically significantly thicker MT^v in the BMP group at 3 years (p = .03) and a decrease over time in both the groups (p < .0001); however, the models with a single factor (group) did not show significantly different group means. The changes of the buccal contour MT^c amounted to -0.4 ± 0.4 mm (BMP) and -0.2 ± 0.4 mm (ABB). The decrease from crown insertion to 3 years was demonstrated to be statistically significant in both groups ($p \le .005$), but the group means are not significantly different.

The overall tissue thickness (hard and soft tissue; horizontal measurements) revealed more favorable results for the group BMP. The distance between the implant and the buccal contour amounted to 2.8 ± 1.0 mm (BMP) vs. 2.4 ± 1.5 mm (ABB) at baseline and to 2.5 ± 1.2 mm (BMP) vs. 2.1 ± 1.5 mm (ABB) at 3 years (MT^{h0}). MT^{h0} was statistically significantly thicker in the BMP group at 3 years (p = .035), whereas the decrease from crown insertion to 3 years was statistically significant for both groups (p = .0005). The absolute values at MT^{h3} were 4.1 ± 1.2 mm (BMP) and 2.9 ± 1.4 mm (ABB) at baseline and 3.1 ± 1.3 mm (BMP) and 2.1 ± 1.5 mm (ABB) at 3 years.

3.4 | Combined analysis of hard and soft tissues

The implant shoulder was the reference point for several hard and soft tissue measurements. The difference between the hard tissue analysis and the overall tissue contour reveals the changes in the

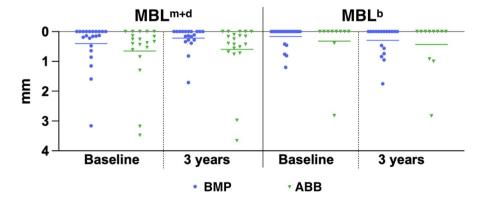

FIGURE 5 Scatterplot with combined mesial and distal marginal bone levels as well as buccal bone levels at baseline and at three years; ABB, primary augmentation with an autogenous bone block; BMP, primary augmentation with a xenogeneic block and rhBMP-2; MBL^b, buccal marginal bone levels; MBL^{m+d}, combined mesial and distal marginal bone levels

TABLE 2 Hard tissue parameters

Variable	Time point	Group	N (implant)	Mean	SD	Min	Median	IQR	Max	95% c.i. (BMP – ABB)
MBL ^{m+d} (mm)	Baseline	ВМР	22	-0.4	0.8	-3.2	0.1	0.5	0.0	(-0.38, 0.79)
		ABB	19	-0.7	1.0	-3.5	0.3	0.6	0.0	
	1 year	BMP	18	-0.3	0.3	-1.0	0.2	0.3	0.0	(-0.17, 0.97)
		ABB	16	-0.7	1.0	-3.3	0.4	0.6	0.0	
	3 years	BMP	20	-0.2	0.4	-1.7	0.1	0.3	0.0	(-0.18, 0.72)
		ABB	20	-0.6	1.0	-3.7	0.3	0.6	0.0	
	Baseline - 3 years	BMP	20	0.0	0.2	-0.6	0.0	0.2	0.6	(-1.28, 0.03)
		ABB	19	0.0	0.4	-1.1	0.0	0.3	0.7	
MBL ^b (mm)	Baseline	ВМР	22	-0.2	0.3	-1.2	0.0	0.0	0.0	(-0.29, 0.38)
		ABB	10	-0.3	0.9	-2.8	0.0	0.0	-2.8	
	1 year	ВМР	20	-0.2	0.5	-1.8	0.0	0.2	-1.8	(-0.47, 0.29)
		ABB	9	-0.1	0.2	-0.7	0.0	0.0	-0.7	
	3 years	ВМР	18	-0.3	0.5	-1.8	0.0	0.6	-1.8	(-0.28, 0.60)
		ABB	11	-0.4	0.9	-2.8	0.0	0.9	-2.8	
	Baseline - 3 years	ВМР	18	-0.1	0.2	-0.1	0.0	0.1	0.8	(-0.37, 0.03)
		ABB	8	-0.2	0.4	0.0	0.0	0.3	1.0	
BT ⁰ (mm)	Baseline	BMP	22	1.1	1.1	0.0	1.0	1.6	3.5	(-1.25, 0.41)
		ABB	10	1.4	1.0	0.0	1.5	1.7	2.7	
	1 year	BMP	20	1.2	1.1	0.0	1.1	1.7	4.1	(-0.92, 0.84)
		ABB	9	1.2	0.7	0.0	1.4	0.4	2.5	
	3 years	BMP	18	0.9	0.9	0.0	0.5	1.5	3.0	(-0.79, 0.72)
		ABB	10	0.7	0.6	0.0	0.6	1.3	1.6	
	Baseline - 3 years	BMP	18	-0.3	0.4	0.0	-0.2	0.5	-1.2	(-0.76, 0.26)
		ABB	6	-0.6	0.9	0.0	-0.2	1.2	-2.4	
BT ³ (mm)	Baseline	BMP	22	2.1	1.1	0.9	1.9	1.2	5.8	(-0.41, 1.00)
		ABB	12	1.7	0.7	0.3	1.8	0.8	2.7	
	1 year	BMP	20	2.0	1.0	1.1	1.8	1.0	5.4	(-0.19, 0.98)
		ABB	10	1.7	0.6	0.9	1.6	0.9	2.5	
	3 years	BMP	18	1.9	1.1	0.6	1.6	1.2	5.4	(-0.24, 1.09)
		ABB	11	1.3	0.6	0.4	1.2	0.7	2.4	
	Baseline – 3 years	BMP	18	-0.4	0.6	0.0	-0.4	0.3	-1.4	(-0.50, 0.29)
		ABB	9	-0.4	0.3	0.1	-0.4	0.3	-0.9	

Note: Same uppercase letters indicate a statistically significant difference (p < .05) according to the mixed model analyses.

Abbreviations: ABB, primary augmentation with an autogenous bone block; BMP, primary augmentation with a xenogeneic block and rhBMP-2; BT⁰, thickness of the bone at the level of the implant shoulder; BT³, thickness of the bone 3 mm beneath the implant shoulder; c.i., confidence interval; IQR, interquartile range; Max, maximum; MBL^b, buccal marginal bone levels; MBL^{m+d}, combined mesial and distal marginal bone levels; Min, minimum; N, number; SD, standard deviation.

soft tissue thickness. Vertically, the soft tissue changes at the buccal aspect were minimal: -0.1 ± 0.6 mm (n=18; BMP) and 0.0 ± 0.4 (n=8; ABB). Horizontally, the soft tissue changes at the level of the implant shoulder amounted to -0.1 ± 0.4 mm (n=12; BMP) and 0.5 ± 0.8 mm (n=8; ABB). In group ABB, the hard tissue loss of -0.6 ± 1.0 mm was, therefore, compensated and the overall contour remained almost unchanged. No satisfactory model could be calculated due to a limited number of measurements available.

4 | DISCUSSION

The present randomized-controlled clinical trial revealed at 3 years of follow-up: (i) A 100% survival rate of 40 implants in 23 patients; (ii) stable marginal hard tissue levels at proximal and buccal sites in both groups; (iii) a higher tissue thickness at the level of the implant shoulder in group BMP compared to group ABB; (iv) a clinically negligible loss buccal contour of 0.2–0.4 mm over 3 years in both groups.

TABLE 3 Soft tissue contour parameters

Variable	Time point	Group	N (implant)	Mean	SD	Min	Median	IQR	Max	95% c.i. (BMP – ABB)
MT ^v (mm)	Baseline	ВМР	20	3.1 ^b	1.3	1.5	2.8	2.1	6.4	(-0.43, 1.63)
		ABB	19	2.8 ^c	1.2	1.4	2.6	1.7	5.8	
	1 year	ВМР	16	3.0	1.3	1.3	2.6	1.5	6.2	(-0.99, 1.48)
		ABB	16	2.8	1.4	0.7	2.9	2.2	5.8	
	3 years	ВМР	19	3.0 ^{a,b}	1.4	1.2	2.8	1.6	6.5	(-0.46, 1.87)
		ABB	20	2.4 ^{a,c}	1.3	0.7	2.1	2.1	5.4	
	Baseline – 3 years	ВМР	19	-0.3	0.6	1.3	-0.1	0.7	-1.6	(-0.25, 0.29)
		ABB	19	-0.3	0.5	0.4	0.0	0.9	-1.1	
MT ^c (mm)	Baseline	ВМР	20	2.7 ^d	1.0	1.4	2.6	1.7	4.8	(-0.61, 1.02)
		ABB	19	2.5 ^e	1.4	1.2	2.2	1.5	7.0	
	1 year	ВМР	17	2.5	1.0	1.0	2.5	1.2	4.3	(-0.74, 0.97)
		ABB	16	2.5	1.5	0.6	2.2	1.5	7.1	
	3 years	ВМР	17	2.2 ^d	1.0	0.9	2.0	1.7	4.0	(-0.89, 1.15)
		ABB	20	2.2 ^e	1.4	0.4	1.9	1.8	6.7	
	Baseline – 3 years	ВМР	17	-0.4	0.4	0.2	-0.4	0.6	-1.2	(-0.50, 0.04)
		ABB	19	-0.2	0.4	0.1	-0.1	0.4	-1.1	
MT ^{h0} (mm)	Baseline	ВМР	17	2.8 ^g	1.0	1.4	2.9	1.2	5.2	(-1.56, 0.19)
		ABB	19	2.4 ^h	1.5	0.9	1.8	1.3	6.8	
	1 year	ВМР	15	2.8	1.0	1.1	2.8	1.3	5.1	(-1.28, 0.03)
		ABB	15	2.0	1.2	0.4	1.9	1.7	4.7	
	3 years	ВМР	16	2.5 ^{f,g}	1.2	1.0	2.3	1.9	5.4	(-0.28, 0.56)
		ABB	20	2.1 ^{f,h}	1.5	0.4	1.7	1.5	6.6	
	Baseline - 3 years	BMP	14	-0.5	0.6	0.0	-0.3	0.6	-1.8	(0.01, 0.58)
		ABB	19	-0.2	0.3	0.0	-0.1	0.3	-0.7	
MT ^{h3} (mm)	Baseline	ВМР	10	4.1	1.2	2.8	3.9	1.1	6.3	(-1.81, 0.23)
		ABB	16	2.9	1.4	1.3	2.4	1.8	6.2	
	1 year	ВМР	12	3.9	1.5	1.2	3.7	2.4	6.3	(-2.56, -0.70
		ABB	13	2.2	1.1	1.0	1.9	1.2	4.6	
	3 years	ВМР	9	3.1	1.3	1.5	3.5	1.7	5.3	(-2.20, 0.20)
		ABB	15	2.4	1.2	0.7	2.2	2.3	4.4	
	Baseline - 3 years	ВМР	7	-0.7	0.7	0.1	-0.7	0.9	-1.7	(-0.35, 0.77)
		ABB	12	-0.3	0.4	0.2	-0.2	0.5	-1.2	

Note: Same uppercase letters indicate a statistically significant difference (p < 0.05) according to the mixed model analyses.

Abbreviations: ABB, primary augmentation with an autogenous bone block; BMP, primary augmentation with a xenogeneic block and rhBMP-2; c.i., confidence interval; IQR, interquartile range; Max, maximum; Min, minimum; MT^c, buccal soft tissue contour measured from the implant shoulder; MT^{h0}, tissue thickness at the level of the implant shoulder; MT^{h3}, tissue thickness 3 mm beneath the implant shoulder; MT^v vertical soft tissue thickness above the implant shoulder; N, number; SD, standard deviation.

Stable marginal hard tissue-level changes have been reported in several studies with implants placed following the primary augmentation. However, comparisons between studies might be hampered due to varying baseline time points and differences in implant systems used. In this context, a recent study reported marginal bone levels of implants placed following primary augmentation with changes of -0.2 mm in a short follow-up of 2 years (Mordenfeld et al., 2017). Baseline measurements were performed at delivery of the prosthetic reconstruction and the same implant system as in the present study was used. In line with these findings, another study

reported a loss of -0.1 mm to -0.2 mm after 10 years (Chappuis et al., 2017). Here, the baseline was performed 6 months following the insertion of the prosthetic work, and a different implant system was used. The respective changes in marginal hard tissue levels in the present study were slightly higher compared to the abovementioned studies. A review article has reported 5-year results on the implant system used in the present study, on implants placed in pristine bone (Laurell & Lundgren, 2011). Stable mean marginal bone levels were reported with an overall change of -0.25 mm. Again, the measurements in the present study were minimally higher.

There is a significant lack of studies reporting buccal bone level changes after primary augmentation. A clinical study investigated the buccal bone levels following the implant placement with a simultaneous GBR procedure. The marginal bone level change was amounted to be -0.32 mm on the buccal aspect during the first year after the implant placement (De Bruyckere et al., 2018). Second study was reported on a 15-year follow-up (Benic et al., 2017). The buccal bone level change amounted to 2.19 ± 1.29 mm for implants placed in pristine bone and 1.98 ± 0.98 mm for implants having undergone simultaneous GBR. In the present study, the buccal marginal hard tissue loss was minimal (-0.3 mm [BMP] and -0.4 mm [ABB]) and no difference was found between the two groups within the first 3 years. Interestingly, this hard tissue loss predominantly took place during the first year. It is important to bear in mind that in the present analysis, the obtained levels also describe anorganic bovine bone or mineralized structures of unclear histologic quality.

Three-dimensional radiographic imaging to assess marginal hard tissue levels around the implants is associated with shortcomings. Cone beam computer tomography and concomitant software do not allow precise imaging around dental implants and their suprastructure (Benic et al., 2013). An ex-vivo study demonstrated imprecise readings within a zone of about 0.45 mm in the immediate proximity of the implant (Vanderstuyft et al., 2019). In the case of thin bone plates of less than 0.45 mm, readings will not be fully reliable. In the present study, DBBM sites were more often eligible for evaluation. A potential reason might have been that the DBBM block (group BMP) as a material is more radiopaque and hence better visible in CBCTs. Consequently, more ABB sites could not be evaluated. Furthermore, the merging of dicom files obtained by computer tomographies in combination with STL files obtained from surface scans is less accurate as compared to the merging of STLs only (Flügge et al., 2017; Windisch et al., 2007). In order to keep the increased error as minimal as possible, the merging of several STL files has been performed based on the follow-up dicom file only, and the implant shoulder was used as a reference point. In addition, after adjusting the baseline STL file, the follow-up STL files have been adjusted to the baseline STL. Besides the lower accuracy in merging, this methodology also offers advantages. The present analysis was able to describe the change in thickness of the soft and of the hard tissues, not only the overall contour change.

Most of the soft tissue contour measurements revealed a significant decrease over time in both groups. The majority of these outcomes exhibited a loss of 0.3 mm over 3 years. Other studies have been analyzing contour changes with a similar methodology (Bienz et al., 2017; Sapata et al., 2018). However, these reports focused on different tissue augmentations. Interestingly, the changes at contralateral teeth revealed a certain amount of contour loss as well, amounting to –0.1 mm over 5 years (Sapata et al., 2018). When looking at the vertical soft tissue, the thickness was slightly higher in the BMP group, and the changes over time were similar in both groups. In other words, 5 sites (3 BMP, 2 ABB) out of 40 (12.5%) exhibited a recession of more than 1 mm. Overall, the tissue contour changes can be considered minimal over 3 years.

A significantly greater horizontal tissue thickness was found at the level of the implant shoulder in the BMP group. When looking at the groups individually, an interesting finding was made in the group ABB. The horizontal tissue thickness remained relatively stable in the group ABB, however, there was a reduction of horizontal bone thickness. The reduction was compensated by an increase in soft tissue thickness, resulting in a new ratio of soft and hard tissue but a stable overall contour. Similar findings with soft tissues partially compensating for missing hard tissue were reported earlier (Benic et al., 2012). A very small number of studies have assessed the buccal soft tissue contour. One study evaluated the changes over 3 years and reported a loss of 0.28 mm, for both, resorbable and non-resorbable membranes used for GBR (Basler et al., 2018). A second study reported larger changes within the first year following the GBR, amounting to 1.59 mm (De Bruyckere et al., 2018). In contrast to the present study, the baseline examination was 2 weeks after surgery. At this time point, postsurgical tissue dynamics may have prevented a recording of stable baseline measurements. In addition, the studies existing have looked at different indications and treatment regimens, time-points as well as different measurement techniques.

The main limitation of this study was the small sample size. Only 24 patients were included and this number was further reduced by missing clinical baseline data and of CBCT assessments. Moreover, the study is of an entirely explorative nature, in regards to the present data, but also in regards to the primary endpoint, which was the clinically evaluated ridge width at 4 months following the primary augmentation. Another important aspect is that the present report does not compare the growth factor vs. no growth factor or autogenous bone vs. DBBM. It does compare two treatment modalities, and autogenous bone blocks with additional DBBM coverage were considered the gold standard and served as a control.

Currently, regulatory restrictions and high production costs hamper the widespread availability of rhBMP-2 in dental medicine. The growth factor is available for more than two decades now (Schimandle et al., 1995), and the osteo-inductive potential is scientifically proven (Fujioka-Kobayashi et al., 2017). Nevertheless, the admission of rhB-MP-2 varies from country to country and is often limited to ridge preservation procedures and sinus grafting procedures. In contrast to this, the effect of adding a growth factor to current procedures might be more relevant in the more challenging dental indications. Currently, the growth factor is mainly distributed for spine surgery (Liu, et al., 2020) and it appears that there is a lack of commercial interest to make rhBMP-2 widespread available in the dental field.

5 | CONCLUSIONS

The present randomized-controlled clinical trial demonstrated excellent implant survival rates and stable marginal hard tissue levels in both augmentation groups 3 years after the crown insertion. In addition, the clinical stability of soft and hard tissues was demonstrated in both groups.

ACKNOWLEDGEMENTS

The authors express their gratitude to Ms Gisela Müller and Ms Erika Hafner for the management of the data. Open Access funding provided by Universitat Zurich.

CONFLICT OF INTEREST

Dres Hammerle, Jung and Thoma report further grants from the Osteology Foundation outside of the submitted work. Dres. Bienz, Hammerle, Jung, and Thoma report further research commitments with Geistlich Pharma AG and Dentsply Sirona outside of the submitted work.

AUTHOR CONTRIBUTIONS

Stefan Bienz: Data curation (equal); Investigation (equal); Project administration (equal); Validation (equal); Visualization (equal); Writing-original draft (equal); Writing-review & editing (equal). Michael Payer: Data curation (equal); Investigation (equal); Project administration (equal). Jenni Hjerppe: Data curation (equal); Investigation (equal); Validation (equal); Visualization (equal). Christoph H.F. Hämmerle: Conceptualization (equal); Funding acquisition (equal); Methodology (equal); Supervision (equal); Writing-review & editing (equal). Ronald Ernst Jung: Conceptualization (equal); Funding acquisition (equal); Methodology (equal); Supervision (equal); Writing-review & editing (equal). Daniel S Thoma: Conceptualization (equal); Data curation (equal); Funding acquisition (equal); Methodology (equal); Project administration (equal); Supervision (equal); Validation (equal); Writing-original draft (equal).

DATA AVAILABILITY STATEMENT

The data that support the findings of this study are available from the corresponding author upon reasonable request.

ORCID

Stefan P. Bienz https://orcid.org/0000-0002-5262-6756

Michael Payer https://orcid.org/0000-0003-4469-8335

Jenni Hjerppe https://orcid.org/0000-0002-7852-6948

Patrick R. Schmidlin https://orcid.org/0000-0002-1377-0325

Christoph H. F. Hämmerle https://orcid.

org/0000-0002-8280-7347

Ronald E. Jung https://orcid.org/0000-0003-2055-1320

Daniel S. Thoma https://orcid.org/0000-0002-1764-7447

REFERENCES

- Basler, T., Naenni, N., Schneider, D., Hämmerle, C. H. F., Jung, R. E., & Thoma, D. S. (2018). Randomized controlled clinical study assessing two membranes for guided bone regeneration of peri-implant bone defects: 3-year results. Clinical Oral Implants Research, 29(5), 499–507. https://doi.org/10.1111/clr.13147
- Benic, G. I., Bernasconi, M., Jung, R. E., & Hämmerle, C. H. (2017). Clinical and radiographic intra-subject comparison of implants placed with or without guided bone regeneration: 15-year results. *Journal of Clinical Periodontology*, 44(3), 315–325. https://doi.org/10.1111/jcpe.12665
- Benic, G. I., Mokti, M., Chen, C. J., Weber, H. P., Hämmerle, C. H., & Gallucci, G. O. (2012). Dimensions of buccal bone and mucosa at

- immediately placed implants after 7 years: A clinical and cone beam computed tomography study. *Clinical Oral Implants Research*, 23(5), 560–566. https://doi.org/10.1111/j.1600-0501.2011.02253.x
- Benic, G. I., Sancho-Puchades, M., Jung, R. E., Deyhle, H., & Hämmerle, C. H. (2013). In vitro assessment of artifacts induced by titanium dental implants in cone beam computed tomography. Clinical Oral Implants Research, 24(4), 378–383. https://doi.org/10.1111/clr.12048
- Bienz, S. P., Jung, R. E., Sapata, V. M., Hämmerle, C. H. F., Hüsler, J., & Thoma, D. S. (2017). Volumetric changes and peri-implant health at implant sites with or without soft tissue grafting in the esthetic zone, a retrospective case-control study with a 5-year follow-up. Clinical Oral Implants Research, 28(11), 1459-1465. https://doi.org/10.1111/clr.13013
- Briguglio, F., Falcomatà, D., Marconcini, S., Fiorillo, L., Briguglio, R., & Farronato, D. (2019). The use of titanium mesh in guided bone regeneration: A systematic review. *International Journal of Dentistry*, 2019, 9065423. https://doi.org/10.1155/2019/9065423
- Chappuis, V., Buser, R., Bragger, U., Bornstein, M. M., Salvi, G. E., & Buser, D. (2013). Long-term outcomes of dental implants with a titanium plasma-sprayed surface: A 20-year prospective case series study in partially edentulous patients. *Clinical Implant Dentistry and Related Research*, 15(6), 780–790. https://doi.org/10.1111/cid.12056.
- Chappuis, V., Cavusoglu, Y., Buser, D., & von Arx, T. (2017). Lateral ridge augmentation using autogenous block grafts and guided bone regeneration: A 10-year prospective case series study. *Clinical Implant Dentistry and Related Research*, 19(1), 85-96. https://doi.org/10.1111/cid.12438
- Dasmah, A., Thor, A., Ekestubbe, A., Sennerby, L., & Rasmusson, L. (2013). Marginal bone-level alterations at implants installed in block versus particulate onlay bone grafts mixed with platelet-rich plasma in atrophic maxilla. A prospective 5-year follow-up study of 15 patients. *Clinical Implant Dentistry and Related Research*, 15(1), 7–14. https://doi.org/10.1111/j.1708-8208.2011.00377.x
- De Bruyckere, T., Eeckhout, C., Eghbali, A., Younes, F., Vandekerckhove, P., Cleymaet, R., & Cosyn, J. (2018). A randomized controlled study comparing guided bone regeneration with connective tissue graft to re-establish convexity at the buccal aspect of single implants: A one-year CBCT analysis. *Journal of Clinical Periodontology*, 45(11), 1375–1387. https://doi.org/10.1111/jcpe.13006
- Flügge, T., Derksen, W., Te Poel, J., Hassan, B., Nelson, K., & Wismeijer, D. (2017). Registration of cone beam computed tomography data and intraoral surface scans A prerequisite for guided implant surgery with CAD/CAM drilling guides. Clinical Oral Implants Research, 28(9), 1113–1118. https://doi.org/10.1111/clr.12925
- Fujioka-Kobayashi, M., Sawada, K., Kobayashi, E., Schaller, B., Zhang, Y., & Miron, R. J. (2017). Osteogenic potential of rhBMP9 combined with a bovine-derived natural bone mineral scaffold compared to rhBMP2. Clinical Oral Implants Research, 28(4), 381–387. https://doi.org/10.1111/clr.12804
- Jemt, T. (2016). Single-implant survival: More than 30 years of clinical experience. The International Journal of Prosthodontics, 29(6), 551– 558. https://doi.org/10.11607/ijp.4892
- Jung, R. E., Windisch, S. I., Eggenschwiler, A. M., Thoma, D. S., Weber, F. E., & Hämmerle, C. H. (2009). A randomized-controlled clinical trial evaluating clinical and radiological outcomes after 3 and 5 years of dental implants placed in bone regenerated by means of GBR techniques with or without the addition of BMP-2. Clinical Oral Implants Research, 20(7), 660-666. https://doi.org/10.1111/j.1600-0501.2008.01648.x
- Laurell, L., & Lundgren, D. (2011). Marginal bone level changes at dental implants after 5 years in function: A meta-analysis. *Clinical Implant Dentistry and Related Research*, 13(1), 19–28. https://doi.org/10.1111/j.1708-8208.2009.00182.x

- Liu, S., Wang, Y., Liang, Z., Zhou, M., & Chen, C. (2020). Comparative clinical effectiveness and safety of bone morphogenetic protein versus autologous iliac crest bone graft in lumbar fusion. *Spine*, 45(12), E729–E741. https://doi.org/10.1097/BRS.000000000003372
- Maiorana, C., Beretta, M., Salina, S., & Santoro, F. (2005). Reduction of autogenous bone graft resorption by means of bio-oss coverage: A prospective study. *International Journal of Periodontics & Restorative Dentistry*, 25(1), 19–25.
- Meijndert, C. M., Raghoebar, G. M., Meijndert, L., Stellingsma, K., Vissink, A., & Meijer, H. J. (2017). Single implants in the aesthetic region preceded by local ridge augmentation; a 10-year randomized controlled trial. Clinical Oral Implants Research, 28(4), 388–395. https:// doi.org/10.1111/clr.12811
- Meloni, S. M., Jovanovic, S. A., Urban, I., Baldoni, E., Pisano, M., & Tallarico, M. (2019). Horizontal ridge augmentation using GBR with a native collagen membrane and 1:1 ratio of particulate xenograft and autologous bone: A 3-year after final loading prospective clinical study. Clinical Implant Dentistry and Related Research, 21(4), 669–677. https://doi.org/10.1111/cid.12808
- Mordenfeld, A., Aludden, H., & Starch-Jensen, T. (2017). Lateral ridge augmentation with two different ratios of deproteinized bovine bone and autogenous bone: A 2-year follow-up of a randomized and controlled trial. *Clinical Implant Dentistry and Related Research*, 19(5), 884–894. https://doi.org/10.1111/cid.12512
- Naenni, N., Lim, H. C., Papageorgiou, S. N., & Hämmerle, C. H. F. (2019). Efficacy of lateral bone augmentation prior to implant placement: A systematic review and meta-analysis. *Journal of Clinical Periodontology*, 46(Suppl 21), 287–306. https://doi.org/10.1111/jcpe.13052
- Nevins, M., & Mellonig, J. T. (1994). The advantages of localized ridge augmentation prior to implant placement: A staged event. *International Journal of Periodontics & Restorative Dentistry*, 14(2), 96–111.
- Nkenke, E., & Neukam, F. W. (2014). Autogenous bone harvesting and grafting in advanced jaw resorption: morbidity, resorption and implant survival. *European Journal of Oral Implantology*, 7(Suppl 2), S203–S217.
- Raghoebar, G. M., Meijndert, L., Kalk, W. W., & Vissink, A. (2007). Morbidity of mandibular bone harvesting: A comparative study. International Journal of Oral and Maxillofacial Implants, 22(3), 359–365.
- Sanz-Sánchez, I., Ortiz-Vigón, A., Sanz-Martín, I., Figuero, E., & Sanz, M. (2015). Effectiveness of lateral bone augmentation on the alveolar crest dimension: A systematic review and meta-analysis. *Journal of Dental Research*, 94(9 Suppl), 128S-142S. https://doi.org/10.1177/0022034515594780
- Sapata, V. M., Sanz-Martín, I., Hämmerle, C. H. F., Cesar Neto, J. B., Jung, R. E., & Thoma, D. S. (2018). Profilometric changes of peri-implant tissues over 5 years: A randomized controlled trial comparing a one- and two-piece implant system. Clinical Oral Implants Research, 29(8), 864–872. https://doi.org/10.1111/clr.13308
- Schimandle, J. H., Boden, S. D., & Hutton, W. C. (1995). Experimental spinal fusion with recombinant human bone morphogenetic protein-2. *Spine*, 20(12), 1326–1337. https://doi.org/10.1097/00007632-199520120-00002
- Simion, M., Nevins, M., Rasperini, G., & Tironi, F. (2018). A 13- to 32-year retrospective study of bone stability for machined dental implants. The International Journal of Periodontics & Restorative Dentistry, 38(4), 489–493. https://doi.org/10.11607/prd.3694

- Stern, A., & Barzani, G. (2015). Autogenous bone harvest for implant reconstruction. *Dental Clinics of North America*, 59(2), 409–420. https://doi.org/10.1016/j.cden.2014.10.011
- Thoma, D. S., Maggetti, I., Waller, T., Hämmerle, C. H. F., & Jung, R. E. (2019). Clinical and patient-reported outcomes of implants placed in autogenous bone grafts and implants placed in native bone: A case-control study with a follow-up of 5–16 years. *Clinical Oral Implants Research*, 30(3), 242–251, https://doi.org/10.1111/clr.13410
- Thoma, D. S., Payer, M., Jakse, N., Bienz, S. P., Hüsler, J., Schmidlin, P. R., Jung, U. W., Hämmerle, C. H. F., & Jung, R. E. (2018). Randomized, controlled clinical two-centre study using xenogeneic block grafts loaded with recombinant human bone morphogenetic protein-2 or autogenous bone blocks for lateral ridge augmentation. *Journal of Clinical Periodontology*, 45(2), 265–276. https://doi.org/10.1111/jcpe.12841
- Urban, I. A., Nagursky, H., & Lozada, J. L. (2011). Horizontal ridge augmentation with a resorbable membrane and particulated autogenous bone with or without anorganic bovine bone-derived mineral: a prospective case series in 22 patients. *International Journal of Oral and Maxillofacial Implants*, 26(2), 404–414.
- Vanderstuyft, T., Tarce, M., Sanaan, B., Jacobs, R., de Faria Vasconcelos, K., & Quirynen, M. (2019). Inaccuracy of buccal bone thickness estimation on cone-beam CT due to implant blooming: An ex-vivo study. *Journal of Clinical Periodontology*, 46(11), 1134–1143. https://doi.org/10.1111/jcpe.13183
- Wessing, B., Urban, I., Montero, E., Zechner, W., Hof, M., Alández Chamorro, J., Alández Martin, N., Polizzi, G., Meloni, S., & Sanz, M. (2017). A multicenter randomized controlled clinical trial using a new resorbable non-cross-linked collagen membrane for guided bone regeneration at dehisced single implant sites: Interim results of a bone augmentation procedure. *Clinical Oral Implants Research*, 28(11), e218–e226. https://doi.org/10.1111/clr.12995
- Windisch, S. I., Jung, R. E., Sailer, I., Studer, S. P., Ender, A., & Hämmerle, C. H. (2007). A new optical method to evaluate three-dimensional volume changes of alveolar contours: A methodological in vitro study. Clinical Oral Implants Research, 18(5), 545–551. https://doi.org/10.1111/j.1600-0501.2007.01382.x

SUPPORTING INFORMATION

Additional supporting information may be found in the online version of the article at the publisher's website.

How to cite this article: Bienz, S. P., Payer, M., Hjerppe, J., Hüsler, J., Jakse, N., Schmidlin, P. R., Hämmerle, C. H. F., Jung, R. E., & Thoma, D. S. (2021). Primary bone augmentation leads to equally stable marginal tissue conditions comparing the use of xenograft blocks infused with BMP-2 and autogenous bone blocks: A 3D analysis after 3 years. *Clinical Oral Implants Research*, 32, 1433–1443. https://doi.org/10.1111/clr.13843