미용 안면 필러 주사 시술 후 발생한 망막하출혈을 동반한 다발성 망막동맥폐쇄의 증례 보고

Multifocal Retinal and Ciliary Artery Occlusion with Submacular Hemorrhage Following Cosmetic Facial Filler Injection

이철희, 이한상, 이승민, 김 민

Chul Hee Lee, Hansang Lee, Seung Min Lee, Min Kim

연세대학교 의과대학 강남세브란스병원 안과학교실

Department of Ophthalmology, Gangnam Severance Hospital, Yonsei University College of Medicine, Seoul, Korea

Purpose: Retinal artery occlusion and ciliary artery occlusion (CAO) may occur as complications after cosmetic filler injections. However, submacular and subhyaloid hemorrhage have not been reported after cosmetic filler injection. Herein, we report the first case of subretinal hemorrhage after iatrogenic multifocal retinal and CAO following facial filler injection.

Case summary: A 44-year-old woman with no relevant medical history presented with a sudden upper visual field defect of the right eye immediately after receiving hyaluronic acid cosmetic facial filler injection in the glabellar region. The patient was diagnosed with multiple branch retinal and posterior CAO of the right eye. On the fourth day of follow-up, submacular and subhyaloid hemorrhage was observed. Intravitreal injection of 1.25 mg bevacizumab and 0.2 mL pure C_3F_8 (octafluoropropane) gas was performed. At the 2-month follow-up, subretinal and subhyaloid hemorrhage at the macula had resolved. Without further treatment, the retina was stable with no further recurrence through the 1-year follow-up.

Conclusions: Submacular and subhyaloid hemorrhage following branch retinal and posterior CAO immediately after cosmetic facial filler injection is a rare, but serious complication. Although the pathogenic mechanism for subretinal hemorrhage remains unclear, bevacizumab injection combined with 0.2 mL pure C_3F_8 gas injection may be a possible treatment option when faced with such complications.

Keywords: Cosmetic filler injection; Retinal artery occlusion; Subhyaloid hemorrhage; Submacular hemorrhage; Subretinal hemorrhage

Introduction

Among complications related to cosmetic facial fillers, ophthalmologists are confronted with retinal artery occlusions (RAOs) or ciliary artery occlusions (CAOs) due to accidental injection of filler material into arteries distributed in the facial area [1]. Especially, in areas lacking collaterals, accidental injection of fillers into vessels may cause retrograde flow

Received: 2021. 8. 13.

Revised: 2021. 11. 11.

Accepted: 2021. 11. 13.

Address reprint requests to Min Kim, MD, PhD

Department of Ophthalmology, Gangnam Severance Hospital, Yonsei University College of Medicine, #211 Eonjuro, Gangnam-gu, Seoul 06273, Korea
Tel: 82-2-2019-3440 Fax: 82-2-3463-1049

E-mail: minkim76@yonsei.ac.kr

and occlude the ophthalmic artery and its branches, causing artery occlusions [2]. These ischemic complications normally result in decreased visual acuity and visual field constriction due to inner retinal layer atrophy. However, herein, we report a first case of iatrogenic RAO and CAO complicated by submacular and subhyaloid hemorrhage. The study was approved by the Institutional Review Board at Gangnam Severance Hospital (IRB approval number: 3-2021-0716).

Case Report

A 44-year-old woman with no previous medical history presented with a sudden upper visual field defect followed by progressive narrowing of the visual field of the right eye immediately after receiving cosmetic facial filler injection of hyaluronic acid at the glabellar area. Her initial best corrected visual acuity (BCVA) was 20/50 in the right eye and 20/20 in the left eye as measured using a Snellen chart. The right eye was mid-dilated and exhibited sluggish pupil reflex with grade 2 relative afferent pupillary defect. Fundus

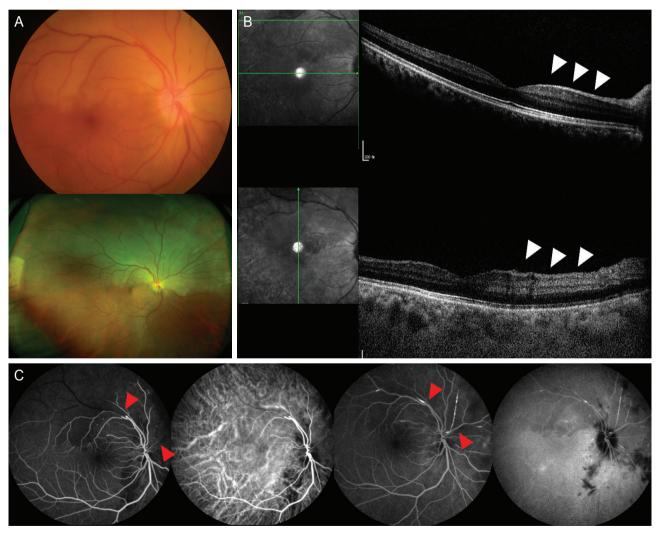

Figure 1. (A) Fundus photography demonstrated disc swelling with blurred margins and whitish ischemic changes superior and nasal to the macula with multiple segmental box-carring retinal artery occlusions superior and nasal to the optic disc. (B) Optical coherence tomography revealed diffuse thickening of the inner retinal layers superior and nasal to the macula (white arrowheads). (C) Fluorescein angiography revealed segmental blockage of the superotemporal branch retinal artery (red arrowheads) and nasal retinal arteries (red arrowheads). Indocyanine green angiography showed hypoperfusion of the choriocapillaris watershed zone.

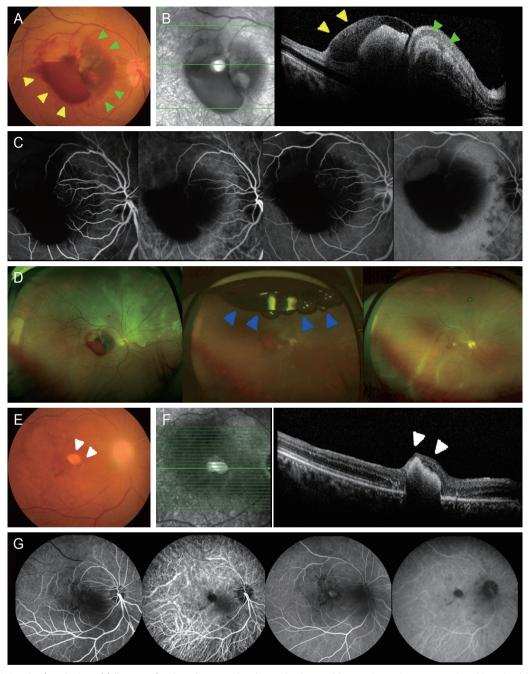

Figure 2. (A) On the fourth day of follow-up, fundus photography showed subretinal hemorrhage (green arrowheads) and subhyaloid hemorrhage (yellow arrowheads) at the macula. (B) Optical coherence tomography (OCT) revealed hyperreflective material in the subretinal space (green arrowheads), which is indicative of subretinal hemorrhage, and hemorrhagic rupture into the subhyaloid space (yellow arrowheads). (C) Fluorescein angiography (FA) and indocyanine green angiography (ICGA) showed blocked fluorescence due to hemorrhage with no sign of retinal macroaneurysm or choroidal new vessels. (D) The patient received an intravitreal injection of 1.25 mg bevacizumab and a 0.2 mL pure C_3F_8 (octafluoropropane) gas injection. Left: initial fundus photography showed subretinal hemorrhage and subhyaloid hemorrhage. Center: 2 weeks after the procedure, displacement of submacular hemorrhage was noted. A C_3F_8 gas bubble was noted (blue arrowheads). Right: 1 month after the procedure, near complete regression of the subretinal hemorrhage and subhyaloid hemorrhage was observed. (E) Two months after the procedure, fundus photography showed no residual hemorrhage, but a yellowish dehemoglobinized scar change was present at the macula (white arrowheads). (F) OCT showed submacular scarring (white arrowheads). (G) FA/ICGA showed persistent delayed perfusion at the superotemporal branch retinal artery with no sign of retinal macroaneurysms, choroidal neovascularization, or new vessels. Perfusion of the watershed zone of the choriocapillaris was improved on ICGA.

examination showed disc swelling with blurred margins, whitish ischemic changes superior and nasal to the macula with multiple segmental box-carring RAOs superior and nasal to the optic disc (Fig. 1A). Optical coherence tomography (OCT) revealed thickening of inner retinal layers at ischemic areas (Fig. 1B). Early fluorescein angiography (FA) revealed segmental blockage of superotemporal and nasal branch retinal arteries. In late FA there were intermittent hyperfluorescence at the arterioles proximal to the segmental blockage sites, suggestive of dve pooling due to vascular stasis (Fig. 1C). Indocyanine green angiography (ICGA) showed choroidal hypoperfusion at the watershed zone of choriocapillaris. There were no signs of pre-existing macroaneurysm, choroidal neovascularization, new vessel or choroidal rupture at the onset of RAO. With the diagnosis of multiple RAO and posterior CAO, the patient received antiglaucoma eye drops and was advised on ocular massage to prevent further complications.

On the fourth day of follow-up, the patient's visual acuity dropped to hand motion. Fundus examination and OCT revealed extensive subretinal and subhyaloid hemorrhage (Fig. 2A, B). Due to the blocked fluorescence on FA/ICGA, the etiology for submacular and subhyaloid hemorrhage was unclear. Delay of vascular filling at superotemporal branch retinal artery and prominence of choriocapillaris watershed zone were observed (Fig. 2C). Since submacular hemorrhage is detrimental to visual outcome, a prompt management was required before understanding the cause of the hemorrhage. Since the most common etiology of submacular hemorrhage is choroidal neovascularization, the patient received an intravitreal injection of 1.25 mg bevacizumab followed by a 0.2 mL pure C₃F₈ (octafluoropropane) gas injection (100%) for pneumatic displacement [3,4]. After the procedure, subretinal hemorrhage gradually regressed (Fig. 2D). On the second month of follow-up, fundus examination and OCT showed dehemoglobinized blood at fovea (Fig. 2E, F). FA/ ICGA indicated persistent delayed perfusion at the superotemporal branch retinal artery and improved perfusion of the watershed zone (Fig. 2G). There was no definite vascular lesion that could explain the cause of extensive subretinal and subhyaloid hemorrhage on post injection FA/ICGA. Without further treatment, the retina was stable and showed no sign of recurrence with BCVA of 20/100 at 1 year follow-up.

Discussion

This is the first reported case of submacular hemorrhage and subhyaloid hemorrhage following multiple iatrogenic artery occlusions induced by accidental intravascular filler injection. An accidental breakage of supraorbital artery or supratrochlear artery during glabella injection may have been the initial insult. Small particles of the injected filler may have migrated to cause multifocal occlusions. The pathogenic mechanism of submacular hemorrhage remains unknown. The most common etiologies are choroidal neovascularization, retinal macroaneurysm, and trauma [5]. In our case, there were no ocular signs related to these etiologies. However, as evidenced by persistent perfusion delay of branch retinal artery and hypoperfusion of the watershed zone, submacular hemorrhage may have been due to remnant filler material within retinal and choroidal circulation after causing acute occlusion. Persistent blockage may cause a disturbance in normal laminar flow, leading to sudden turbulent flow and vascular rupture at the choriocapillaris, where autoregulation is poor [6-8].

Although submacular hemorrhage after multiple artery occlusions following cosmetic facial filler injection is a rare complication, patients and clinicians should be aware, especially when posterior ciliary arteries are involved. Bevacizumab injection combined with 12% C₃F₈ gas injection may be a possible treatment option when faced with such complications.

Conflicts of Interest

The authors have no potential conflicts of interest to disclose.

References

- Park KH, Kim YK, Woo SJ, et al. latrogenic occlusion of the ophthalmic artery after cosmetic facial filler injections: a national survey by the Korean Retina Society. JAMA Ophthalmol 2014;132:714-23.
- DeLorenzi C. Complications of injectable fillers, part 2: vascular complications. Aesthet Surg J 2014;34:584-600.
- 3. Nourinia R, Bonyadi MH, Ahmadieh H. Intravitreal expansile gas and bevacizumab injection for submacular hemorrhage due to neovascular age-related macular degeneration. J Ophthalmic

JOURNAL OF RETINA

- Vis Res 2010;5:168-74.
- 4. Kitagawa Y, Shimada H, Mori R, et al. Intravitreal tissue plasminogen activator, ranibizumab, and gas injection for submacular hemorrhage in polypoidal choroidal vasculopathy. Ophthalmology 2016;123:1278-86.
- 5. Hochman MA, Seery CM, Zarbin MA. Pathophysiology and management of subretinal hemorrhage. Surv Ophthalmol 1997;42:195-213.
- 6. Bill A, Sperber GO. Control of retinal and choroidal blood flow. Eye (Lond) 1990;4:319-25.
- 7. Chiu JJ, Chien S. Effects of disturbed flow on vascular endothelium: pathophysiological basis and clinical perspectives. Physiol Rev 2011;91:327-87.
- 8. Yu DY, Yu PK, Cringle SJ, et al. Functional and morphological characteristics of the retinal and choroidal vasculature. Prog Retin Eye Res 2014;40:53-93.

58