

Kirschner

Herbert

. . . .

=Abstract=

Comparison between Kirschner's wire and Herbert's screw fixation in Scaphoid nonunion

Eung-Shick Kang, M.D., Ho-Jung Kang, M.D., Jeong-Min Lee, M.D.

Sang-Jin Shin, M.D., Soo-Bong Hahn, M.D.

Department of Orthopaedic Surgery Yonsei University, College of Medicine

We reviewed the 30 cases of patients who underwent open reduction and internal fixation (O/R & I/F) with Kirschner's wire or Herbert screw with autogenous bone graft, compared and reported the results of treatment.

In 30 cases, O/R & I/F with Kirschner's wire combined with cancellous bone graft was done for 14 cases, and O/R & I/F with Herbert screw combined with bone graft for 16 case. We reviewed the duration of union, complication and the results of treatment by the Maudsley criteria.

Among 30 cases, all cases were male and average duration 34 months.

In union time, Kirschner's wire fixation group had 25.3 weeks. In distal Herbert screw insertion group with cancellous bone graft, union was achieved at 18.5 week, in block bone graft group, 21.1week. It took 22 weeks for proximal insertion group.

Among 14 cases with Kirschner's wire fixation 10 had an excellent or good result, while among 16 cases with Herbert's screw fixation 14 had such results according to Maudsley & Chen protocols.

:

we concluded that Herbert screw fixation was the better method in treatment of scaphoid nonunion. This method had a shorter duration for union and better results compared with Kirschner's wire fixation. In addition, cancellous bone grafting had a shorter duration for bony union than block bone grafting.

Key words : Scaphoid fracture, Nonunion, Open reduction and internal fixation

29, 30, 19), 가 가, 3, 4, 12, 13, 18, 22), 가, 5, 21), Herbert, 16 K-, 14, Herbert, 가, 가, 가, (cancellous bone), 5, 10, 19), (bone block), 3, Herbert, Fisher¹⁰⁾가, 1994 1, 1998 12, 가, (snuff box), 30, Kirchner, Herbert, Maudsley, Chen, 가¹⁵⁾, 가 (Table 1).

Table 1. Method of assessment in treatment result(by Maudsley)

| Result | Clinical | | | Economic | Radiologic | |
|-----------|------------|------------|-------------------------|---------------------------|------------|------------|
| | Pain | Tenderness | Stiffness | | Union | Appearance |
| Excellent | - | - | - | normal work | + | normal |
| Good | mild | - | mild | slight limitation of work | + | fair |
| Fair | discomfort | + | restrict in full motion | some work avoided outline | - | good |
| Poor | + | + | limitation | change to lighter | - | poor |

| | | | | | | | | | | | | | | |
|----|------|---------|----------------|----------------------|----------|----------------|-----------|----------|--|---|--|--|--|--|
| | | 가 | | (scapholunate angle) | | - | | (intras- | | | | | | |
| 29 | 가 | Herbert | caphoid angle) | , | . | | | | | | | | | |
| 26 | , K- | 28.4 | 20 | K | 46.5 | | | | | | | | | |
| 가 | 가 | 18 | 32.5 | , Herbert | | | | | | | | | | |
| 가 | , | | 48.7 | 29.5 | - | K | | | | | | | | |
| 가 | 15 | 가 | | 64.4 | 47.5 | | | | | | | | | |
| 3 | , | 3 | | , Herbert | 69.5 | 48.2 | | | | | | | | |
| | | | | Herbert | | | | | | | | | | |
| | | , 1 | | | 9 | 가 | | | | | | | | |
| | | 가 9 | , 2 | 18.5 | 가 | , (bone block) | | | | | | | | |
| | | | | 5 | 가 | 21.1 | , Herbert | | | | | | | |
| | | | | | | 2 | | | | | | | | |
| | | | | 22 | . K- | | | | | | | | | |
| | | Herbert | 4 | , K- | 14 | 1 | 12 | | | | | | | |
| | | 1 | , | Herbert | | | | | | | | | | |
| 9 | 6 | , | | | 13 | 25.3 | | | | | | | | |
| 3 | 26 | 2 | 10 | | | | | | | | | | | |
| | | Herbert | 8 | 가 | 2 | | | | | | | | | |
| | | | | , K- | Herbert | , | | | | | | | | |
| | | 8 | 20 | 가 | Maudsley | Chen | | | | 가 | | | | |
| | | | | | | Herbert | | | | | | | | |

Table 2. Results in treatment according to fixation method

| Fixation method | | Herbert screw | Kirschner's wire |
|--------------------------|--------------------|---------------|------------------|
| Location | Proximal 1/3 | 4 | 1 |
| | Mid | 9 | 8 |
| | Distal 1/3 | 3 | 5 |
| Grafted bone | Cancellous | 11 | 14 |
| | Bone block | 5 | 0 |
| Approach | Dorsal | 2 | 0 |
| | Volar | 14 | 14 |
| Duration of union (week) | Cancellous | 18.5 | 27.3 |
| | Bone block | 21.1 | - |
| Immobilization (week) | | 6 - 8 | 8 - 20 |
| Complication | nonunion | 0 | 1 |
| | malunion | 1 | 0 |
| | pin-site infection | 0 | 4 |
| | Technical failure | 1 | 0 |

16 14
 , K-
 14 10
 , 1
 K 1
 4 K
 , Herbert
 - 72
 1 , 가
 가 1 (Table 2).

2 K
 , 27
 60 , 10
 가 (Fig. 1. A-C).

2. 2
 26 3
 가

Herbert
 . 8

1. 1
 41 1
 (Fig. 2. A-C).

3 ,



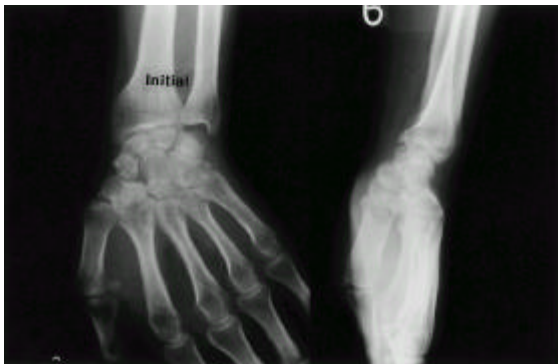

A



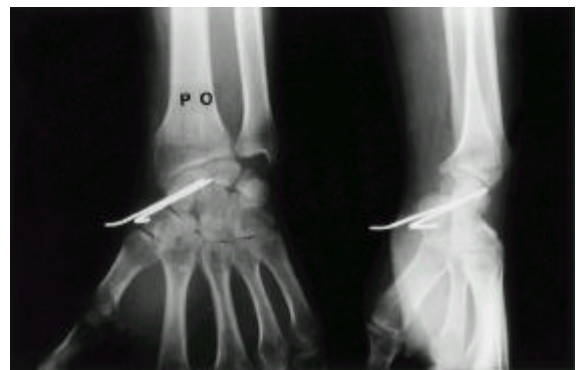

B



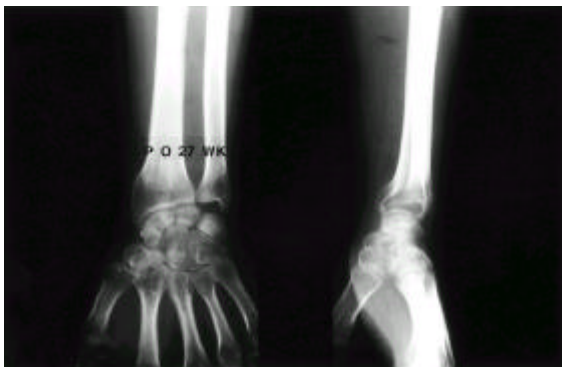

C

Fig. 1. A. Preoperative roentgenography showing scaphoid nonunion. B. Immediate postoperative X-ray showing fixation of scaphoid by 2 K-wires. C. Postoperative 27 weeks X-ray showing a bony union.

11) , 가 , 가 , K 가 , Titanium 가 , Cooney 가 5) Russe , 86%, Matti 91%, (dorsal peg graft)¹⁷⁾ 50% Herbert 8 , K 20 95% Herbert 2, 7) , Herbert , Herbert 14 , Herbert 9 18.5 , (bone block) 5 21.1 , 가 가 Herbert Herbert¹⁰⁾ , 2 , 22 97% K 가 가 , 가 , 10) K 1994 1 1998 12 K Herbert 14 16 1. K 14 13 92.9% , Herbert 16 가 2. 가 10) Herbert 3

3. 가 Maudsley 가 ,
 Herbert 16 9 , 5
 , 2 , K
 14 4 , 6 ,
 3 1
 , Herbert
 가
 K
 , Herbert K

- 1) **Adams JD and Leonard RD** : Fracture of the carpal scaphoid. A new method of treatment with report of one case. *New England J Med*, 198 : 401-404, 1928.
- 2) **Andrews J, Miller G, and Haddad R** : Treatment of scaphoid nonunion by volar inlay distal radius bone graft. *J Hand Surg*, 10-B : 214-216, 1985.
- 3) **Botte MJ and Gelberman RH** : Modified technique for Herbert screw insertion in fractures of the scaphoid. *J Hand Surg*, 12A : 149-150, 1987.
- 4) **Chung IS et al.** : Treatment of scaphoid nonunion by autogenous iliac graft with Herbert screw fixation. *J of Korean Orthop. Surgery*, 29(3) : 896-903, 1994.
- 5) **Cooney WP, Dobyns JH and Linscheid RL** : Nonunion of the Scaphoid ; Analysis of the result from bone grafting. *J Hand Surg*, 5 : 343-354, 1980.
- 6) **Dias JJ et al.** : Suspected scaphoid fracture. *J Bone Joint Surg*, 72B : 98-101, 1990.
- 7) **Dooley BJ** : Inlay bone grafting for nonunion of the scaphoid by anterior approach. *J Bone Joint Surg*, 50-B : 102-109, 1968.
- 8) **Fisk GR** : Nonunion of the carpal scaphoid treated by wedge grafting. *J Bone Joint Surg*, 66B : 277, 1984.
- 9) **Gelberman RH Wolock BS and Siegel DB** : Fractures and nonunion of carpal scaphoid. *J Bone Joint Surg*, 71A : 1560-1565, 1989.
- 10) **Herbert TJ, Fisher WE** : Management of the fractured scaphoid using a new bone screw. *J Bone Joint Surg*, 66B : 114-123, 1984.
- 11) **Kawai H, Yamamoto K** : Pronator quadratus pedicled bone graft for the old scaphoid fracture. *J Bone Joint Surg*, 70B : 829-831, 1988.
- 12) **Kim ID et al.** : Delayed and Nonunion of the carpal scaphoid fracture treated with Herbert screw. *J of Korean Orthop. Surgery*, 21(5) : 746-752, 1986.
- 13) **Leslie JJ and Dickson RA** : The fractured carpal scaphoid. Natural history and factors influencing outcome. *J Bone Joint Surg*, 63B : 225-230, 1981.
- 14) **Matti H** : Technik und resulte, meiner pseudoarthrosen-operation. *Z Chir.* 63 : 1442-1453, 1936. 1975.
- 15) **Mausley RH and Chen SC** : Screw fixation in the management of the fractured carpal scaphoid. *J Bone Joint Surg*, 54B : 432-441, 1972.
- 16) **McDonald G and Petrie D** : Ununited fracture of the scaphoid. *Clin Orthop*, 108 : 110-114
- 17) **Murray G** : End result of bone grafting for nonunion of the carpal navicular. *J Bone Joint Surg*, 28 : 749-756, 1946.
- 18) **Rockwood CA and Green DP** : Fractures 3rd Ed. 638-647, philadelphia JB. Lippincott Co., 1991.
- 19) **Russe O** : Fracture of the carpal navicular. Diagnosis, nonoperative and operative treatment. *J Bone Joint Surg*, 42A : 759-768, 1960.

20) **Stark HH et al.** : Treatment of united fractures of the scaphoid by iliac bone grafts and Kirschner wire fixation. *J Bone Joint Surg*, 70A : 982-991,1988.

21) **Talesnik J and Kelly PJ** : The extraosseous

and intraosseous blood supply of the scaphoid bone. *J Bone Joint Surg*, 48A : 1125-1137, 1966.

22) **Yoo MC et al.** : Fractures of the carpal scaphoid. *J of Korean Orthop. Surgery*, 18(5) : 999-1004, 1983.
