

**BLOOD RESEARCH** 

# Clinical characteristics and treatment outcomes of isolated myeloid sarcoma without bone marrow involvement: a single-institution experience

Jung Yeon Lee<sup>1</sup>, Haerim Chung<sup>2</sup>, Hyunsoo Cho<sup>3</sup>, Ji Eun Jang<sup>2</sup>, Yundeok Kim<sup>2</sup>, Soo-Jeong Kim<sup>2</sup>, Jin Seok Kim<sup>2</sup>, Shin Young Hyun<sup>1</sup>, Yoo Hong Min<sup>2</sup>, June-Won Cheong<sup>2</sup>

Department of Internal Medicine, <sup>1</sup>Yonsei University Wonju College of Medicine, Wonju, <sup>2</sup>Yonsei University College of Medicine, Seoul, <sup>3</sup>Graduate School of Medical Science and Engineering, Korea Advanced Institute of Science and Technology, Daejeon, Korea

p-ISSN 2287-979X / e-ISSN 2288-0011 https://doi.org/10.5045/br.2017.52.3.184 Blood Res 2017;52:184-92.

Received on April 12, 2017 Revised on May 20, 2017 Accepted on June 17, 2017

#### Background

Isolated myeloid sarcoma (MS) is a rare extramedullary tumor mass composed of malignant myeloid precursor cells without any evidence of leukemia in the peripheral blood and bone marrow. We describe the clinical characteristics and outcomes of patients diagnosed with isolated MS at our institution.

**Methods** 

# We retrospectively reviewed 9 of 497 acute myeloid leukemia (AML) patients (1.8%) with isolated MS. Isolated MS patients were divided into 2 groups according to the first-line treatment strategy: systemic treatment only (S) or local treatment with or without systemic treatment (LS).

#### Results

The most common site of MS occurrence was the head and neck area (N=4, 44.4%), followed by the anterior mediastinum (N=2, 22.2%) and the gastrointestinal tract (N=2, 22.2%). The tumors of 4 patients (44.4%) eventually evolved to AML, in a median time of 13.4 months (range, 2.4–20.1 mo). The number of patients achieving complete remission after first-line treatment was higher in the LS group (N=5, 83.3%) than in the S group (N=1, 33.3%) (P=0.226). All patients in the LS group survived, but those in the S group died (P=0.012).

#### Conclusion

Accurate and rapid diagnosis using various modalities and the early initiation of intensive combined treatment may be the optimal strategies to reduce the risk of isolated MS subsequently evolving to AML. To fully understand the characteristics of isolated MS, a larger number of patients from a multinational study is necessary.

E-mail: jwcheong70@yuhs.ac

June-Won Cheong, M.D., Ph.D.

Correspondence to

Korea

© 2017 Korean Society of Hematology

Department of Internal Medicine, Yonsei University College of Medicine, 50-1

Yonsei-ro, Seodaemun-gu, Seoul 03722,

Key Words Acute myeloid leukemia, Myeloid sarcoma, Treatment

#### INTRODUCTION

Myeloid sarcoma (MS), also known as granulocytic sarcoma or chloroma, is an extramedullary tumor mass composed of malignant myeloid precursor cells. MS is a rare type of myeloid neoplasm reported in 2.5–9.1% of patients with acute myeloid leukemia (AML). MS generally presents as the first manifestation of AML at the time of diagnosis or at the time of relapse or progression of AML [1]. Less commonly, myeloproliferative neoplasms or myelodysplastic syndrome can transform into MS. Isolated MS is a unique presentation characterized as "non-leukemic MS," and is defined as the presence of a myeloblastic tumor or infiltration into a single or in multiple extramedullary organs without any evidence of leukemia in peripheral blood (PB) or bone marrow (BM). The period between initial diagnosis of isolated MS and development of AML varies from 0.5 to 24 months (median 3–9 mo) [2].

Although modern histological techniques have improved,

This is an Open Access article distributed under the terms of the Creative Commons Attribution Non-Commercial License (http://creativecommons.org/licenses/by-nc/4.0) which permits unrestricted non-commercial use, distribution, and reproduction in any medium, provided the original work is properly cited.

difficulty in diagnosing MS has been frequently reported, and 46–75% of MS cases are initially misdiagnosed, most commonly as a malignant lymphoma or even as non-hematopoietic tumors. Because of the limitation of diagnosis by conventional light microscopy, the exact incidence of MS has not yet been determined [3]. Therefore, immunohistochemical analysis is important for lineage definition and differential diagnosis.

Isolated MS can occur at any age of population from pediatric to elderly patients. The most commonly involved sites are the gastrointestinal (GI) tract, skin, bone, soft tissue, and lymph nodes (LNs) [4, 5]. Its clinical presentation can vary depending on the site of involvement. Although various treatment modalities, including systemic chemotherapy, radiotherapy, surgery, or even allogeneic hematopoietic stem cell transplantation (HSCT), have been employed in treating isolated MS, prospective studies to suggest a proper treatment strategy have not been conducted owing to the rarity of the disease. Additionally, the lack of information regarding associated genetic abnormalities deters both clinical management and investigations into molecular mechanisms underlying isolated MS [6]; hence, therapeutic decisions have traditionally relied on retrospective studies, case reports, and small case series [7]. In this study, we described the clinical characteristics and treatment outcomes of 9 patients with isolated MS diagnosed at our institution.

#### MATERIALS AND METHODS

#### **Patients**

A total of 497 patients were diagnosed with AML at Severance Hospital, Yonsei University, from March 1994 to November 2015. Nine of 497 patients (1.8%) with isolated MS who met the following 3 criteria were enrolled: pathologically confirmed extramedullary MS, fewer than 5% BM blasts, and no history of AML. All patients' electronic medical records were reviewed to investigate the clinical and pathological presentations, including age, gender, past history, physical examination, laboratory studies, treatment, and outcomes. MS was diagnosed by conducting immunohistochemical analysis of fixed, paraffin-embedded tissue sections. Immunohistochemical analysis was performed by applying antibodies against myeloperoxidase (MPO), lysozyme, leukocyte common antigen (LCA), terminal-deoxy-nucleotidyltransferase (TdT), CD3, CD4, CD30, CD43, CD56, CD68, CD79a, CD99, and B-cell lymphoma-2 (BCL-2). Cells were considered positive for each marker if the marker was expressed by at least 20% of the neoplastic cells. Following the histologic confirmation of MS, BM biopsy and aspirate with karyotype and gene rearrangement analysis were performed to rule out other hematologic malignancies. Gene rearrangement analyses for RUNX1-RUNX1T1, CBFB-MYH11, and BCR/ABL were conducted using polymerase chain reaction (PCR). Fluorescence in situ hybridization (FISH) and other molecular studies were not routinely performed at the time of histologic diagnosis of MS. Flow cytometric analysis on BM cells was performed at the time of diagnosis of AML.

Complete remission (CR) for MS was defined as complete disappearance of all detectable clinical and radiographic evidence of disease and disappearance of all disease-related symptoms. Partial remission (PR) was defined as a reduction

Table 1. The clinical and laboratory characteristics of the patientswith isolated MS.

Characteristics	All patients (N=9)
Age	
Years, median (range)	38 (24-69)
Gender, N (%)	
Male/female	5 (55.6%)/4 (44.4%)
Primary involved site, N (%)	
Head & neck	4 (44.4%)
Anterior mediastinum	2 (22.2%)
Gastrointestinal tract	2 (22.2%)
Bone	1 (11.1%)
Primary involved site, N (%)	
Head & neck/others	4 (44.4%)/5 (55.6%)
Number of lesions, N (%)	
Solitary/multiple	4 (44.4%)/5 (55.6%)
White blood cells, $\times 10^{9}/L$ , median (range)	7.89 (5.15-13.85)
Hemoglobin, g/L, median (range)	13.4 (9.3-15.5)
Platelet, $\times 10^{9}$ /L, median (range)	273.0 (202-438)
LDH level, N (%)	
WNR/ANR	4 (44.4%)/5 (55.6%)
Cytogenetics, N (%)	
Normal/abnormal/unknown	6 (66.7%)/0 (0%)/
	3 (33.3%)
The first-line treatment, N (%)	
Surgery only	1 (11.1%)
Surgery followed by chemotherapy	2 (22.2%)
Surgery followed by radiotherapy	1 (11.1%)
Chemotherapy only	3 (33.3%)
Concurrent chemoradiotherapy	1 (11.1%)
Radiotherapy followed by chemotherapy	1 (11.1%)
The first-line treatment, N (%)	
Local treatment/systemic treatment	2 (22.2%)/7 (77.8%)
Chemotherapy regimen (N=7), N (%)	
AID 7.3/MACOP-B	6 (85.7%)/1 (14.3%)
Radiotherapy dose, gray, median (range)	31.5 (30.0-70.0)
Response to first-line treatment, N (%)	
CR/PR/NR	6 (66.7%)/
	2 (22.2%)/1 (11.1%)
Evolve to AML, N (%)	
No/yes	5 (55.6%)/4 (44.4%)
Survival, N (%)	
Alive/death	6 (66.7%)/3 (33.3%)
Cause of death, infection, N (%)	3 (33.3%)
CR duration, mo, median (range)	3.6 (0.2–13.3)
PFS, mo, median (range)	13.4 (2.4–20.1)
OS, mo, median (range)	19.1 (2.1-86.1)

Abbreviations: ANR, above normal range; CR, complete remission; LDH, lactate dehydrogenase; NR, no response; OS, overall survival; PFS, progression-free survival; PR, partial remission; WNR, within normal range. equal or more than 50% of the sum of the products of the greatest diameters of bidimensionally measurable lesions. Overall survival (OS) was measured from diagnosis to death or the last follow-up. Progression-free survival (PFS) was measured from diagnosis until progression to AML.

#### **Imaging analysis**

All imaging was performed at the radiology department in our institution. Computed tomography (CT) was performed in 8 patients, magnetic resonance imaging (MRI) in 2 patients, and <sup>18</sup>fluorine-labeled glucose positron emission tomography (PET) scanning in 2 of the 9 patients. Three patients underwent imaging with multiple modalities. CT scans were obtained in the axial plane by using a helical CT scanner with 2.5-mm-thick sections after the intravenous administration of iodinated contrast material. MRI was performed with a 1.5-T magnet (Signa Advantage; GE Healthcare, Milwaukee, WI, USA).

#### Statistical analysis

Statistical analysis was performed using SPSS version 20.0 (IBM Corp., Armonk, NY, USA). Categorical variables between the 2 groups were compared using the 2-sided Fisher exact test, and continuous variables using the Mann-Whitney U test. A *P*-value < 0.05 was defined as statistically significant for all analyses.

# RESULTS

The important clinical and laboratory characteristics of all patients at the time of their isolated MS diagnosis are shown in Table 1. The median age was 38 years (range, 24-69 yr); 5 patients (55.6%) were men and 4 (44.4%) women. The primary involved sites of isolated MS could be classified into 4 groups as follows: head and neck (N=4, 44.4%), anterior mediastinum (N=2, 22.2%), gastrointestinal (GI) tract (N=2, 22.2%), and bone (N=1, 11.1%). Cytogenetic analysis of BM cells, which were routinely performed at the time of MS diagnosis, revealed a normal karyotype (NK) in all evaluable patients.

The presenting symptoms, such as chest pain, abdominal pain, gingival swelling and pain, proptosis, painful mass, back pain, weakness in both legs, and progressive nasal obstruction, were mainly related to the primary involved site of disease. Immunohistochemical staining of myeloid origin cells showed variable expression of MPO, lysozyme, LCA, CD43, CD56, CD68, CD79a, CD99, and BCL-2. The immunophenotyping of BM cells revealed myeloid antigen-associated profiles of AML (Table 2).

On both CT and MRI, most of the MS lesions (N=7, 77.8%) were shown as discrete solid masses with variable enhancement. Primary gingival involvement was found in one case

Case	Gender/ Symptom at Age diagnosis Primary involved site		Chromo- some	Gene	IHC markers on MS biopsies	AML immunophenotypic markers by flow cytometry on BM cells	
1	M/24	Chest wall pain	Anterior mediastinum	NA	NA	MPO, Lysozyme	
2	F/38	Abdominal pain	Jejunum, parametrium, LN	NA	NA	MPO, CD68	
3	F/56	Gingival swelling and pain	Gingiva	NA	NA	MPO, LCA	CD13 (+), CD33 (+), CD45 (+), Anti-MPO (+), TdT (-)
4	M/24	Right eye proptosis	Right orbit, LN	NK	NA	MPO, CD43, CD79a	CD19 (+), CD13 (+), CD33 (+), CD45 (+), CD79a (+), Anti-MPO (+), TdT (±)
5	M/29	Chest discomfort	Anterior mediastinum, LN, diaphragm, pleura, pericardium	NK	Negative	MPO, LCA, CD99	CD7 (+), CD13 (+), CD33 (+), CD34 (-), CD45 (+), CD56 (+), HLA-DR (-), Anti-MPO (+), TdT (-)
6	F/69	Epigastric pain	Jejunum	NK	NA	MPO, LCA, CD56, CD68	
7	F/60	Left jaw painful mass	Left submandibular gland, LN	NK	Negative	MPO, LCA, Bcl-2	CD13 (+), CD33 (+), CD45 (+), CD117 (+), HLA-DR (-), Anti-MPO (+), TdT (-)
8	M/34	Back pain, bilateral leg weakness	L2 vertebral body	NK	NA	MPO, LCA	
9	M/48	Nasal obstruction	Nasal cavity, nasopharynx, oropharynx, right tonsil	NK	NA	MPO, LCA, CD56	

Abbreviations: Bcl-2, B-cell lymphoma 2; BM, bone marrow; CD, cluster of differentiation; IHC, immunohistochemistry; LCA, leukocyte common antigen; LN, lymph node; MPO, myeloperoxidase; NA, not available; NK, normal karyotype; TdT, terminal deoxynucleotidyl transferase.

in which lytic destruction of alveolar bone was also noted on CT (Fig. 1). Isolated MS in the nasal cavity and naso-oropharynx tended to cause diffuse thickening rather than discrete masses on CT. The nasal cavity and naso-oropharyngeal lesions were iso-dense to muscle on CT (Fig. 1). On <sup>18</sup>fluorine-labeled glucose PET-CT scans, strong focal uptake was observed in the nasal cavity and naso-oropharynx (Fig. 1). On MRI, both orbital and spinal lesions were documented as well-defined or ill-defined soft tissue masses (Fig. 2, 3). Compared to adjacent muscle, the orbital lesions seen on pre-contrast CT scans were not attenuated by iodinated contrast material. Compared with the periorbital muscle, the lesion also showed an iso-intense signal on T1-weighted imaging and mild hyper-intense signals on the T2-weighted imaging (Fig. 2). A spinal MS in the epidural and paravertebral area was iso-intense and hyper-intense to muscle

on T1- and T2-weighted MRI, respectively (Fig. 3).

Various first-line treatments to induce remission, such as medical, surgical, radiological, or combined treatment, were administered to patients upon diagnosis of isolated MS. Two patients (22.2%) were treated with local treatment alone, such as surgery and/or radiotherapy, and 7 (77.8%) with systemic treatment. After the first-line treatment, 6 patients (66.7%) achieved a CR, 2 (22.2%) achieved a PR, and 1 (11.1%) failed to respond. The median time from diagnosis to the first CR was 3.6 months (range, 0.2–13.3 mo). The tumors of 4 patients (44.4%) eventually evolved to AML after a median time of 13.4 months (range, 2.4–20.1 mo) from MS diagnosis (Table 3). Two patients who received local treatment alone have maintained their CR status without recurrence of MS (Table 3).

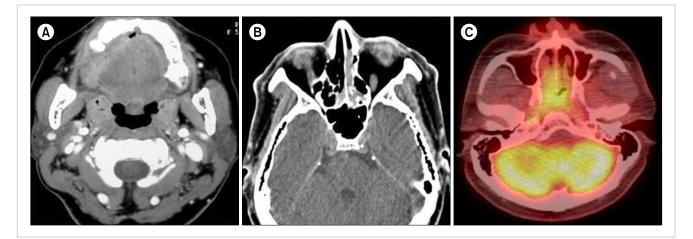

Fig. 1. Computed tomography (CT) findings of 56-year-old woman with primary gingival involvement (A) and 48-year-old man with nasal cavity and naso-oropharynx involvement by myeloid sarcoma (B, C). (A) Contrast-enhanced axial CT scan of the neck shows lytic destruction of the right side alveolar bone. (B) Contrast-enhanced axial CT scan of the neck shows diffuse thickening of the nasal cavity. (C) <sup>18</sup>Fluorine-labeled glucose axial PET scan shows strong focal uptake by the same lesions seen on the CT scan.

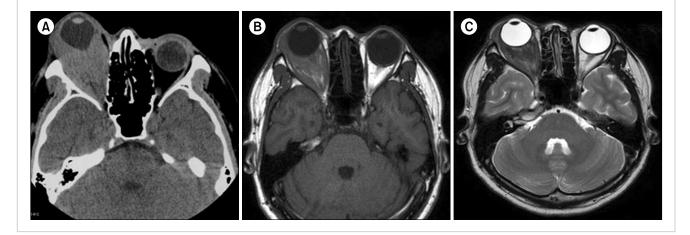

Fig. 2. Computed tomography (CT) and magnetic resonance imaging (MRI) findings of a 24-year-old man with involvement of the right orbit by myeloid sarcoma who reported right eye proptosis. (A) Contrast-enhanced axial CT scan of the orbit shows a homogeneously enhancing soft tissue mass in the intra-conal and extra-conal spaces of the right orbit. (B) T1-weighted axial MRI scan of the orbit shows a right orbit mass iso-intense to the periorbital muscle. (C) T2-weighted axial MRI scan of the orbit shows a right orbit muscle.

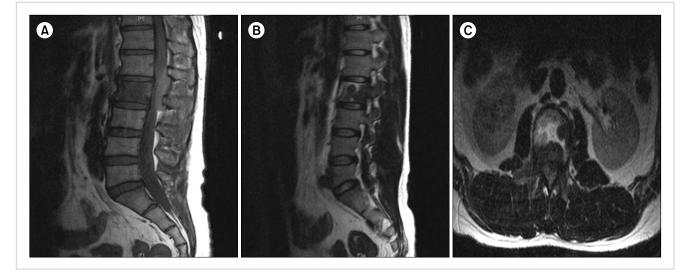

**Fig. 3.** Magnetic resonance imaging (MRI) findings of a 34-year-old man with involvement of the second lumbar vertebral body by myeloid sarcoma who reported back pain and bilateral leg weakness. **(A)** Sagittal T1-weighted MRI scan of the spine shows an epidural and paravertebral mass iso-intense to muscle at the second lumbar vertebra level. **(B)** Sagittal T2-weighted MRI scan of the spine shows an epidural and paravertebral mass iso-intense or mildly hyper-intense to muscle at the second lumbar vertebra level. **(C)** Axial T2-weighted MRI scan of the spine shows a heterogeneously enhancing epidural mass with enhancement similar to or greater than that of normal muscle.

Case	Gender/ Age	First- line treatment	Response to first-line treatment	Second- line treatment	Response to second- line treatment	Interim follow- up status		Response to third-line treatment		to fourth-	Evolve to AML	Sunvival	Overall survival duration (mo)	Progression -free duration (mo)	Cause of death	Cause of death
1	M/24	СТх	NR	RTx for MS	CR	Relapse of MS	CTx for MS	NR	-	-	No	Death	8.9	-	Infection	Acute appendiciti: & septic shock
2		Op & CTx & Allo- HSCT	CR	-	-	-	-	-	-	-	No	Alive	24.1	-	-	-
3	F/56	CTx	CR	CTx for AML	CR	First relapse of AML	CTx for AML	CR	Second relapse of AML	NR	Yes	Death	27.4	20.1	Infection	Pneumonia & septic shock
4	M/24	CCRTx	PR	CTx for AML	CR	-	-	-	-	-	Yes	Alive	11.5	11.5	-	-
5	M/29	CTx	PR	RTx for MS	PR	Progress to AML	CTx for AML	NR	CTx for AML	NR	Yes	Death	2.4	2.4	Infection	Pneumonia & septic shock
6	F/69	Ор	CR	-	-	-	-	-	-	-	No	Alive	2.1	-	-	-
7	F/60	Op & CTx	CR	-	-	Transfer to other hospital	-	-	-	-	Yes	Alive	19.1	15.4	-	-
8	M/34	Op & RTx	CR	-	-	-	-	-	-	-	No	Alive	86.1	-	-	-
9	M/48	RTx & CTx	CR	-	-	-	-	-	-	-	No	Alive	6.3	-	-	-

Abbreviations: Allo-HSCT, allogeneic hematopoietic stem cell transplantation; AML, acute myeloid leukemia; CCRTx, concurrent chemoradiotherapy; CR, complete remission; CTx, chemotherapy; MS, myeloid sarcoma; NR, no response; Op, operation; PR, partial remission; RTx, radiotherapy.

The patients with isolated MS were divided into 2 groups according to the first-line treatment strategy: patients with tumors who received systemic treatment only (S group, N=3) those who received local treatment with or without systemic treatment (LS group, N=6). In the LS group, the median age tended to be greater than that in the S group (43 vs.

29 yr, P=0.214). The male to female ratio was similar between the 2 groups. The number of patients belonging to the head and neck group of the primary involved site was higher in the LS group (N=3, 50%) than in the S group (N=1, 33.3%), although this difference was not significant (P=0.381). There was also no statistical difference in the number of lesions between the 2 groups (P=0.595). After first-line treatment, the number of patients who achieved a CR was higher in the LS group (N=5, 83.3%) than in the S group (N=1, 33.3%) (P=0.226). The number of patients who evolved to AML was higher in the S group (N=2, 66.7%) than in the LS group (N=2, 33.3%) (P=0.524). On follow-up, all patients in the LS group survived, but those in the S group died (P=0.012) (Table 4). Because of the small number of patients in our study, meaningful results could not be obtained on multivariate analysis.

The patients were followed up for 2.1 to 86.1 months, with a median follow-up duration of 21.5 months. The median survival time for all patients was 19.1 months (range, 2.1–86.1 mo) when calculated from the diagnosis of isolated MS, and 3.6 months (range, 0.3–74.4 mo) from the diagnosis of AML (Table 1). The median OS time was longer in the LS group (21.5 mo) than in the S group (8.9 mo). Furthermore, the median PFS time was longer in the LS group (13.4 mo) than in the S group (2.6 mo). Three patients (33.3%) died of infections; however, for these patients, treatment-related mortality was not involved (Table 3).

## DISCUSSION

In this study, we have described the overall clinical characteristics of patients with isolated MS treated in our hospital. MS is a rare myeloid neoplasm that is composed of immature cells of the myeloid series and occurs in very different clinical settings. In particular, isolated MS is likely underdiagnosed, and thus, an accurate prevalence rate is difficult to determine. It has been estimated to affect 2 out of 1,000,000 adults and 0.7 out of 1,000,000 children [8]. The age-adjusted incidence rate of isolated MS is 0.9% with a median age of 59 years [9]. The cases described in this study, which displayed MS alone without evidence of AML, account for 1.8% of all AML patients diagnosed in our hospital from 1994 to 2015. Isolated MS has been reported to occur most often in men at the median age of 56 years (range, 1 mo -89 yr) [10]. The male gender predominance (55.6%) of our study population is similar, but our median age of 38 years (range, 24-69 yr) is lower than that of previous studies.

A review of previous studies revealed the high misdiagnosis rate of isolated MS. According to Neiman *et al.* [11], an

Characteristics	Systemic treatment only (N=3)	Local treatment±systemic treatment (N=6)		
Age, median (range), yr	29 (24–56)	43 (24–69)	0.214	
Gender, N (%)				
Male/female	2 (66.7%)/1 (33.3%)	3 (50%)/3 (50%)	0.595	
White blood cells, $\times 10^9$ /L, median (range)	5.99 (5.48-10.38)	8.44 (5.15-13.85)	0.548	
Hemoglobin, g/L, median (range)	12.8 (12.4-14.8)	13.7 (9.3-15.5)	0.381	
Platelet, ×10 <sup>9</sup> /L, median (range)	284 (273-430)	248 (202-438)	0.190	
LDH level, N (%)				
WNR/ANR	1 (33.3%)/2 (66.7%)	3 (50%)/3 (50%)	0.595	
Primary involved site, N (%)			0.381	
Head & neck	1 (33.3%)	3 (50%)		
Anterior mediastinum	2 (66.7%)	0 (0%)		
Gastrointestinal tract	0 (0%)	2 (33.3%)		
Bone	0 (0%)	1 (16.7%)		
Number of lesions, N (%)				
Solitary/multiple	2 (66.7%)/1 (33.3%)	2 (33.3%)/4 (66.7%)	0.595	
Cytogenetics, N (%)				
Normal/not available	1 (33.3%)/2 (66.7%)	5 (83.3%)/1 (16.7%)		
Chemotherapy regimen (N=7), N (%)				
AID 7.3/MACOP-B	2 (66.7%)/1 (33.3%)	4 (100%)/0 (0%)		
Radiotherapy dose, gray, median (range)	_	31.5 (30-70)		
Response to first-line treatment, N (%)				
CR/non-CR	1 (33.3%)/2 (66.7%)	5 (83.3%)/1 (16.7%)	0.226	
Evolve to AML, N (%)				
No/yes	1 (33.3%)/2 (66.7%)	4 (66.7%)/2 (33.3%)	0.524	
Survival, N (%)				
Alive/death	0 (0%)/3 (100%)	6 (100%)/0 (0%)	0.012	
Cause of death, infection, N (%)	3 (100%)	=		
Diagnosis to CR duration, mo, median (range)	5.3 (3.4-7.3)	3.6 (0.2-13.3)		
PFS, mo, median (range)	2.6 (2.4-20.1)	13.4 (11.4–15.4)		
OS, mo, median (range)	8.9 (6.1-44.1)	21.5 (2.1-86.1)		

Abbreviations: ANR, above normal range; CR, complete remission; LDH, lactate dehydrogenase; OS, overall survival; PFS, progression-free survival; WNR, within normal range.

accurate initial diagnosis was made in only 27 (44%) of 61 patients. Of the remaining 34 patients, 31 were initially misdiagnosed with malignant lymphoma, 1 with malignant histiocytosis, 1 with synovial sarcoma, and another with Ewing's tumor. Because isolated MS frequently exhibits features mimicking a lymphomatous cell proliferation without definite morphologic evidence of granulocytic differentiation, diagnostic differentiation from malignant lymphoma is very difficult [8, 11]. Because of these limitations of morphological diagnosis, immunohistochemical analysis is necessary during pathological assessment of specimens to differentiate MS from lymphomas or non-hematopoietic tumors. It is also important to determine whether naphthol AS-D chloroacetate esterase staining is negative to show the immature nature of the tumor cells [12].

In this study, immunohistochemical staining for myeloid markers, such as MPO, lysozymes, LCA, and CD68, was performed. Cell surface markers including CD4, CD30, CD34, TdT, and glycophorin A are also useful for diagnosis of MS [1]. Among the various markers, MPO, lysozyme, and CD68 are the most sensitive and essential markers for myeloid differentiation [13]. In our patients, 1 case was initially diagnosed as extranodal NK/T-cell lymphoma, but the final diagnosis was corrected to MS through the addition of immunohistochemical analyses. Therefore, the use of multiple diagnostic modalities, including histochemical and immunoperoxidase stains, conventional and FISH cytogenetics, and flow cytometry, can support the accurate diagnosis of isolated MS.

In general, prior to the confirmative pathologic diagnosis through biopsy, various imaging modalities such as CT, MRI, or PET should be performed for the differential diagnosis, and imaging modalities have to be used to evaluate the extent of the disease after diagnosis of isolated MS. Imaging studies for extramedullary masses may be helpful to differentiate MS, lymphoma, metastasis, extramedullary hematopoiesis, and neurogenic tumors. The characteristic imaging findings of extramedullary masses at various sites and diffuse abnormal BM signal intensity help in the diagnosis of MS in association with leukemia. In previous studies, MS in soft tissues were reported to yield iso-dense or hyper-dense signals relative to brain or muscle on unenhanced CT, hypo-intense or iso-intense signals on T1-weighted MRI, and heterogeneously iso-intense or hyper-intense signals on T2-weighted MRI, and were also known to homogeneously enhance after injection of contrast medium [14-17].

In our study, the imaging characteristics on CT and MRI for MS lesions were fairly consistant. Spinal epidural MS and orbital MS were largely iso-intense on T1-weighted MRI and mildly hyper-intense to muscle on T2-weighted MRI. Other soft tissue MS masses, such as anterior mediastinum, small bowel, and submandibular gland, were largely iso-dense to muscle on CT. Because of its excellent soft tissue contrast, MRI is especially useful for the diagnosis of MS. Additionally, given the poor prognosis, an early and exact diagnosis of MS with MRI evaluation will facilitate appropriate treatment and disease control, preferably before the development of systemic leukemia. Therefore, MS should be considered in the differential diagnosis of new, mildly T2-hyper-intense, homogeneously enhancing soft tissue masses, especially in patients with a history of hematologic disease. However, the clinical usefulness of PET or PET-CT scans in diagnosing or differentially diagnosing MS has to be further validated.

MS can occur in any organ or tissue in the body, and the most common sites reported were bone, LN, and skin [18]. The head and neck area, anterior mediastinum, and small intestine, especially the jejunum, were more frequently involved in our patients, as compared with previous reports. Our study showed that the head and neck area tended to correlate with the evolution to AML more so than other sites (75% vs. 25%), but the number of involved lesions in isolated MS was not significantly related to the eventual evolution to AML. These data suggest that the initially involved site, rather than the number of lesions, might be more important when considering the treatment strategy, and isolated MS occurring in the head and neck area especially must be followed more carefully.

Cytogenetic evaluation is important to classify the disease and to predict the outcome of myeloid neoplasms, especially AML. Similar to AML, cases of MS may harbor chromosomal abnormalities with prognostic significance [19]. Previous studies showed that about half of patients (55%) showed various cytogenetic abnormalities, such as monosomy 7, trisomy 8, trisomy 4, mixed lineage leukemia (MLL) rearrangement, inv(16), monosomy 16, 16q-, 5q-, 20q-, and trisomy 11 [10], with the rest having a normal karyotype. However, Pileri et al. [3] found a normal karyotype in 13 cases (46.4%) and Kaygusuz et al. [4] reported no cytogenetic abnormalities in 6 cases (54.5%). Breccia et al. [8] also reported that most patients (83.3%) showed a normal karyotype and only 2 patients in their study (16.7%) revealed chromosomal abnormalities such as 47, XX, +13 and del(20). In our study, 6 patients (66.7%) who underwent BM cytogenetic evaluation at the time of diagnosis of MS had a normal karyotype, but a normal karyotype in these patients did not appear to be correlated with a favorable outcome. Three patients (33.3%) could not have their karyotype evaluated owing to the failure of metaphasic cell cultivation. Performing cytogenetic examination for MS can be difficult if there is no BM involvement, possibly because of the relatively lower percentage of blasts in the BM. Despite the discrepancies between our data and those from previous literature, isolated MS should always be considered for the possibility of evolving into AML [8]. To validate the clinical significance of cytogenetic abnormalities in the pathogenesis or prognosis of MS, further studies with a larger number of patients are necessary.

Because it is similar to the plasmacytoma in plasma cell disorder, MS has been generally thought of as an antecedent disease entity able to evolve into AML; thus, treatment strategies have been mainly focused on inducing a CR to prevent evolution to AML. In fact, if isolated MS is left untreated, it commonly evolves into AML within 1 year [20]. Unfortunately, the optimal treatment for isolated MS has not yet been clearly defined, in part because of the varied clinical presentations. Previous studies have suggested that the use of AML-like intensive chemotherapy in patients with isolated MS has similar results to those with AML. Neiman et al. [11] reported that 26 (81%) of 32 patients who underwent surgical resection or local radiotherapy progressed to AML within 11 months. On the contrary, 25 (58%) of 42 patients administered chemotherapy remained in the non-leukemic stage for more than 11 months, and 8 (19%) did so for more than 2 years. Byrd et al. [21] reported similar results (mean, 10.5 mo) in patients not receiving chemotherapy. Meis et al. [22] also reported that 4 (25%) of 16 patients who received chemotherapy did not develop AML during a follow-up period of 3.5-16 years after diagnosis of MS. Interestingly, in our study, 2 patients (22.2%) who had undergone only local treatment, such as surgery and/or local radiotherapy, did not evolve to AML (Table 3). The CR durations of these patients were 1.8 months and 83.9 months, respectively. These patients were characterized by solitary lesion involvement in the jejunum and L2 vertebral body at the time of diagnosis of isolated MS, unlike other patients in the LS group (Table 4). In contrast, tumors in 4 patients (44.4%) who received systemic chemotherapy treatment had evolved to AML within a median time of 13.4 months. Local treatment, such as surgery or radiotherapy, might play an important role in controlling primary disease and relieving symptoms without significant toxicity and additional risk of evolution into AML [23, 24].

Although the role of radiotherapy is less clear, it can be considered as one of the treatment options in isolated MS [18]. Wong et al. [25] and Vassiliou et al. [26] reported similar cases of chemotherapy-resistant, isolated mediastinal MS who achieved a CR following additional radiotherapy. In our study, 1 patient with no response to chemotherapy alone and who underwent radiotherapy had no evidence of disease at follow-up. Tsimberidou et al. [7] reported a review of 20 cases of non-leukemic MS from the MD Anderson Cancer Center in which combination treatment with chemotherapy and radiotherapy resulted in better survival than chemotherapy alone. Although there were a limited number of patients in our study, our results suggest that combined systemic and local treatment for selected patients with isolated MS might be a better treatment strategy to achieve a CR, and to possibly cure the disease, as compared with chemotherapy alone.

More aggressive modalities such as allogeneic HSCT are alternative strategies for isolated MS. In previous studies, the mean disease-free survival time of 12 patients who received allogeneic or autologous HSCT was reported to be 27.3 months (12–48 mo) [27-29]. Our patient underwent allogeneic HSCT from a human leukocyte antigen (HLA)matched sibling donor, in addition to surgery and intensive chemotherapy, and remains disease-free after 18 months. Because the role of HSCT has been rarely evaluated in MS and its efficacy is still unclear, additional case studies are necessary to evaluate the significance of HSCT [2, 27].

In conclusion, isolated MS is a rare and unique entity

of myeloid neoplasm and there have been no large prospective randomized studies to determine optimal treatment or prognosis. Survival of patients with MS exceeds that of patients with AML, but remains poor. Therefore, we suggest that initially correct and rapid diagnosis using a multiple modalities approach and early initiation of intensive combined treatment may be the optimal strategy to reduce the risk of isolated MS subsequently evolving into AML. To fully understand the characteristics of isolated MS, a larger number of patients in a multinational study are necessary to identify novel and selected treatments.

### Authors' Disclosures of Potential Conflicts of Interest

No potential conflicts of interest relevant to this article were reported.

#### REFERENCES

- Campidelli C, Agostinelli C, Stitson R, Pileri SA. Myeloid sarcoma: extramedullary manifestation of myeloid disorders. Am J Clin Pathol 2009;132:426-37.
- 2. Kitagawa Y, Sameshima Y, Shiozaki H, et al. Isolated granulocytic sarcoma of the small intestine successfully treated with chemotherapy and bone marrow transplantation. Int J Hematol 2008;87:410-3.
- Pileri SA, Ascani S, Cox MC, et al. Myeloid sarcoma: clinicopathologic, phenotypic and cytogenetic analysis of 92 adult patients. Leukemia 2007;21:340-50.
- Kaygusuz G, Kankaya D, Ekinci C, Topçuoğlu P, Kuzu I. Myeloid sarcomas: a clinicopathologic study of 20 cases. Turk J Haematol 2015;32:35-42.
- 5. Yilmaz AF, Saydam G, Sahin F, Baran Y. Granulocytic sarcoma: a systematic review. Am J Blood Res 2013;3:265-70.
- Mirza MK, Sukhanova M, Stölzel F, et al. Genomic aberrations in myeloid sarcoma without blood or bone marrow involvement: characterization of formalin-fixed paraffin-embedded samples by chromosomal microarrays. Leuk Res 2014;38:1091-6.
- Tsimberidou AM, Kantarjian HM, Estey E, et al. Outcome in patients with nonleukemic granulocytic sarcoma treated with chemotherapy with or without radiotherapy. Leukemia 2003;17: 1100-3.
- Breccia M, Mandelli F, Petti MC, et al. Clinico-pathological characteristics of myeloid sarcoma at diagnosis and during follow-up: report of 12 cases from a single institution. Leuk Res 2004;28:1165-9.
- Dores GM, Devesa SS, Curtis RE, Linet MS, Morton LM. Acute leukemia incidence and patient survival among children and adults in the United States, 2001-2007. Blood 2012;119:34-43.
- Swerdlow SH, Campo E, Harris NL, et al, eds. WHO classification of tumours of haematopoietic and lymphoid tissues. 4th ed. Lyon, France: IARC Press, 2008.
- Neiman RS, Barcos M, Berard C, et al. Granulocytic sarcoma: a clinicopathologic study of 61 biopsied cases. Cancer 1981;48: 1426-37.

- van Veen S, Kluin PM, de Keizer RJ, Kluin-Nelemans HC. Granulocytic sarcoma (chloroma). Presentation of an unusual case. Am J Clin Pathol 1991;95:567-71.
- Alexiev BA, Wang W, Ning Y, et al. Myeloid sarcomas: a histologic, immunohistochemical, and cytogenetic study. Diagn Pathol 2007;2:42.
- Shinagare AB, Krajewski KM, Hornick JL, et al. MRI for evaluation of myeloid sarcoma in adults: a single-institution 10-year experience. AJR Am J Roentgenol 2012;199:1193-8.
- Noh BW, Park SW, Chun JE, Kim JH, Kim HJ, Lim MK. Granulocytic sarcoma in the head and neck: CT and MR imaging findings. Clin Exp Otorhinolaryngol 2009;2:66-71.
- Seok JH, Park J, Kim SK, Choi JE, Kim CC. Granulocytic sarcoma of the spine: MRI and clinical review. AJR Am J Roentgenol 2010;194:485-9.
- Ooi GC, Chim CS, Khong PL, et al. Radiologic manifestations of granulocytic sarcoma in adult leukemia. AJR Am J Roentgenol 2001;176:1427-31.
- Eshghabadi M, Shojania AM, Carr I. Isolated granulocytic sarcoma: report of a case and review of the literature. J Clin Oncol 1986;4:912-7.
- Movassaghian M, Brunner AM, Blonquist TM, et al. Presentation and outcomes among patients with isolated myeloid sarcoma: a Surveillance, Epidemiology, and End Results database analysis. Leuk Lymphoma 2015;56:1698-703.
- Yamauchi K, Yasuda M. Comparison in treatments of nonleukemic granulocytic sarcoma: report of two cases and a review of 72 cases in the literature. Cancer 2002;94:1739-46.

- Byrd JC, Edenfield WJ, Shields DJ, Dawson NA. Extramedullary myeloid cell tumors in acute nonlymphocytic leukemia: a clinical review. J Clin Oncol 1995;13:1800-16.
- Meis JM, Butler JJ, Osborne BM, Manning JT. Granulocytic sarcoma in nonleukemic patients. Cancer 1986;58:2697-709.
- 23. Antic D, Elezovic I, Milic N, et al. Is there a "gold" standard treatment for patients with isolated myeloid sarcoma? Biomed Pharmacother 2013;67:72-7.
- Bakst R, Wolden S, Yahalom J. Radiation therapy for chloroma (granulocytic sarcoma). Int J Radiat Oncol Biol Phys 2012;82: 1816-22.
- Wong WS, Loong F, Ooi GC, Tse TC, Chim CS. Primary granulocytic sarcoma of the mediastinum. Leuk Lymphoma 2004; 45:1931-3.
- Vassiliou V, Christopoulos C, Kardamakis D, et al. Isolated granulocytic sarcoma involving the mediastinum and bilateral cervical lymph nodes. Eur J Haematol 2007;78:548.
- 27. Chevallier P, Labopin M, Cornelissen J, et al. Allogeneic hematopoietic stem cell transplantation for isolated and leukemic myeloid sarcoma in adults: a report from the Acute Leukemia Working Party of the European group for Blood and Marrow Transplantation. Haematologica 2011;96:1391-4.
- Tan D, Wong GC, Koh LP, et al. Successful treatment of primary granulocytic sarcoma by non-myeloablative stem cell transplant. Leuk Lymphoma 2006;47:159-62.
- Bakst RL, Tallman MS, Douer D, Yahalom J. How I treat extramedullary acute myeloid leukemia. Blood 2011;118:3785-93.