



## Characteristics of Carotid Artery Structure and Mechanical Function and Their Relationships with Aortopathy in Patients with Bicuspid Aortic Valves

Mihyun Kim, Chi Young Shim \*, Seong-Chan You, In-Jeong Cho, Geu-Ru Hong, Jong-Won Ha and Namsik Chung

Division of Cardiology, Severance Cardiovascular Hospital, Yonsei University College of Medicine, Seoul, South Korea

#### **OPEN ACCESS**

#### Edited by:

Alessandro Della Corte, Monaldi Hospital, Italy

#### Reviewed by:

Soo Youn Lee, Sejong General Hospital, South Korea Vincenzo Lionetti, Sant'Anna School of Advanced Studies, Italy Samantha K. Atkins, University of Notre Dame, United States

\*Correspondence:

Chi Young Shim cysprs@yuhs.ac

#### Specialty section:

This article was submitted to Vascular Physiology, a section of the journal Frontiers in Physiology

Received: 31 March 2017 Accepted: 11 August 2017 Published: 28 August 2017

#### Citation:

Kim M, Shim CY, You S-C, Cho I-J, Hong G-R, Ha J-W and Chung N (2017) Characteristics of Carotid Artery Structure and Mechanical Function and Their Relationships with Aortopathy in Patients with Bicuspid Aortic Valves. Front. Physiol. 8:622. doi: 10.3389/fphys.2017.00622 Patients with a bicuspid aortic valve (BAV) often have proximal aortic dilatation and systemic vascular dysfunction. We hypothesized that BAV patients would have different carotid artery structural and functional characteristics compared to tricuspid aortic valve (TAV) patients. In 28 patients with surgically confirmed BAV and 27 patients with TAV, intima media thickness (IMT), number of plagues, fractional area change (FAC), global circumferential strain (GCS), and standard deviation of CS (SD-CS) in both common carotid arteries were assessed using duplex ultrasound and velocity vector imaging (VVI). Patients with BAV were younger and had less co-morbidity, but showed a significantly larger ascending aorta (43.3  $\pm$  7.5 vs. 37.0  $\pm$  6.2 mm, p < 0.001) and a higher prevalence of aortopathy (61 vs. 30%, p = 0.021) than those with TAV. BAV patients showed a significantly lower IMT and fewer plaques. Although FAC and GCS were not significantly different between the two groups, they tended to be lower in the BAV group when each group was divided into three subgroups according to age. There was a significant age-dependent increase in IMT and decreases in FAC and GCS in the TAV group (p =0.005, p = 0.001, p = 0.002, respectively), but this phenomenon was not evident in the BAV group (p = 0.074, p = 0.248, p = 0.394, respectively). BAV patients with aortopathy showed a higher SD-CS than those without aortopathy (p = 0.040), reflecting disordered mechanical function. In conclusion, BAV patients have different carotid artery structure and function compared with TAV patients, suggesting intrinsic vascular abnormalities that are less affected by established cardiovascular risk factors and more strongly related to the presence of aortopathy.

Keywords: bicuspid aortic valve, aortopathy, ultrasound, velocity vector imaging, carotid artery

## INTRODUCTION

Bicuspid aortic valve (BAV) is the most common congenital heart valve disease (Verma and Siu, 2014). Patients with BAV are more likely to have proximal aortic dilation and systemic vascular dysfunction such as endothelial dysfunction or arterial stiffness than patients with a tricuspid aortic valve (TAV; Ferencik and Pape, 2003; Tadros et al., 2009). Intrinsic pathology of accelerated

1

degeneration of the aortic media and combined hemodynamic factors are considered to be the main contributors to aortic dilation (Fedak et al., 2002; Wilton and Jahangiri, 2006). Reduced arterial elasticity in any site of the aorta or carotid artery has been proven in patients with BAV because the intrinsic pathologic alterations are not confined to the proximal part of aorta but extend into the entire aorta (Grotenhuis et al., 2007; Bilen et al., 2012).

Assessment of carotid artery structure and function has been highlighted in patients with aortic valve (AV) disease because carotid atherosclerosis and degenerative AV disease have common risk factors and pathogenesis. However, the structural and functional characteristics of the carotid artery in patients with BAV compared to those with TAV have not been comprehensively demonstrated. Also, the association between carotid mechanical dysfunction and the presence of aortopathy is uncertain (Petrini et al., 2014). Recently, lower carotid strain and a higher carotid stiffness index were shown in patients with BAV than in healthy controls, especially when the patients have dilation of the aorta (Li et al., 2016). In another study examining IMT of the descending aorta, IMT of the descending aorta was not directly influenced by the presence of BAV. Age was the main determinant of the aortic IMT (Petrini et al., 2016).

In this study, we hypothesized that: (1) patients with BAV would present less atherosclerotic structural change in the carotid arteries than those with TAV, (2) patients with BAV would have a different carotid mechanical function reflecting intrinsic wall abnormalities, and (3) the presence of aortopathy in patients with BAV would affect the carotid artery mechanical function. To support our hypotheses, we comprehensively evaluated carotid arterial structure and function using either carotid artery Duplex ultrasound or velocity vector imaging (VVI) in patients with BAV, compared the findings with those in patients with TAV, and analyzed the data according to the presence of aortopathy.

## **METHODS**

#### **Study Subjects**

Twenty-eight patients with BAV disease and 27 patients with TAV were performed carotid artery Duplex ultrasound as part of preoperative evaluation before AV surgery at Severance Cardiovascular Hospital in Yonsei University (Seoul, South Korea) from January 2015 to January 2016. Patients with left ventricular systolic dysfunction (left ventricular ejection fraction <40%), rheumatic AV disease, arrhythmia, systemic inflammatory disease, and those who were not suitable for analysis by carotid VVI were excluded from the study. The patients' medical records were comprehensively reviewed regarding the following demographic and clinical risk factors: age, sex, hypertension, diabetes mellitus, dyslipidemia, and coronary artery disease (diagnosed as greater than 50% angiographic narrowing). According to valve dysfunction, the subjects were analyzed separately either in patients with severe AS or in patients with severe AR. Also, we divided the subjects into subgroups according to age: group 1 (<59 years), group 2 (60-69 years), and group 3 (≥70 years). Patients with BAV and those with TAV were also each categorized into two subgroups according to the presence of aortopathy (ascending aorta diameter >40 mm). This study was approved by our institutional ethics committee and complied with the Declaration of Helsinki. Written informed consent was exempt by the board as this study was a research involving the existing noninvasive images. Patient records/information was anonymized and deidentified prior to analysis.

### Echocardiography

Standard two-dimensional and Doppler measurements were performed at least 1 month before the AV surgery following current recommendations for the assessment of valvular stenosis or regurgitation (Baumgartner et al., 2009; Lancellotti et al., 2010). Congenital BAV was diagnosed when only two cusps were unequivocally identified in systole and diastole in the short-axis view, with a clear "fish mouth" appearance during systole, as described in a previous study (Lee et al., 2015). BAV morphology was classified into the following four types according to position and pattern of raphe and cusps: Type 1, one raphe with fusion of the left coronary and right coronary cusps; type 2, one raphe with fusion of the right coronary and non-coronary cusps; type 3, one raphe with fusion of the left coronary and non-coronary cusps; type 0, no raphe with two developed cusps. The severity of aortic stenosis (AS) or aortic regurgitation (AR) was assessed using an integrated approach. All measurements of the aorta were performed according to recommendations on the QRS complex of the electrocardiogram (Lang et al., 2005). The dimension of the sinus of Valsalva was measured perpendicular to the right and left (or none) aortic sinuses. The sinotubular junction was measured where the aortic sinuses meet the tubular aorta. The ascending aorta (AA) was measured  $\sim 2$  cm distal to the sinotubular junction. Continuous-wave Doppler was used to measure the aortic transvalvular maximal velocities, and peak and mean gradients were calculated using the simplified Bernoulli equation. AV area was calculated using the continuity equation (velocitytime integral method). Stroke volume was calculated using the Doppler method as follows:  $0.785 \times (left ventricular outflow)$ track diameter)  $^2$  × left ventricular outflow track velocity-time integral (Lang et al., 2005).

## **Carotid Artery Duplex Ultrasound**

Both carotid arteries were assessed using a high-resolution, realtime, 8-MHz linear scanner (Acuson SC2000<sup>TM</sup> Ultrasound System, Siemens Medical Solutions, USA Inc. Mountain View, CA). Optimal longitudinal and cross-sectional B-mode images of the common carotid arteries (CCAs) proximal to the bifurcation were obtained and stored digitally. A preliminary scan of internal, external, and common carotid arteries was performed to evaluate the presence of plaques and/or stenosis. Plaque was defined as either intima-media thickness (IMT) >1.3 mm or the presence of focal thickening at least 50% greater than the neighboring site on initial ultrasound examination. The IMT was calculated from manual measurements at the far wall of the carotid artery 1 cm proximal to the carotid bulb of both CCAs from leading edge (lumen-intima) to leading edge (media-adventitia) during end diastole (Sillesen et al., 2012).

#### **Carotid Artery Velocity Vector Imaging**

VVI measurements were performed on cross-sectional, twodimensional ultrasound images of carotid arteries using an offline VVI workstation (Syngo US Workplace, Siemens). To obtain the optimal image for VVI analysis the images were stored at a rate of 60-120 frames/s using acoustic capture. Crosssectional images of the CCA proximal to the bifurcation were scanned at the site without plaques. Cross-sectional images of the CCA either on the left or on the right from proximal to the bifurcation were divided into six segments. All segments were plotted by manually locating the endpoints of each segment on media-adventitia borders. The carotid artery borders were then identified and outlined according to the locations of the endpoints computed by the workstation (Cho et al., 2010; Yang et al., 2010, 2011). The fractional area change (FAC) was defined as the percentage change in cross-sectional area (CSA) between systole and diastole: FAC (%) = (largest CSA - smallest CSA/(largest CSA) × 100. Global circumferential strain (GCS) was calculated as the average of peak circumferential strain of the six segments from each CCA (Kim et al., 2013). The GCS values from both CCAs were then averaged. The standard deviations of CS (SD-CS) of the six segments were analyzed on each CCA, and then the values from both CCAs were averaged. The inter-observer and intra-observer variability values for the VVI analyses were previously evaluated using 20 random carotid images in our laboratory (Cho et al., 2010; Yang et al., 2010). Representative images are shown in Figure 1.

#### **Statistical Analyses**

Data are expressed as mean  $\pm$  standard deviation or as frequency and percentage. Continuous variables were compared using Student's *t*-test or analysis of variance (ANOVA), and categorical variables were compared with Fisher's exact test or Chi-squared test. To evaluate the relationships between aging and various carotid arterial measurements, participants were divided into subgroups according to age followed by evaluation of age-related changes in arterial measurements by analysis of variance. *P* < 0.05 were considered statistically significant. Statistical analysis was performed using standard software (SPSS 22.0, SPSS Inc., Chicago, IL).

## RESULTS

#### **Baseline Characteristics**

**Table 1** displays baseline characteristics of the two groups. Patients with BAV were significantly younger than those with TAV. The BAV subjects had fewer co-morbidities such as hypertension, dyslipidemia, and coronary artery disease, but gender proportion, prevalence of diabetes mellitus, history of smoking, average blood pressure, heart rate and systemic vascular resistance were comparable between the two groups. There were no significant differences in medication histories.

**Table 2** shows echocardiographic characteristic of the two groups. In terms of AV dysfunction, about two-thirds of patients in each group had severe AS, and the remainder showed severe AR, without any differences between the two groups. According to the classification of BAV morphology, type 1 morphology was the most prevalent (n = 13, 45%). Patients with BAV had a significantly larger ascending aorta ( $43.3 \pm 7.5$  vs.  $37.0 \pm 6.2$  mm, p < 0.001) and a higher prevalence of aortopathy (61 vs. 30%, p = 0.021) than those with TAV. The LV dimensions, ejection fraction, and stroke volume on echocardiography were comparable between the two groups. Regarding LV diastolic function, TAV patients had a higher E/e' and more enlarged left atrium than BAV patients.

### **Carotid Artery Structure and Function**

**Table 3** shows the data from duplex ultrasound and VVI in the two groups. Patients with BAV showed a significantly lower IMT, fewer plaques, and a lower incidence of carotid artery stenosis. These structural differences probably reflect the younger age and lower prevalence of common cardiovascular risk factors and coronary artery disease in patients with BAV. In VVI with speckle tracking method, FAC and GCS, which reflect arterial distensibility and mechanical function, respectively, tended to be lower in patients with BAV compared to those with TAV even though the patients with BAV were younger.

**Table 4** presents the comparisons of carotid structure and function between BAV patients and TAV patients according to valve dysfunction. In patients with severe AS, number of carotid plaques tended to be lower in BAV patients than in TAV patients

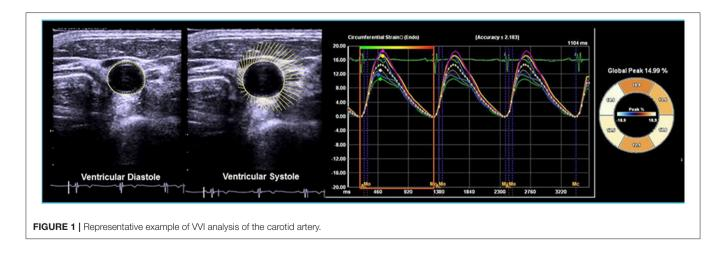

#### **TABLE 1** | Baseline characteristics of the study population.

	BAV (n = 28)	TAV (n = 27)	p-value
Age, year	58.2 ± 11.1	70.2 ± 11.3	< 0.001
Men, n (%)	20 (71)	16 (59)	0.343
Body mass index, g/m <sup>2</sup>	$24.0\pm3.3$	$24.0\pm2.6$	0.962
Hypertension, n (%)	9 (32)	18 (67)	0.010
Diabetes mellitus, n (%)	1 (4)	4 (15)	0.147
Dyslipidemia, n (%)	12 (43)	18 (67)	0.038
Smoking, n (%)	12 (43)	7 (26)	0.187
CAD, n (%)	9 (33)	19 (70)	0.006
Systolic blood pressure, mmHg	$120.4 \pm 15.1$	$123.3 \pm 12.8$	0.445
Diastolic blood pressure, mmHg	$73.6\pm13.8$	$68.5\pm8.5$	0.103
Heart rate, bpm	$67 \pm 8$	$69 \pm 12$	0.475
Systemic vascular resistance, dyne-sec-cm <sup>-5</sup>	$1416\pm600$	$1354\pm466$	0.686
MEDICATION			
RAAS blocker, n (%)	13 (46)	18 (67)	0.250
ß-blocker, n (%)	8 (28)	12 (44)	0.316
Calcium channel blocker, n (%)	7 (25)	8 (30)	0.823
Diuretics, n (%)	11 (39)	19 (70)	0.055
Statin, n (%)	11 (39)	12 (44)	0.878

BAV, bicuspid aortic valve; TAV, tricuspid aortic valve; CAD, coronary artery disease; bpm, beats per minute; RAAS, renin angiotensin aldosterone system.

TABLE 2 | Echocardiographic characteristics of the study population.

	BAV (n = 28)	TAV (n = 27)	p-value	
AORTIC VALVE DYSFUNCTION				
Severe AS, n (%)	20 (71)	18 (67)	0.702	
Severe AR, n (%)	8 (29)	9 (33)		
Mean systolic PG, mmHg	$46.4\pm23.6$	$50.1\pm22.2$	0.599	
BAV PHENOTYPES				
Type 1 (RCC+LCC)	13 (45)	-	-	
Type 2 (RCC+NCC)	5 (17)	-	-	
Type 3 (LCC+NCC)	O (O)	-	-	
Type 0 (No raphe)	10 (34)	-	-	
AORTA CHARACTERISTICS				
Valsalva sinus, mm	$35.8\pm8.1$	$33.9\pm5.7$	0.320	
Ascending aorta, mm	$43.3\pm7.5$	$37.0\pm6.2$	< 0.001	
Presence of aortopathy, n (%)	17 (61)	8 (30)	0.021	
LEFT VENTRICULAR FUNCT	ION			
LVEDD, mm	$53.3\pm10.2$	$56.5\pm11.7$	0.275	
LVESD, mm	$36.1\pm8.7$	$37.9\pm10.4$	0.495	
LVEF, %	$63.2\pm7.8$	$64.4\pm10.2$	0.639	
Stroke volume, ml	$87.6\pm28.9$	$86.2\pm33.4$	0.877	
E/e'	$13.1\pm5.3$	$19.1\pm9.8$	0.026	
LA volume index, ml/m <sup>2</sup>	$38.9 \pm 14.0$	$49.9\pm17.5$	0.008	

AS, aortic stenosis; AR, aortic regurgitation; PG, pressure gradient; LVEDD, left ventricular end-diastolic dimension; LVESD, left ventricular end-systolic dimension; LVEF, left ventricular ejection fraction; LA, left atrium.

(p = 0.086). In the subgroup of severe AR, carotid IMT, number of carotid plaques and incidence of carotid artery stenosis were significantly lower in BAV patients compared to TAV patients TABLE 3 | Carotid artery structure and function of the study population.

	BAV (n = 28)	TAV (n = 27)	p-value	
DUPLEX ULTRASOUND				
Carotid intima-media thickne	SS			
Average, mm	$0.77\pm0.17$	$0.92\pm0.16$	0.003	
Left, mm	$0.79\pm0.20$	$0.94\pm0.20$	0.005	
Right, mm	$0.76\pm0.18$	$0.89\pm0.19$	0.012	
Carotid plaque				
Total number	$1.8\pm2.0$	$3.2\pm2.3$	0.017	
No plaque, <i>n</i> (%)	9 (32)	4 (15)	0.130	
Single, n (%)	7 (25)	1 (4)	0.029	
Multiple, n (%)	12 (43)	21 (81)	0.004	
Carotid artery stenosis, n (%)	3 (11)	6 (22)	0.045	
VELOCITY VECTOR IMAGING	à			
Fractional area change				
Average, %	$8.52\pm5.96$	$9.86\pm 6.25$	0.421	
Left, %	$8.15\pm6.12$	$9.36\pm6.77$	0.487	
Right, %	$8.90\pm 6.25$	$10.36\pm6.26$	0.392	
Peak circumferential strain, %	0			
Average, %	$3.67\pm3.59$	$4.52\pm3.52$	0.380	
Left, %	$3.46\pm3.71$	$4.22\pm3.67$	0.451	
Right, %	$3.88\pm3.70$	$4.81\pm3.77$	0.354	
SD of peak circumferential strain				
Average, %	$2.76\pm1.90$	$3.21 \pm 1.90$	0.384	
Left, %	$2.27\pm1.46$	$2.49 \pm 1.27$	0.553	
Right, %	$3.25\pm3.06$	$3.93\pm3.20$	0.424	

BAV, bicuspid aortic valve; TAV, tricuspid aortic valve; SD, standard deviation.

**TABLE 4** | Carotid artery structure and function in the subgroups according to valve dysfunction.

	BAV	TAV	<i>p</i> -value
With severe AS	(n = 20)	(n = 18)	
Carotid intima-media thickness, mm	$0.82\pm0.17$	$0.89\pm0.16$	0.246
Carotid plaque, n	$2.1\pm2.1$	$3.5\pm2.6$	0.086
Carotid artery stenosis, n (%)	2 (10)	3 (17)	0.789
Fractional area change, %	$6.17\pm2.83$	$6.45\pm2.44$	0.731
Peak circumferential strain, %	$2.39 \pm 1.54$	$2.66\pm1.13$	0.567
SD of peak circumferential strain, %	$3.57\pm2.90$	$3.83\pm2.14$	0.696
With severe AR	(n = 8)	(n = 9)	
Carotid intima-media thickness, mm	$0.68 \pm 0.17$	0.92 ±0.16	0.019
Carotid plaque, n	$0.6\pm0.8$	$2.5\pm2.3$	0.017
Carotid artery stenosis, n (%)	1 (13)	3 (33)	0.056
Fractional area change, %	$13.79\pm8.80$	$16.52 \pm 5.87$	0.450
Peak circumferential strain, %	$6.75\pm5.29$	$4.52\pm3.70$	0.560
SD of peak circumferential strain, %	$3.57\pm2.90$	$3.83\pm2.14$	0.550

BAV, bicuspid aortic valve; TAV, tricuspid aortic valve; AS, aortic stenosis; AR, aortic regurgitation; SD, standard deviation

(p = 0.019, p = 0.017, and p = 0.056, respectively). Although, the subgroups had a small number of patients, the main findings are consistent with the results from overall patients.

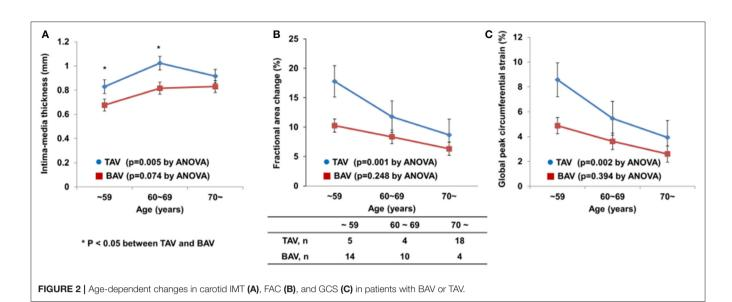

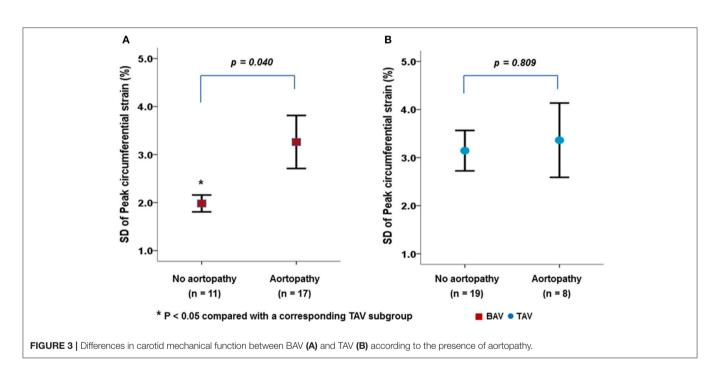

The patients in each group were classified into three subgroups according to age. **Figure 2** shows carotid IMT, FAC, and GCS according to age group. Interestingly, there was a significant age-dependent increase in carotid IMT and decreases in FAC and GCS of CCAs in the TAV group (p = 0.005, p = 0.001, p = 0.002, respectively), but this phenomenon was not evident in the BAV group (p = 0.074, p = 0.248, p = 0.394, respectively). The average carotid IMT in patients with BAV who were <70 years old was significantly lower than that in patients with TAV of corresponding age. In addition, FAC and GCS were consistently lower in patients with BAV than in patients with TAV in each subgroup based on age.

**Figure 3** presents the VVI parameters according to the presence of aortopathy in patients with BAV or TAV. BAV patients with aortopathy showed a significantly higher SD-CS than those without aortopathy (**Figure 3A**, p = 0.040). However, the presence of aortopathy had no apparent influence on carotid mechanical function in patients with TAV (**Figure 3B**, p = 0.809).

**Table 5** presents the comparisons of aortic valve, aorta and carotid artery characteristics and function according to the BAV phenotypes. The number of carotid plaques was the highest in patients with type 0 phenotype probably due to the relatively higher prevalence of severe AS in the type 0 phenotype. The averages in FAC and GCS in patients with type 0 phenotype

TABLE 5   Aortic valve, aorta and carotid artery characteristics according to B	BAV
phenotypes.	

Type 1 RCC+LCC	Type 2	Type 0 No	p-value
( <i>n</i> = 13)	RCC+NCC (n = 5)	raphe $(n = 10)$	p-value
54.9±11.5	62.0 ± 9.4	61.0 ± 11.4	0.316
8 (62)	3 (60)	9 (90)	0.051
8 (62)	4 (80)	5 (50)	0.535
$0.73\pm0.18$	0.84 ± 0.20	0.83 ± 0.15	0.515
$0.60\pm0.91$	$2.20\pm1.09$	$2.89 \pm 2.66$	0.009
1 (10)	2 (40)	1 (10)	0.689
$10.03 \pm 7.88$	$7.67\pm4.85$	6.02 ±2.98	0.731
$4.70\pm4.69$	$3.04\pm2.25$	$2.30\pm1.62$	0.277
$3.51\pm2.82$	$2.54\pm0.65$	2.31 ± 1.93	0.202
	$54.9\pm11.5$ 8 (62) 8 (62) 0.73 ± 0.18 0.60 ± 0.91 1 (10) 10.03 ± 7.88 4.70 ± 4.69	$54.9\pm11.5$ $62.0\pm9.4$ $8(62)$ $3(60)$ $8(62)$ $4(80)$ $0.73\pm0.18$ $0.84\pm0.20$ $0.60\pm0.91$ $2.20\pm1.09$ $1(10)$ $2(40)$ $10.03\pm7.88$ $7.67\pm4.85$ $4.70\pm4.69$ $3.04\pm2.25$	$54.9\pm11.5$ $62.0\pm9.4$ $61.0\pm11.4$ $8$ (62) $3$ (60) $9$ (90) $8$ (62) $4$ (80) $5$ (50) $0.73\pm0.18$ $0.84\pm0.20$ $0.83\pm0.15$ $0.60\pm0.91$ $2.20\pm1.09$ $2.89\pm2.66$ $1$ (10) $2$ (40) $1$ (10) $10.03\pm7.88$ $7.67\pm4.85$ $6.02\pm2.98$ $4.70\pm4.69$ $3.04\pm2.25$ $2.30\pm1.62$

BAV, bicuspid aortic valve; TAV, tricuspid aortic valve; AS, aortic stenosis; SD, standard deviation.

tended to be lower compared to those with other phenotypes without statistical significance.

#### DISCUSSION

The principal findings of this study are as follows: (1) Patients with BAV show fewer structural changes in carotid arteries related to atherosclerosis than patients with TAV, and (2) patients with BAV manifest greater mechanical dysfunction as assessed by VVI, probably related to arterial intrinsic pathology, compared to patients with TAV. Furthermore, our study reveals an important pathophysiological linkage between bicuspid aortopathy and vascular dysfunction by presenting the attenuated age-dependent changes in carotid arterial function and the relationship with the presence of aortopathy. To the best of our knowledge, this study is the first to demonstrate the characteristics of carotid artery structure and function in BAV patients with VVI.

# Histologic and Functional Changes of Vasculature in Patients with BAV

The BAV population has been reported to manifest increased degradation of elastin and collagen in the aortic wall mediated by matrix metalloproteinase-2, which is strongly expressed in tissue excised from the proximal aorta of patients with BAV (de Sa et al., 1999; Niwa et al., 2001). Overexpression of matrix metalloproteinase-2 is not only confined to the proximal aorta, but is also evident in the pulmonary trunk and thoracic aorta in patients with BAV (Fedak et al., 2005; Rabkin, 2014). In addition, a higher plasma level of matrix metalloproteinase-2 has been demonstrated in patients with BAV (Tzemos et al., 2010). The histological and serologic evidence of matrix metalloproteinase-2 overexpression in patients with BAV suggests a widespread

pathology in systemic vasculature (Tzemos et al., 2010; Wang et al., 2014). On the other hand, BAV hemodynamics and flow abnormalities may initiate the aortopathy as a compensatory response to maintain constant wall shear stress. Abnormal hemodynamics in the ascending aorta may drive the production of circulating matrix metalloproteinase-2, and then affect the entire arterial system (Bissell et al., 2013).

Regarding systemic vascular function, increased central aortic stiffness in patients with BAV has been reported in previous studies (Nistri et al., 2008; Shim et al., 2011; Warner et al., 2013). Central aortic stiffness was positively correlated with the degree of aortic dilation in subjects with BAV (Shim et al., 2011). Interestingly, increased central aortic stiffness was found even in patients with non-dilated proximal aortas (Shim et al., 2011; Warner et al., 2013). Therefore, the functional changes of systemic arteries probably precede apparent structural changes. Recently, a few investigators have evaluated carotid elasticity using two dimensional and M-mode echocardiography (Li et al., 2016). The lower carotid strain and a higher carotid stiffness index in BAV patients with or without proximal aorta dilation than in healthy controls (Li et al., 2016). In another study examining IMT of the descending aorta, IMT of the descending aorta was not influenced by the presence of BAV but determined by aging (Petrini et al., 2016). Furthermore, the clinical implications of functional and structural abnormalities of the aorta have been highlighted in patients with BAV. In subjects with a normally functioning BAV, increased aortic stiffness and dilated ascending aorta were well correlated with left ventricular diastolic function (Lee et al., 2015). Moreover, in patients with moderately dysfunctional BAV, the presence of aortopathy and decreased aortic compliance were related to symptom status and clinical outcomes (Lee et al., 2017). Therefore, the assessment of structural and functional abnormalities of the proximal aorta and systemic vasculature is clinically important in patients with BAV.

In the present study, we evaluated vascular function using carotid VVI and presented different characteristics of carotid arterial mechanical function in patients with BAV compared to those with TAV. In general, the results from this study are consistent with the previous studies introduced above. Our findings suggest that the presence of aortopathy in a proximal ascending aorta in BAV patients is a marker of a more advanced process resulting in widespread alterations in artery elasticity (Fedak et al., 2002; Grotenhuis et al., 2007).

# Detection of Vascular Dysfunction using Carotid VVI

Arterial assessment using VVI could represent a valuable new method for noninvasive quantification of vascular properties (Cannesson et al., 2006; Pirat et al., 2006). VVI allows direct assessment of angle-independent and instantaneous quantification of arterial elastic properties and vascular mechanics by measuring arterial wall strain and strain rate in both regional and segmental aspects (Kim et al., 2013). In previous studies using VVI, we characterized not only the vascular functional alterations in patients with specific vascular disorders such as Marfan syndrome or Takayasu's arteritis (Cho et al., 2010; Yang et al., 2010), but also normal vascular aging in healthy individuals (Yang et al., 2011). FAC, average CS, and strain rate in VVI were significantly correlated with conventional parameters of arterial stiffness. Moreover, the correlations between functional variables of VVI and collagen content of the arterial wall were validated in an animal experimental study (Kim et al., 2013). Since carotid duplex ultrasound is feasible and practical, it has been widely used for detection of subclinical atherosclerosis in clinical practice. The simple addition of VVI measurement for the carotid artery could provide incremental information for assessing vascular functional changes.

Many previous studies have demonstrated a marked reduction in arterial compliance with advancing age (Boutouyrie et al., 1992; Tanaka et al., 2000). We showed an age-dependent increase in carotid IMT and decreases in FAC and GCS of CCAs in patients with TAV, but this phenomenon was not evident in patients with BAV. These observations suggest that patients with BAV have intrinsic vascular abnormalities rather than features of common vascular aging that are affected by traditional cardiovascular risk factors. Recently, structural and functional assessment of carotid arteries with ultrasound has become popular not only for detection of subclinical atherosclerosis, but also for risk stratification before cardiac surgery. This study provides insight into the different carotid structure and function in patients with BAV. Therefore, to interpret the results from carotid VVI techniques, we should consider an individual's AV phenotype and the presence of aortopathy. Conversely, if there is difficulty in distinguishing the patient's AV phenotype because of extensive calcified AV, carotid artery structural and functional assessment might provide additional information.

#### LIMITATIONS

Several limitations of this study should be noted. First, this study is a small size, cross-sectional study from a single center. Second, there was an age difference between the patients with BAV and

#### REFERENCES

- Baumgartner, H., Hung, J., Bermejo, J., Chambers, J. B., Evangelista, A., and Griffin, B. P. (2009). American society of echocardiography; european association of echocardiography. Echocardiographic assessment of valve stenosis: EAE/ASE recommendations for clinical practice. Eur. J. Echocardiogr. 10, 1–25. doi: 10.1093/ejechocard/jen303
- Bilen, E., Akcay, M., Bayram, N. A., Kocak, U., Kurt, M., Tanboga, I. H., et al. (2012). Aortic elastic properties and left ventricular diastolic function in patients with isolated bicuspid aortic valve. *J. Heart Valve Dis.* 21, 189–194.
- Bissell, M. M., Hess, A. T., Biasiolli, L., Glaze, S. J., Loudon, M., Pitcher, A., et al. (2013). Aortic dilation in bicuspid aortic valve disease: flow pattern is a major contributor and differs with valve fusion type. *Circ. Cardiovasc. Imaging* 6, 499–507. doi: 10.1161/CIRCIMAGING.113.000528
- Boutouyrie, P., Laurent, S., Benetos, A., Girerd, X. J., Hoeks, A. P., and Safar, M. E. (1992). Opposing effects of ageing on distal and proximal large arteries in hypertensives. *J. Hypertens. Suppl.* 10, S87–S91. doi: 10.1097/00004872-199208001-00023
- Cannesson, M., Tanabe, M., Suffoletto, M. S., Schwartzman, D., and Gorcsan, J. (2006). Velocity vector imaging to quantify ventricular dyssynchrony and

those with TAV, although this was compensated by adjusting for age in the stepwise multivariate subgroup analysis. Second, all patients had significant AV dysfunction because they had been referred for carotid ultrasound as a part of preoperative carotid evaluation. Significant stenosis or regurgitation of the AV could influence carotid artery function. However, the proportion of patients with severe AS or AR and the mean systolic pressure gradient across the AV in each group were comparable. In addition, baseline left ventricular ejection fraction and stroke volume in each group were within normal ranges without any differences. Third, any circulating biomarkers relating BAV aortopathy were not assessed in the present study. Further studies are warranted for the correlation between circulating biomarkers and carotid mechanical function.

#### CONCLUSION

Patients with BAV have different carotid artery structure and function compared to those with TAV, suggesting intrinsic vascular abnormalities that are less affected by traditional cardiovascular risk factors and aging and more strongly related to the presence of aortopathy. This finding supports the need for comprehensive evaluation of vascular function in patients with BAV.

#### **AUTHOR CONTRIBUTIONS**

MK: Analyzed data; interpreted results; drafted manuscript; approved final version of manuscript; accountable for accuracy and integrity of the work. CS: Conception of research; design of research; analyzed data; interpreted results; prepared figures; reviewed and revised manuscript; approved final version of manuscript; accountable for accuracy and integrity of the work. SY: Design of research; analyzed data; IC: Edited and revised manuscript; GH: Conception of research; reviewed and revised manuscript; NC: Edited and revised manuscript.

predict response to cardiac resynchronization therapy. Am. J. Cardiol. 98, 949–955. doi: 10.1016/j.amjcard.2006.04.045

- Cho, I. J., Yang, W. I., Shim, C. Y., Kim, S. A., Chang, H. J., Jang, Y., et al. (2010). Assessment of mechanical properties of common carotid artery in Takayasu's arteritis using velocity vector imaging. *Circ. J.* 74, 1465–1470. doi: 10.1253/circj.CJ-09-0839
- de Sa, M., Moshkovitz, Y., Butany, J., and David, T. E. (1999). Histologic abnormalities of the ascending aorta and pulmonary trunk in patients with bicuspid aortic valve disease: clinical relevance to the ross procedure. *J. Thorac. Cardiovasc. Surg.* 118, 588–594. doi: 10.1016/S0022-5223(99)70002-4
- Fedak, P. W., David, T. E., Borger, M., Verma, S., Butany, J., and Weisel, R. D. (2005). Bicuspid aortic valve disease: recent insights in pathophysiology and treatment. *Expert Rev. Cardiovasc. Ther.* 3, 295–308. doi: 10.1586/14779072.3.2.295
- Fedak, P. W., Verma, S., David, T. E., Leask, R. L., Weisel, R. D., and Butany, J. (2002). Clinical and pathophysiological implications of a bicuspid aortic valve. *Circulation*. 106, 900–904. doi: 10.1161/01.CIR.0000027905.26586.E8
- Ferencik, M., and Pape, L. A. (2003). Changes in size of ascending aorta and aortic valve function with time in patients with congenitally bicuspid aortic valves. *Am. J. Cardiol.* 92, 43–46. doi: 10.1016/S0002-9149(03)00462-4

- Grotenhuis, H. B., Ottenkamp, J., Westenberg, J. J., Bax, J. J., Kroft, L. J., and de Roos, A. (2007). Reduced aortic elasticity and dilatation are associated with aortic regurgitation and left ventricular hypertrophy in nonstenotic bicuspid aortic valve patients. J. Am. Coll. Cardiol. 49, 1660–1665. doi: 10.1016/j.jacc.2006.12.044
- Kim, S. A., Lee, K. H., Won, H. Y., Park, S., Chung, J. H., Jang, Y., and Ha, J. W. (2013). Quantitative assessment of aortic elasticity with aging using velocityvector imaging and its histologic correlation. *Arterioscler. Thromb. Vasc. Biol.* 33, 1306–1312. doi: 10.1161/ATVBAHA.113.301312
- Lancellotti, P., Tribouilloy, C., Hagendorff, A., Moura, L., Popescu, P., Agricola, E., et al. (2010). European association of echocardiography recommendations for the assessment of valvular regurgitation. Part 1: aortic and pulmonary regurgitation (native valve disease). *Eur. J. Echocardiogr.* 11, 223–244. doi: 10.1093/ejechocard/jeq030
- Lang, R., Bierig, M., Devereux, R., Flachskampf, F., Foster, E., Pellikka, P., et al. (2005). Recommendations for chamber quantification: a report from the American society of echocardiography's guidelines and standards committee and the chamber quantification writing group, developed in conjunction with the european association of echocardiography, a branch of the european society of cardiology. *J. Am. Soc. Echocardiogr.* 18, 1440–1463. doi: 10.1016/j.echo.2005.10.005
- Lee, S. Y., Shim, C. Y., Hong, G. R., Cho, I. J., Chang, H. J., Ha, J. W., et al. (2017). Determinants and prognostic significance of symptomatic status in patients with moderately dysfunctional bicuspid aortic valves. *PLoS ONE* 12:e0169285. doi: 10.1371/journal.pone.0169285
- Lee, S. Y., Shim, C. Y., Hong, G. R., Seo, J., Cho, I., Cho, I. J., et al. (2015). Association of aortic phenotypes and mechanical function with left ventricular diastolic function in subjects with normally functioning bicuspid aortic valves and comparison to subjects with tricuspid aortic valves. *Am. J. Cardiol.* 116, 1547–1554. doi: 10.1016/j.amjcard.2015.08.017
- Li, Y., Deng, X. J., Bi, Y. N., Liu, J. Z., and Li, L. (2016). Evaluation of myocardial strain and artery elasticity using speckle tracking echocardiography and highresolution ultrasound in patients with bicuspid aortic valve. *Int. J. Cardiovasc. Imaging.* 32, 1063–1069. doi: 10.1007/s10554-016-0876-2
- Nistri, S., Grande-Allen, J., Noale, M., Basso, C., Siviero, P., Maggi, S., et al. (2008). Aortic elasticity and size in bicuspid aortic valve syndrome. *Eur. Heart J.* 29, 472–479. doi: 10.1093/eurheartj/ehm528
- Niwa, K., Perloff, J. K., Bhuta, S. M., Laks, H., Drinkwater, D. C., Child, J. S., et al. (2001). Structural abnormalities of great arterial walls in congenital heart disease: light and electron microscopic analyses. *Circulation* 103, 393–400. doi: 10.1161/01.CIR.103.3.393
- Petrini, J., Jenner, J., Rickenlund, A., Eriksson, P., Franco-Cereceda, A., Caidahl, K., et al. (2014). Elastic properties of the descending aorta in patients with a bicuspid or tricuspid aortic valve and aortic valvular disease. J. Am. Soc. Echocardiogr. 27, 393–404. doi: 10.1016/j.echo.2013.12.013
- Petrini, J., Yousry, M., Eriksson, P., Björk, H. M., Rickenlund, A., Franco-Cereceda, A., et al. (2016). Intima-media thickness of the descending aorta in patients with bicuspid aortic valve. *IJC Heart Vasculature*. 11, 74–79. doi: 10.1016/j.ijcha.2016.03.014
- Pirat, B., McCulloch, M. L., and Zoghbi, W. A. (2006). Evaluation of global and regional right ventricular systolic function in patients with pulmonary hypertension using a novel speckle tracking method. Am. J. Cardiol. 98, 699–704. doi: 10.1016/j.amjcard.2006.03.056
- Rabkin, S. W. (2014). Differential expression of MMP-2, MMP-9 and TIMP proteins in thoracic aortic aneurysm-comparison with and

without bicuspid aortic valve: a meta-analysis. VASA 43, 433–442. doi: 10.1024/0301-1526/a000390

- Shim, C. Y., Cho, I. J., Yang, W. I., Kang, M. K., Park, S., Ha, J. W., et al. (2011). Central aortic stiffness and its association with ascending aorta dilation in subjects with a bicuspid aortic valve. J. Am. Soc. Echocardiogr. 24, 847–852. doi: 10.1016/j.echo.2011.04.017
- Sillesen, H., Muntendam, P., Adourian, A., Entrekin, R., Garcia, M., Falk, E., et al. (2012). Carotid plaque burden as a measure of subclinical atherosclerosis: comparison with other tests for subclinical arterial disease in the high risk plaque bioimage study. *JACC Cardiovasc. Imaging* 5, 681–689. doi: 10.1016/j.jcmg.2012.03.013
- Tadros, T. M., Klein, M. D., and Shapira, O. M. (2009). Ascending aortic dilatation associated with bicuspid aortic valve: pathophysiology, molecular biology, and clinical implications. *Circulation* 119, 880–890. doi: 10.1161/CIRCULATIONAHA.108.795401
- Tanaka, H., Dinenno, F. A., Monahan, K. D., Clevenger, C. M., DeSouza, C. A., and Seals, D. R.,(2000). Aging, habitual exercise, and dynamic arterial compliance. *Circulation* 102, 1270–1275. doi: 10.1161/01.CIR.102. 11.1270
- Tzemos, N., Lyseggen, E., Silversides, C., Jamorski, M., Tong, J. H., Harvey, P., et al. (2010). Endothelial function, carotidfemoral stiffness, and plasma matrix metalloproteinase-2 in men with bicuspid aortic valve and dilated aorta. J. Am. Coll. Cardiol. 55, 660–668. doi: 10.1016/j.jacc.2009.08.080
- Verma, S., and Siu, S. C. (2014). Aortic dilatation in patients with bicuspid aortic valve. N. Engl. J. Med. 370, 1920–1929. doi: 10.1056/NEJMra12 07059
- Wang, Y., Wu, B., Dong, L., Wang, C., Wang, X., and Shu, X. (2014). Circulating matrix metalloproteinase patterns in association with aortic dilatation in bicuspid aortic valve patients with isolated severe aortic stenosis. *Heart Vessels* 31, 189–197. doi: 10.1007/s00380-014-0593-5
- Warner, P., Al-Quthami, A., Brooks, E., Kelley-Hedgepeth, A., Patvardhan, E., Kuvin, J., et al. (2013). Augmentation index and aortic stiffness in bicuspid aortic valve patients with non-dilated proximal aortas. *BMC Cardiovasc. Disord.* 13:19. doi: 10.1186/1471-2261-13-19
- Wilton, E., and Jahangiri, M. (2006). Post-stenotic aortic dilatation. J. Cardiothorac. Surg. 1, 1–11. doi: 10.1186/1749-8090-1-7
- Yang, W. I., Shim, C. Y., Bang, W. D., Oh, C. M., Chang, H. J., Chung, N., et al. (2011). Asynchronous arterial systolic expansion as a marker of vascular aging: assessment of the carotid artery with velocity vector imaging. *J. Hypertens.* 29, 2404–2412. doi: 10.1097/HJH.0b013e32834c46dd
- Yang, W. I., Shim, C. Y., Cho, I. J., Chang, H. J., Choi, D., Jang, Y., et al. (2010). Dyssynchronous systolic expansion of carotid artery in patients with marfan syndrome. *J. Am. Soc. Echocardiogr.* 23, 1310–1316. doi: 10.1016/j.echo.2010.08.022

**Conflict of Interest Statement:** The authors declare that the research was conducted in the absence of any commercial or financial relationships that could be construed as a potential conflict of interest.

Copyright © 2017 Kim, Shim, You, Cho, Hong, Ha and Chung. This is an open-access article distributed under the terms of the Creative Commons Attribution License (CC BY). The use, distribution or reproduction in other forums is permitted, provided the original author(s) or licensor are credited and that the original publication in this journal is cited, in accordance with accepted academic practice. No use, distribution or reproduction is permitted which does not comply with these terms.

8