

Oral Hairy Leukoplakia in Patient with Human Immunodeficiency Virus Infection

Gunwoo Park, Hyung Joon Ahn, Jong-Hoon Choi, Jeong-Seung Kwon

Department of Orofacial Pain and Oral Medicine, Dental Hospital, Yonsei University College of Dentistry, Seoul, Korea

Received March 23, 2015

Revised April 1, 2015

Accepted April 17, 2015

Correspondence to:

Jeong-Seung Kwon
Department of Orofacial Pain and Oral
Medicine, Dental Hospital, Yonsei
University College of Dentistry, 50-1
Yonsei-ro, Seodaemun-gu, Seoul
120-752, Korea
Tel: +82-2-2228-3111
Fax: +82-2-393-5673
E-mail: jskwon@yuhs.ac

Oral hairy leukoplakia occurs on the lateral surface of the tongue that clinically as an asymptomatic white lesion. It is mainly found in patient with human immunodeficiency virus infection. However, it rarely outbreak immunosuppressed patients after organ transplantation, or the patients taking steroids or immunosuppressants. It is the result of proliferating Epstein-Barr virus in the oral epithelium. Most of human immunodeficiency virus infected patients with oral hairy leukoplakia are highly contagious and possible to progress acquired immunodeficiency syndrome. Therefore, the early diagnosis of oral hairy leukoplakia is very important. Taking a thorough history and human immunodeficiency virus screening test is highly recommended in case oral hairy leukoplakia is detected. In this case, a 29-year-old man presented with whitish lesion on lateral border of tongue is diagnosed as oral hairy leukoplakia and human immunodeficiency virus infection.

Key Words: Acquired immunodeficiency syndrome; Herpesvirus-4, human; HIV; Leukoplakia, hairy

INTRODUCTION

Oral hairy leukoplakia (OHL) typically occurs on the lateral surface of the tongue as a painless whitish plaque that is not removable by rubbing. OHL is known to be caused by Epstein-Barr virus (EBV; human herpesvirus-4) infection.¹⁻³⁾ It is mainly found in patients infected with human immunodeficiency virus (HIV).⁴⁾

In this case, a 29-year-old man with a lesion on the lateral borders of the tongue was screened and diagnosed with HIV infection.

CASE REPORT

A 29-year-old man presented with whitish lesion of tongue. The lesion developed 4 months ago. He had no history of systemic disease and had not taken any medication. He was healthy and a nonsmoker.

Clinical examination revealed whitish plaque with corrugated and hairy surface on the lateral border of tongue (Fig. 1). It was not tender when palpated and not removed by rubbing.

It was clinically diagnosed as OHL. In order to determine HIV infection, OraQuick ADVANCE rapid HIV-1/2 antibody test (OraSure Technologies, Bethlehem, PA, USA) was carried out. It showed a positive result. Then consultation to the division of infectious diseases was done for the definite diagnosis and treatment. For the treatment of intraoral lesion, acyclovir cream (Zovirax; Dong-A ST, Seoul, Korea) was topically applied.

After 1 week, it was not improved by topical application of acyclovir. Finally, he was diagnosed with HIV infection by serologic test. EBV antibodies were detected in the serum of the patient, and CD4+ T cell was significantly decreased (3/μL). After that, he had been receiving antiretroviral therapy.



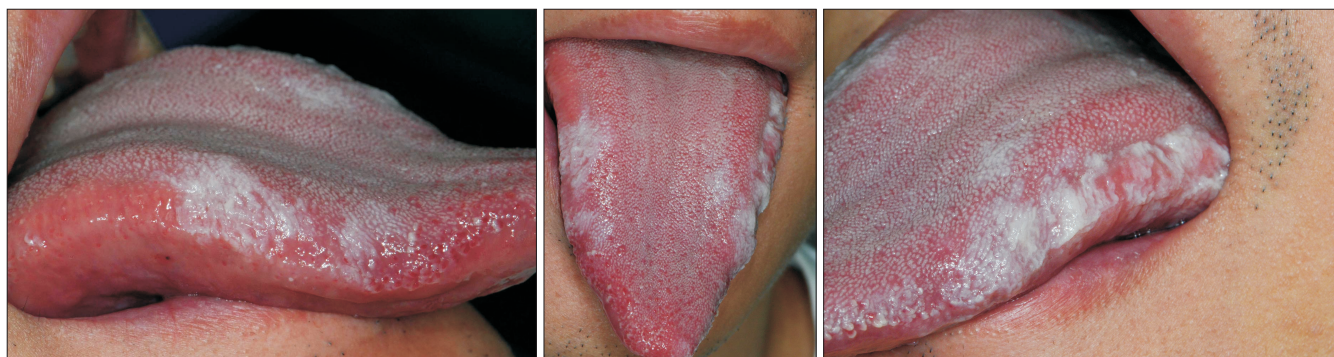

Fig. 1. Intraoral picture at the first visit. Whitish plaque with corrugated and hairy surface observed on the lateral border of tongue.

Table 1. Accuracy of OraQuick ADVANCE rapid HIV-1/2 antibody test^a

| Study | Sensitivity (%) | Specificity (%) |
|------------------------------------|-----------------|-----------------|
| Reynolds and Muwonga ⁹⁾ | 98.6 | 98.9 |
| Zachary et al. ¹⁰⁾ | 98.7 | 99.8 |
| Delaney et al. ¹¹⁾ | 99.1 | 99.6 |
| Wesolowski et al. ¹²⁾ | 99.6 | 99.89 |

HIV, human immunodeficiency virus.

^aOraSure Technologies.

DISCUSSION

OHL could be classed as an opportunistic disease by the EBV proliferating in keratinized epithelium of immunocompromised patients.^{5,6)} OHL has been also described in other immunocompromised individuals, including organ transplant recipients or the person undergoing steroid or immunosuppressive therapy.^{4,5,7)} But OHL in smokers and immunocompetent patients has been also reported.⁸⁾

In clinical practice, it is important to differentiate the lesion which presents as whitish plaque from other oral lesion that may have a similar clinical appearance. The differential diagnosis of OHL should include candidiasis, lichen planus, leukoplakia, and squamous cell carcinoma. The diagnosis of OHL is not difficult because it is observed as a non-removable whitish lesion on the lateral border of the tongue. A simple chair-side screening tool, OraQuick ADVANCE rapid HIV-1/2 antibody test, is a point-of-care test to aid in the diagnosis of HIV infection with accuracy (Table 1).⁹⁻¹²⁾

Treatment is seldom required since OHL is usually symptomless and self-limiting. There are few studies about the treatments for OHL.^{5,13-15)} It was reported that combination therapy of 25% podophyllin and 5% acyclovir cream is the

most effective method to manage OHL.^{6,16)}

Most of HIV infected patients with OHL are highly contagious and possible to progress acquired immunodeficiency syndrome. The early diagnosis of HIV infection is critical since HIV can be transmitted from HIV-infected people who do not know their status to others. OHL may be an early indicator of undiagnosed HIV infection or prognostic indicator of immunocompromised status. Therefore, dentists should acquire the essential knowledge of OHL. Taking a thorough history and HIV screening test is highly recommended in case OHL is detected.

CONFLICT OF INTEREST

No potential conflict of interest relevant to this article was reported.

REFERENCES

1. Greenspan D, Greenspan JS, Conant M, Petersen V, Silverman S Jr, de Souza Y. Oral "hairy" leukoplakia in male homosexuals: evidence of association with both papillomavirus and a herpes-group virus. *Lancet* 1984;2:831-834.
2. Mendoza N, Diamantis M, Arora A, et al. Mucocutaneous manifestations of Epstein-Barr virus infection. *Am J Clin Dermatol* 2008;9:295-305.
3. Pedreira EN, Cardoso CL, Barroso Edo C, Santos JA, Fonseca FP, Taveira LA. Epidemiological and oral manifestations of HIV-positive patients in a specialized service in Brazil. *J Appl Oral Sci* 2008;16:369-375.
4. Greenspan JS, Greenspan D. Oral hairy leukoplakia: diagnosis and management. *Oral Surg Oral Med Oral Pathol* 1989;67:396-403.
5. Bhandarkar SS, MacKelfresh J, Fried L, Arbiser JL. Targeted

- therapy of oral hairy leukoplakia with gentian violet. *J Am Acad Dermatol* 2008;58:711-712.
6. Moura MD, Haddad JP, Senna MI, Ferreira e Ferreira E, Mesquita RA. A new topical treatment protocol for oral hairy leukoplakia. *Oral Surg Oral Med Oral Pathol Oral Radiol Endod* 2010;110:611-617.
 7. Moura MD, Guimarães TR, Fonseca LM, de Almeida Pordeus I, Mesquita RA. A random clinical trial study to assess the efficiency of topical applications of podophyllin resin (25%) versus podophyllin resin (25%) together with acyclovir cream (5%) in the treatment of oral hairy leukoplakia. *Oral Surg Oral Med Oral Pathol Oral Radiol Endod* 2007;103:64-71.
 8. Galvin S, Healy CM. Oral hairy leukoplakia in healthy, immunocompetent individuals. *Ir Med J* 2014;107:179-180.
 9. Reynolds SJ, Muwonga J. OraQuick ADVANCE rapid HIV-1/2 antibody test. *Expert Rev Mol Diagn* 2004;4:587-591.
 10. Zachary D, Mwenge L, Muyoyeta M, et al. Field comparison of OraQuick ADVANCE rapid HIV-1/2 antibody test and two blood-based rapid HIV antibody tests in Zambia. *BMC Infect Dis* 2012;12:183.
 11. Delaney KP, Branson BM, Uniyal A, et al. Performance of an oral fluid rapid HIV-1/2 test: experience from four CDC studies. *AIDS* 2006;20:1655-1660.
 12. Wesolowski LG, MacKellar DA, Facente SN, et al; Post-marketing Surveillance Team. Post-marketing surveillance of OraQuick whole blood and oral fluid rapid HIV testing. *AIDS* 2006;20:1661-1666.
 13. Baccaglini L, Atkinson JC, Patton LL, Glick M, Ficarra G, Peterson DE. Management of oral lesions in HIV-positive patients. *Oral Surg Oral Med Oral Pathol Oral Radiol Endod* 2007;103 Suppl:S50.e1-S50.e23.
 14. Gowdey G, Lee RK, Carpenter WM. Treatment of HIV-related hairy leukoplakia with podophyllum resin 25% solution. *Oral Surg Oral Med Oral Pathol Oral Radiol Endod* 1995;79:64-67.
 15. Sanchez M, Spielman T, Epstein W, Moy J. Treatment of oral hairy leukoplakia with podophyllin. *Arch Dermatol* 1992;128:1659.
 16. Brasileiro CB, Abreu MH, Mesquita RA. Critical review of topical management of oral hairy leukoplakia. *World J Clin Cases* 2014; 2:253-256.